# **Review Article**



# Recent Advances in Frontotemporal Dementia

# Maria Carmela Tartaglia<sup>1</sup> (b) and Ian R. A. Mackenzie<sup>2</sup> (b)

<sup>1</sup>Tanz Centre for Research in Neurodegenerative Diseases, University of Toronto, Toronto, ON, Canada and <sup>2</sup>Department of Pathology, University of British Columbia, Vancouver, BC, Canada

**ABSTRACT:** Frontotemporal dementia (FTD) is a devastating neurodegenerative condition for which there is currently no effective treatment. Although it is much less common than Alzheimer's disease, the impact of FTD is increased by its relatively early onset and high heritability. Clinical heterogeneity and overlap with other neurodegenerative and psychiatric syndromes complicate diagnosis. However, recent advances in our understanding of the molecular basis of FTD provide a foundation for the development of much-needed biomarkers and targeted therapies. This review provides a summary of the recently revised clinical criteria for FTD, highlights diagnostic challenges, briefly summarizes recent molecular discoveries and then focuses on promising developments in biomarkers and clinical trials.

**RÉSUMÉ :** La démence frontotemporale et les progrès récents de la recherche. La démence frontotemporale (DFT) est une maladie neurodégénérative dévastatrice, pour laquelle il n'existe, à l'heure actuelle, aucun traitement efficace. Bien que l'affection soit beaucoup moins fréquente que la maladie d'Alzheimer, l'apparition relativement précoce des symptômes et sa grande héritabilité en aggravent la portée. De plus, son hétérogénéité clinique et ses caractères communs avec ceux d'autres syndromes neurodégénératifs et psychiatriques compliquent la pose du diagnostic. Toutefois, des progrès récents réalisés en matière de fondements moléculaires de la DFT jettent les assises de l'élaboration de biomarqueurs jugés très nécessaires et de traitements ciblés. Aussi présenterons-nous dans l'article un résumé des critères cliniques révisés depuis peu, les difficultés de la pose du diagnostic et les découvertes moléculaires récentes, puis nous discuterons des espoirs que suscitent les progrès en ce qui concerne les biomarqueurs et les essais cliniques.

Keywords: Frontotemporal dementia; Frontotemporal lobar degeneration; Primary progressive aphasia

(Received 14 March 2022; final revisions submitted 2 May 2022; date of acceptance 19 May 2022; First Published online 30 May 2022)

## Introduction

Frontotemporal dementia (FTD) is the term used for a group of clinical syndromes that differ from Alzheimer's disease (AD) by presenting at a younger age (mean, 60 years), progressing more rapidly and more often having an underlying genetic cause.<sup>1,2</sup> Although much less common than AD, FTD is an important neurodegenerative disease that accounts for 10%-15% of all dementia and is the second most common type before age 65.<sup>3</sup> With an estimated prevalence of 15/100,000, there are currently ~50,000 individuals suffering from FTD in North America, resulting in significant socio-economic costs.<sup>4</sup> FTD is a multifaceted clinical syndrome, characterized by progressive deterioration in behaviour, personality and/or language, with relative preservation of memory, early in the disease.<sup>2</sup> Clinical subtypes include the behavioural variant (bvFTD) and two forms of primary progressive aphasia (PPA), progressive non-fluent aphasia (PNFA or nfvPPA) and semantic dementia (SD or svPPA).<sup>5,6</sup> In addition, there is growing recognition that FTD shows significant clinical, pathological and genetic overlap with a number of movement disorder syndromes; particularly corticobasal syndrome (CBS), progressive supranuclear palsy (PSP) and motor neuron disease (MND).<sup>7,8</sup>

Although there is currently no effective treatment for FTD, major recent advances in our knowledge of the molecular genetic and pathological basis<sup>1,9</sup> have provided exciting opportunities to develop targeted, disease-modifying therapies.<sup>10,11</sup> However, testing and implementing this type of precision medicine requires accurate, early diagnosis, which is especially complicated in FTD due to the high degree of clinical and pathological heterogeneity, factors that emphasize the urgent need for refined diagnostic criteria and the development of useful biomarkers. The aim of this review is to describe the current state of FTD diagnosis and its challenges, and briefly summarize the remarkable molecular advances that have been made, in order to provide useful context for understanding the rationale behind recent biomarker and therapeutic strategies.

#### Terminology

For most of the 20th century, the term 'Pick's disease' (PiD) was broadly used for cases of non-AD dementia with lobar atrophy, regardless of the underlying pathology.<sup>12</sup> By the 1980's, researchers in select centres had begun to focus specifically on these cases and accrue sizable cohorts, which allowed for the publication of a number of position papers that attempted to clarify the nosology and

Corresponding author: Ian R. A. Mackenzie, Department of Pathology, University of British Columbia, Vancouver, BC, Canada. E-mail: ian.mackenzie@vch.ca Cite this article: Tartaglia MC and Mackenzie IRA. (2023) Recent Advances in Frontotemporal Dementia. *The Canadian Journal of Neurological Sciences* 50: 485–494, https://doi.org/ 10.1017/cjn.2022.69

<sup>©</sup> The Author(s), 2022. Published by Cambridge University Press on behalf of Canadian Neurological Sciences Federation. This is an Open Access article, distributed under the terms of the Creative Commons Attribution licence (http://creativecommons.org/licenses/by/4.0/), which permits unrestricted re-use, distribution and reproduction, provided the original article is properly cited.

#### Table 1: Criteria for bvFTD (modified from Rascovsky et al.)<sup>6</sup>

Possible bvFTD
Progressive deterioration of behaviour and/or cognition that is not better accounted for by another neurological, psychiatric or medical disorder.
At least three of the following: • early behavioural disinhibition with at least one of:
- socially inappropriate behaviour - loss of manners or decorum - impulsive or careless actions
<ul> <li>early apathy or inertia</li> <li>early loss of sympathy or empathy with at least one of:</li> <li>diminished response to the needs and feelings of others</li> </ul>
<ul> <li>diminished social interest, interrelatedness or personal warmth</li> <li>early perseverative, sterotyped or compulsive/ritualistic behaviour</li> <li>hyperorality or dietary change</li> <li>neuropsychological profile showing executive deficits with relative sparing of memory and visuospatial function.</li> </ul>
Probable bvFTD
All of the following:
<ul> <li>meets criteria for possible bvFTD</li> <li>significant functional decline</li> </ul>
<ul> <li>neuroimaging showing frontal and/or temporal atrophy, hypoperfusion or hypometabolism</li> </ul>

better define the clinical and pathological criteria.<sup>13–15</sup> Although most recommended the term 'FTD' to refer to the clinical syndrome, and 'frontotemporal lobar degeneration' (FTLD) for the underlying pathologies,<sup>16</sup> others have used 'FTLD' more generically. The diagnosis of PiD is now usually reserved for relatively rare cases of clinical FTD with pathologically confirmed Pick bodies.

### **Clinical FTD Subtypes**

The clinical manifestations of FTD reflect the preferential neurodegeneration of the frontal and temporal cerebral lobes. In an effort to improve diagnostic accuracy, new clinical diagnostic criteria were developed in the last decade for each of the FTD subtypes (Table 1 and Table 2),<sup>5,6</sup> as well as the overlapping motor syndromes of PSP, CBS and FTD-MND.<sup>17-19</sup>

#### Behavioural Variant FTD (bvFTD)

BvFTD is the most common clinical subtype, accounting for approximately half of all FTD cases.<sup>20,21</sup> The mean age of onset is approximately 58 years and the average survival is 8 years; however, there is wide variation, with earlier onset and more rapid course in those with a genetic cause, and much shorter survival in those with associated amyotrophic lateral sclerosis (ALS).<sup>22,23</sup> BvFTD is characterized by progressive and persistent changes in personality and behaviour with decline in social skills and executive dysfunction.<sup>2,6</sup> Typical early symptoms include apathy, disinhibition, repetitive and/or compulsive behaviours, change in eating habits and decreased empathy. Deficits in executive function result in difficulties planning and higher level thinking; whereas, language, visuospatial skills and memory are usually preserved, early in the disease. Although not specifically included in the current diagnostic criteria by Rascovsky et al.,6 impaired social cognition ('theory of mind') and emotion recognition are also common features.<sup>24</sup> The most recent consensus criteria provide three levels of diagnostic certainty with 'possible' bvFTD based upon the presence of core symptoms alone, 'probable' including supportive Table 2: Criteria for PPA subtypes (modified from Gorno-Tempini et al.)<sup>5</sup>

Nonfluent variant PPA								
At least one of: an • agrammatism in language production • effortful, halting speech +/- speech apraxia	<ul> <li>d At least two of:</li> <li>impaired comprehension of complex sentences</li> <li>spared single word comprehension</li> <li>spared object naming</li> </ul>							
<ul> <li>supportive imaging = left posterior fronto-insular atrophy, hypoperfusion or hypometabolism.</li> </ul>								
Semantic variant PPA								
Both: an • impaired naming • impaired single word comprehension	<ul> <li>d At least three of:</li> <li>impaired object knowledge</li> <li>surface dyslexia or dysgraphia</li> <li>spared repetition</li> <li>spared speech production</li> </ul>							
<ul> <li>supportive imaging = predominant anterior temporal atrophy, hypoperfusion or hypometabolism.</li> </ul>								
Logopenic variant PPA								
Both: an • impaired single word retrieval • impaired sentence repetition	<ul> <li>d At least three of:</li> <li>errors in spontaneous speech</li> <li>spared single-word comprehension</li> <li>spared motor speech</li> <li>absence of agrammatism</li> </ul>							
<ul> <li>supportive imaging = predominant left posterior perisylvian or parietal atrophy, hypoperfusion or hypometabolism.</li> </ul>								

neuroimaging findings (see above) and 'definite' bvFTD for cases with proven pathology or causal mutation (Table 1).<sup>6</sup> These new criteria have improved diagnostic sensitivity and specificity (possible bvFTD, 85%–95% and 82%, respectively; probable bvFTD, 75%–85% and 95%, respectively).<sup>25,26</sup> BvFTD is the most common presentation of all the major genetic causes of FTD and may be associated with all of the common molecular pathologies (i.e. FTLD-tau, FTLD-TDP and FTLD-FET) (Table 3).<sup>9</sup>

#### Primary Progressive Aphasia (PPA)

A diagnosis of PPA is appropriate when progressive language decline and speech difficulties are the most prominent presenting features and remain predominant during the first few years of disease.<sup>5,27,28</sup> The non-fluent and semantic variants (nfvPPA and svPPA, respectively) are usually associated with FTLD pathology and, therefore, considered as part of the FTD clinical spectrum; whereas, logopenic variant PPA (lvPPA) is usually caused by AD-type pathology (Table 2). Although most cases of PPA can be classified as one of these three common variants, some cases present with a broader spectrum of language dysfunction and have been referred to as mixed PPA.<sup>29</sup>

#### Non-fluent Variant PPA (nfvPPA)

Non-fluent (or agrammatic) PPA is characterized by expressive language deficits in which speech is slow, effortful, telegraphic and is often accompanied by agrammatism, phonemic paraphasias and speech apraxia.<sup>5</sup> There is sparing of single word comprehension, but an impaired understanding of complex sentences. Personal and interpersonal conduct, behaviour and insight are preserved early in the disease. NfvPPA accounts for 25% of FTD and has a slightly later mean age at onset (63 years) and an Table 3: Molecular classification of FTLD with genetic and clinical correlations (modified from Hodges FTD)<sup>40</sup>

Major protein class	Pathological subtype*	Associated genes	Clinical phenotypes				
			bvFTD	nfvPPA	svPPA	aPD	MND
FTLD-tau		• MAPT	+	(+)	(+)	+	ALS, PLS
	• PiD		+	+	+	(+)	
	• CBD		+	+		+	PLS
	• PSP		+	+		+	PLS
	• GGT		+			+	PLS
	• AGD		(+)				
FTLD-TDP		• (TARDBP)	(+)			+	ALS
	• type A	• GRN	+	+		+	
	• type B	• C9orf72	+	+	(+)	+	ALS
	• type C		+		+		
	• type D	• VCP	+			(+)	ALS
FTLD-FET		• (FUS)	(+)				ALS
	• aFTLD-U		+				
	• NIFID		+			+	PLS
	• BIBD		+			+	ALS
FTLD-UPS	• FTD-3	• CHMP2B	+			(+)	(ALS)

aFTLD-U, atypical frontotemporal lobar degeneration with ubiquitinated inclusions; AGD, argyrophilic grain disease; ALS, amyotrophic lateral sclerosis; aPD, atypical parkinsonism; BIBD, basophilic inclusion body disease; bvFTD, behavioral variant FTD; *C9orf72*, chromosome 9 open reading frame 72 gene; CBD, corticobasal degeneration; *CHMP2B*, charged multivescicular body protein 2B gene; FTD, frontotemporal dementia; FTD-3, FTD linked to chromosome 3; FTLD, frontotemporal lobar degeneration; *FUS*, fused in sarcoma gene; GGT, globular glial tauopathy; *GRN*, progranulin gene; *MAPT*, microtubule associated protein tau gene; MND, motor neuron disease; nfvPPA, non-fluent primary progressive aphasia; NIFID, neuronal intermediate filament inclusion disease; FID, Fick's disease; PLS, primary lateral sclerosis; PSP, progressive supranuclear palsy; svPPA, semantic variant PPA; *TARDBP*, transactive response DNA binding protein gene; TDP, TDP-43; UPS, ubiquitin proteasome system; *VCP*, valosin containing protein gene.

(+)Rare cause or unusual phenotype.

\*Indicates the characteristic pattern of pathology, not the clinical syndrome.

intermediate rate of progression (9 years mean survival).<sup>20,21</sup> It may be associated with either underlying FTLD-tau or FTLD-TDP and is a relatively common presentation in families with *GRN* or *C9orf72* mutations (Table 3).<sup>9</sup>

#### Semantic Variant PPA (svPPA)

SvPPA presents with anomia, impaired single word comprehension and surface dyslexia, due to loss of semantic memory, but sparing of speech production (i.e. fluency).<sup>5</sup> Initial word-finding difficulties often involve low frequency or specialized terms, but progressively includes words that are more common. SvPPA accounts for approximately 20% of all FTD cases and has a mean onset of 60 years and a relatively slow progression (11 years mean survival).<sup>20,21</sup> In typical cases, atrophy of the left anterior temporal lobe underlies the progressive loss of meaning for words, objects and emotions. Less commonly, cases with predominant right anterior temporal lobe atrophy present with behavioural changes similar to bvFTD, memory impairment, prosopagnosia and only mild, late-onset language deficits.<sup>30</sup> These 'right semantic dementia' or 'right temporal variant FTD' cases also have more frequent depression, somatic complaints and mental slowness. SvPPA is usually sporadic and is almost always associated with FTLD-TDP type C pathology (Table 3).<sup>9</sup>

#### Logopenic Variant PPA (lvPPA)

LvPPA, characterized by word-finding difficulties, anomia and impaired sentence repetition, is most often an atypical presentation of AD and not considered part of the FTD spectrum.<sup>5,31</sup>

#### Molecular Neuropathology and Genetics of FTD

The neuropathology that underlies clinical FTD is heterogeneous.<sup>9</sup> Degeneration of the frontal and temporal cerebral lobes is a relatively consistent feature and FTLD is used as the general term for those pathological conditions that commonly present as clinical FTD.<sup>16</sup> Until quite recently, our knowledge of the molecular basis of FTD was limited to a subset of cases in which the pathology is characterized by abnormal intracellular accumulation of the microtubule-associated protein tau (FTLD-tau), which includes cases with PiD, PSP and CBD pathology, and families with autosomal dominantly inherited FTD and parkinsonism caused by mutations in the tau gene (MAPT) (Figure 1).<sup>32</sup> However, this situation changed dramatically, beginning in 2006, when mutations in another gene on chromosome 17 (GRN), that encodes the progranulin protein (PGRN), were also found to cause familial FTD.<sup>33,34</sup> That same year, the pathological protein in most tau-negative cases was identified as being the transactive response DNA binding protein Mr 43 kD (TDP-43).35 It was subsequently found that the small number of cases without either tau or TDP-43 pathology had cellular inclusions composed of fused in sarcoma (FUS) and the other FET proteins.<sup>36,37</sup> Most recently, abnormal expansion of a GGGGCC hexanucleotide repeat in a non-coding region of the chromosome 9 open reading frame 72 gene (C9orf72) was identified as being the most common genetic cause of both FTD and ALS.<sup>38,39</sup> These and other recent discoveries now make it possible to assign virtually all cases of clinical FTD to one of three pathological protein classes (FTLD-TDP, 50%; FTLD-tau, 45%; FTLD-FET, 5%)<sup>9</sup> and to determine the underlying genetic cause in most families with inherited FTD (Figure 2).<sup>1</sup>

 $\begin{array}{c} \mathsf{A} \\ \mathsf$ 

**Figure 1:** The neuropathology underlying clinical FTD is variable. There is usually preferential atrophy of the frontal and/or temporal cerebral lobes (arrows) (A) and the term frontotemporal lobar degeneration (FTLD) is used for pathological conditions that commonly present as clinical FTD. Examples of FTLD with cellular inclusions composed of tau protein (FTLD-tau) include classical Pick's disease (PiD) with neuronal Pick bodies (B), progressive supranuclear palsy with tufted astrocytes (C) and corticobasal degeneration (not shown). Different patterns of TDP-43-immunoreactive pathology include FTLD-TDP type A, characterized by neuronal cytoplasmic inclusions and short neurites, found in most cases of familial FTD caused by *GRN* mutations (D) and FTLD-TDP type C with long, tortuous neurites, present in most cases of semantic variant PPA (e). A small proportion of cases have cellular inclusions composed of FUS and other FET proteins (FTLD-FET) (F). (A) Gross photo of postmortem brain of patient with behavioural variant FTD and classical PiD, (B) Pick bodies in pyramidal neurons of hippocampus stained with Bielschowsky silver method, (C) tufted astrocyte labelled with tau immunohistochemistry (IHC), (C, E) TDP-43 IHC on section of hippocampal granule cell layer.

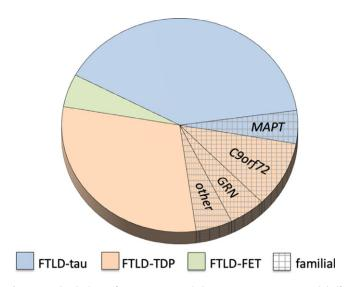

**Figure 2:** Molecular basis of FTD. FTLD-TDP pathology is present in approximately half of clinical FTD cases, including those caused by mutations in the chromosome 9 open reading frame 72 (*C9orf72*), granulin (*GRN*) and a number of other genes. FTLD-tau pathology is slightly less common (~45%) and is found in all familial cases with tau gene (*MAPT*) mutations. A small proportion of sporadic FTD cases have pathological inclusions composed of FUS and other FET proteins (FTLD-FET).

#### Associated Motor Syndromes

Over the past few decades, there has been increasing recognition that FTD shows significant overlap with a number of movement disorder syndromes at a clinical, genetic and pathological level (Table 3). Patients who present with FTD may subsequently develop extrapyramidal features, often with just bradykinesia and rigidity,<sup>8</sup> but sometimes with more complex syndromes, such as PSP or CBS.<sup>41</sup> Similarly, corticobasal degeneration (CBD) and PSP pathology can both be associated with aphasia (usually nfvPPA)<sup>42,43</sup> or significant frontal lobe dysfunction,<sup>44</sup> and these cognitive features are now included in the clinical diagnostic criteria for CBS and PSP.<sup>17,18</sup> Pathogenic mutations in *MAPT*, which are always associated with tau-based pathology, may manifest clinically as either FTD or atypical parkinsonism.<sup>32</sup> Less often, mutations in genes that result in FTLD-TDP (e.g. *C9orf72, GRN*) may have extrapyramidal features that are usually mild and late-onset, but may occasionally be the presenting feature.<sup>45–48</sup>

A similar strong relationship exists between FTD and MND. Approximately 10% of patients who present with ALS go on to fulfill diagnostic criteria for dementia, often with features of FTD (more often bvFTD than PPA), and up to 50% of ALS patients have evidence of more subtle frontal lobe dysfunction on imaging or neuropsychological testing.<sup>19,23,49</sup> Conversely, up to half of patients with FTD are found to have signs of pyramidal dysfunction, with some eventually fulfilling criteria for either ALS or primary lateral sclerosis (PLS).<sup>7</sup> TDP-43 is the pathological protein in more than 95% of clinical ALS, and FTLD-TDP is the most common pathological substrate for FTD.<sup>50</sup> Many (but not all) mutations that are associated with TDP-43 pathology can present as either FTD or MND, or both; specifically, *C9orf72* and *TBK1* mutations commonly present as ALS or PLS, but *GRN* mutations do not.<sup>38,51,52</sup> As a result, CBS/CBD and PSP are sometimes included within the broader spectrum of FTD, and FTD and ALS are often considered to represent a clinical spectrum of disease with overlapping pathogenesis.

#### Challenges in Diagnosis and Prognosis

Accurate, early diagnosis is crucial to providing patients and their families with useful information about their disease, avoiding unnecessary or inappropriate treatment, and selecting patients for relevant clinical trials. However, even with application of the revised clinical diagnostic criteria, distinguishing FTD from other common neurodegenerative and psychiatric conditions remains challenging.<sup>25,26</sup> Prominent FTD-like behavioural abnormalities are not uncommon in AD, particularly in young-onset cases (i.e. frontal or behavioural variant AD). The clinical subtypes of PPA may be difficult to distinguish from one another and do not consistently predict underlying FTLD versus AD pathology.<sup>53</sup> Early memory impairment, which was previously considered to be an exclusionary criteria for FTD,<sup>14</sup> is increasingly recognized as a feature in some patients with FTD and may be sufficient to meet AD diagnostic criteria.<sup>54,55</sup> It is also fairly common for young FTD patients with prominent personality changes and behavioural abnormalities to receive an incorrect initial diagnosis of a primary psychiatric disorder, such as schizophrenia, bipolar disorder or major depression, with FTD only becoming recognized as the disease progresses.56,57

Additional challenges result from the clinical and pathological heterogeneity within FTD. Although the initial presentation may be a relatively pure FTD subtype, additional behavioural, language, psychiatric and/or motor features often emerge and accumulate as the disease progresses, resulting in a convergence of FTD phenotypes. Even within families, where affected members share the same causal mutation, there may be significant variation in the age at onset, presenting features and disease course.<sup>58</sup> This variation in the natural history make it difficult to determine prognosis and to establish outcome measures and endpoints for clinical trials.

Finally, although some FTD clinical syndromes have strong pathological correlations (e.g. PSP with tau pathology, svPPA and FTD-ALS with TDP-43 proteinopathy), and each of the common FTD-causing mutations has a consistent underlying pathology, it is not possible to accurately predict the FTLD molecular subtype in patients with the most common FTD presentations of sporadic bvFTD and nfvPPA (Table 3). These challenges underscore the urgent need for biomarkers that support early diagnosis, help monitor disease progression and accurately predict the underlying pathology.

#### **Biomarkers**

#### Neuroimaging

The patterns of volume loss seen with structural neuroimaging (T1-weighted MRI) help to distinguish FTD from other neurodegenerative conditions and to differentiate the various FTD clinical subtypes (Figure 3). Frontotemporal atrophy with relative sparing of the hippocampus and medial temporal lobes has been reported to distinguish FTD from AD with a sensitivity of 55%–94% and specificity of 81%–97%.<sup>59–61</sup> Cases with bvFTD show particular involvement of bilateral frontal lobes, anterior insula and anterior/mid cingulate, with anterior temporal, striatum and thalamus also frequently involved.<sup>62</sup> However, there is significant heterogeneity among individual cases and cluster analysis suggests that there may be several neuroanatomical subtypes of bvFTD, showing either focal or diffuse, frontal versus temporal-dominance patterns.<sup>63</sup> Patients with svPPA have a characteristic pattern of

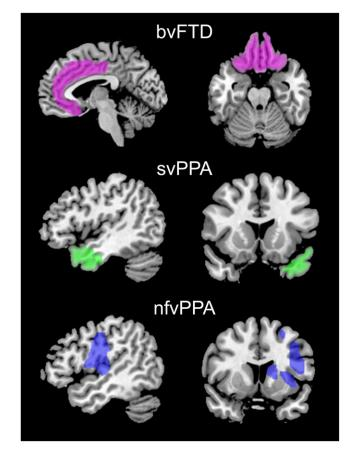

**Figure 3:** Characteristic patterns of atrophy in FTD subtypes seen with structural neuroimaging. Patients with bvFTD show bilateral atrophy of mesial and orbital frontal regions (pink). In svPPA, atrophy is lateralized (left>right) and targets the anterior temporal lobes and temporal poles (green). nfvPPA is characterized by atrophy of the left insula, frontal operculum, dorsolateral prefrontal and superior temporal lobes (blue).

asymmetric atrophy of anterior and inferior temporal regions with the left temporal pole often affected early.<sup>64,65</sup> As disease progresses, orbitofrontal, inferior frontal, insula and anterior cingulate may also become affected and the contralateral hemisphere may be involved. In nfvPPA, there is left perisylvian atrophy affecting frontal operculum, dorsolateral prefrontal, superior temporal and insula.<sup>64</sup> Progression is associated with spread to ipsilateral anterior frontal, lateral temporal and anterior parietal regions and the right prefrontal and temporal lobes.<sup>65,66</sup>

In addition to clinical correlations, each of the main genetic and pathological subtypes of FTD displays characteristic patterns of volume loss.<sup>67</sup> Longitudinal studies of inherited forms of FTD have provided important insights into the natural history of the disease and have demonstrated that neuroimaging changes can be detected many years (even decades) prior to the onset of symptoms, with each of the major genetic groups (*MAPT*, *GRN* and *C9orf72*) showing different rates and sequential patterns of involvement.<sup>68</sup>

Imaging modalities that reflect brain metabolism (e.g. FDG-PET) and perfusion (e.g. SPECT) tend to show regional patterns of change that correlate with and may precede atrophy in FTD patients. In particular, FDG-PET distinguishes FTD from AD with high sensitivity and specificity (97% and 86%, respectively)<sup>69,70</sup> and may be more sensitive than MRI for detecting early changes in certain genetic FTD subtypes.<sup>71</sup> More novel imaging techniques, such as diffusion tensor imaging (DTI), resting-state functional MRI and arterial spin labelling are proving useful in research investigating changes in functional connectivity within brain networks.<sup>72</sup>

Particularly promising is the development of PET-based imaging tracers that bind to and demonstrate the anatomical distribution of specific pathological protein aggregates. PET imaging of the amyloid-beta protein that forms AD-type senile plaques differentiates AD from FTD with high sensitivity and specificity, although the proportion of positive FTD cases may increase with age due to the presence of coexisting AD and FTLD pathology.<sup>70,73</sup> Newly developed radioligands that recognize pathological forms of tau protein are also proving useful for diagnosing AD.<sup>74</sup> Although tau PET has the potential to distinguish between the major pathological subtypes of FTD (FTLD-tau vs. FTLD-TDP), preliminary studies suggest that the currently available ligands (e.g.<sup>18</sup>F-AV-1451/Flortaucipir F18) are most sensitive for the paired helical filament tau that forms neurofibrillary tangles in AD and less so for the common FTLD-tau pathologies such as PSP and CBD.<sup>75</sup> This is perhaps not unexpected in light of recent cryo-electron microscopy findings that the pathological tau filaments that aggregate in each of the major tauopathy conditions are composed of different tau amino acid residues and have differently folded structures.<sup>76</sup> However, there also appear to be issues of specificity since off-target binding in structures such as the basal ganglia and substantia nigra is common and positive signals have been reported in some patients with clinical or genetic forms of FTD that are commonly associated with TDP-43 pathology.75,77 More recently, early studies of a number of second-generation tau tracers (e.g. PI-2620) have shown some promising results.<sup>78</sup> In addition to being sensitive for AD tau pathology, these have less off-target binding and some have demonstrated increased uptake in disease-relevant brain regions in patients suspected of having 4R tauopathies (e.g. PSP and CBS). Although the urgent need to develop an imaging biomarker specific for TDP-43 pathology is also well-recognized, there has been little progress to date. Finally, a number of studies have shown that combining multiple neuroimaging modalities (MRI and FDG-PET or DTI) can improve classification accuracy when distinguishing FTD from other neurodegenerative disorders and psychiatric disease.79,80

#### **Biofluid Biomarkers**

Most neurochemical biomarkers for neurodegenerative disease are measured in CSF, although the development of ultrasensitive assays (e.g. single molecule array, Simoa) is making it possible to detect some brain-derived proteins in serum and plasma.

The most important differential diagnosis for FTD is usually AD. The neuropathology of AD is characterized by the accumulation of  $A\beta_{42}$  protein in senile plaques and hyperphosphorylated tau in neurofibrillary tangles and the measurement of these proteins in CSF is now commonly used in the diagnostic workup of AD, where  $A\beta_{42}$  is reduced while total tau (t-tau) and phosphorylated tau (p-tau<sub>181</sub>) are increased.<sup>81</sup> In FTD,  $A\beta_{42}$  and p-tau<sub>181</sub> are typically normal while t-tau may be normal or elevated<sup>82</sup> and a number of studies have shown that an elevated ratio of t-tau: $A\beta_{42}$  or p-tau<sub>181</sub>:  $A\beta_{42}$  (i.e. AD CSF profile) is particularly useful for differentiating AD from FTD, especially in younger patients (sensitivity 70%–89%, specificity 70%–94%).<sup>83</sup>

Biomarkers that accurately predict the specific biochemical type of pathology in individuals with FTD are currently lacking. It is perhaps surprising that CSF tau levels have not proven to be more useful in differentiating FTD clinical subtypes or in identifying those with underlying FTLD-tau. However, most studies have failed to demonstrate elevated p-tau<sub>181</sub> levels in FTD patients with predicted or proven tau pathology,<sup>84,85</sup> and although the ratio of p-tau<sub>181</sub>:t-tau has been found to be higher in FTLD-tau compared to FTLD-TDP,<sup>86,87</sup> this appears to be due to elevated t-tau in some FTLD-TDP patients with more severe neuronal loss. Studies measuring novel tau fragments that may be more disease-specific are ongoing but have been inconclusive, thus far.<sup>88</sup> Developing useful bioassays of TDP-43 is also proving to be a challenge. A number of studies have used various techniques to evaluate full-length and pathological forms of TDP-43 in the CSF and blood, and although some have shown elevated levels in patients with FTD or ALS, the results have been inconsistent, often with significant overlap among disease and control groups.<sup>89</sup>

These limitations highlight the need for more sensitive and specific assays to distinguish the various FTLD-related proteinopathies. One recently developed method that is showing promise is 'real-time quaking-induced conversion' (RT-QuIC).90 There is growing evidence that the proteins that aggregate and characterize most neurodegenerative conditions, including the FTLDs, each have an abnormal physical conformation that is unique to that pathological entity.<sup>91</sup> Disease progression is thought to result from 'prion-like' propagation as pathological protein molecules act as seeds that direct the mis-folding of native isoforms in a template-dependent manner. RT-QuIC detects the various disease-specific protein isoforms based on their seeding activity in an artificial assay.<sup>90</sup> Early studies indicate that RT-QuIC may be able to detect the presence of pathological forms of TDP-43 and tau proteins in patient CSF and may even distinguish among different tau pathological subtypes (e.g. 3-repeat tau of PiD vs. 4-repeat tau of PSP and CBD).<sup>92-94</sup>

There is also currently great interest in a number of proteins that are non-specific indicators of neurodegeneration and/or neuroinflammation as potential biomarkers of neurodegenerative disease activity. Of these, neurofilament light chain (NfL) is emerging as one of the most useful.<sup>95</sup> When axons are damaged, neurofilament proteins are released into the extracellular space and then move into the CSF and blood, where neurofilament levels are thought to reflect the overall severity of neurodegeneration, but not the specific cause.<sup>96</sup> NfL is particularly abundant, easy to measure and there is strong correlation between levels in CSF and blood. NfL levels are elevated in all clinical FTD subtypes, particularly in those who also have ALS.<sup>97,98</sup> Although NfL levels are significantly higher in FTD than other common causes of dementia, such as AD and Lewy body disease, there is significant overlap, and the discriminatory power is best when NfL is combined with other neuroimaging or biofluid biomarkers.<sup>99</sup> NfL is particularly useful for distinguishing FTD from non-neurodegenerative conditions (e.g. psychiatric disease) where levels are usually normal.<sup>100</sup> NfL is also a good predictor of the rate of disease progression in FTD and may be useful for monitoring the efficacy of diseasemodifying therapies.98

Finally, there are a few biomarkers that are proving to be useful in specific genetic subtypes of FTD. Heterozygous mutations in *GRN* are one of the most common causes of familial FTD, with all causal mutations resulting in a 50% reduction in the levels of PGRN protein.<sup>52</sup> Immunoassays can detect reduced levels of PGRN in CSF and blood, and accurately predict the presence of a pathogenic *GRN* mutation, even in pre-symptomatic mutation carriers.<sup>101,102</sup> In addition to diagnostic utility, monitoring PGRN levels may be useful in clinical trials of PGRN modulating therapies for this FTD patient population (see below). The most common genetic cause of both FTD and ALS is abnormal expansion of a hexanucleotide repeat sequence in the *C9orf72* gene.<sup>38,39</sup> Even though the repeat is located in a non-coding region of the gene, the massive pathogenic expansions trigger unconventional translation of the repeat sequence that generates a set of five dipeptide repeat (DPR) proteins that accumulate in brain tissue and may be neuro-toxic.<sup>103,104</sup> Elevated levels of one of these DPR proteins (poly-gly-cine-proline, GP) can be quantitatively detected in CSF by ELISA in mutation carriers.<sup>105</sup> Although the sensitivity and specificity of poly-GP assays are insufficient for genetic diagnosis and levels do not correlate with disease activity, measurements may be useful for monitoring the effect of treatments designed to silence the unconventional translation (e.g. antisense oligonucleotides).<sup>105</sup>

# **Current and Future Treatment**

Treatment for FTD currently revolves around the education of patients and caregivers, behavioural interventions and management strategies for bvFTD, and speech therapy for PPA.<sup>10,11</sup> Antidepressant, antipsychotic and anti-epileptic medications are often used to manage certain behavioural features in FTD patients, despite the absence of good clinical trial support. There is little biological evidence or clinical trial data to support the use of currently available AD medications, such as cholinesterase inhibitors and NMDA antagonists, in FTD. Novel symptomatic treatments that are currently being investigated include the use of the hormone oxytocin for treating social apathy<sup>106</sup> and transcranial electrical and magnetic stimulation.<sup>107</sup>

Recent advances in our knowledge of the molecular basis and pathomechanistic aspects of FTD have prompted a shift in focus towards potential disease-modifying therapies. A number of strategies for reducing the toxic effects of abnormal tau aggregation have been the subject of recent or ongoing clinical trials for AD and conditions associated with FTLD-tau.<sup>108</sup> These tau-focussed therapies include efforts to (i) promote the clearance of pathological tau aggregates with immunotherapy, either passive immunization with anti-tau antibodies or active immunization with vaccines containing tau peptides, (ii) inhibit pathogenic posttranslational modifications and aggregation of tau, (iii) reduce the expression of tau using antisense oligonucleotides (ASO) and (iv) compensate for the loss of normal tau function with molecules that promote microtubule stability.

Other recent clinical trials are focussing on preventing or modifying the disease course of specific genetic subtypes of FTD. Strategies to therapeutically elevate PGRN levels in patients with pathogenic *GRN* mutations include the use of small molecules to upregulate transcription of the wild-type *GRN* allele,<sup>109</sup> gene therapy approaches to replace the null-allele using viral vectors,<sup>110</sup> and suppressing PGRN uptake and degradation with antibodies that block the sortilin receptor.<sup>111</sup> Finally, intrathecal ASO therapy targeting the expanded *C9orf72* RNA has been shown to reduce pathology and improve cognition in animal models and is now being studied in ALS patients with the *C9orf72* repeat expansion.<sup>112</sup>

#### Conclusion

The FTD field is currently undergoing a paradigm shift, with recent advances in our understanding of the molecular pathogenesis finally making disease-modifying treatments a realistic possibility. However, the testing and implementation of these targeted therapies will require further improvements in early, accurate clinical diagnosis and the development of biomarkers that allow for better classification of patients so they can be directed towards the most appropriate therapy. **Funding.** The authors have not received any funding to support the present manuscript. During the past 36 months, the authors have received funding from CIHR (IM, CM), NIH (IM, CM), Weston Brain Institute (IM), ALS Canada (IM), Alzheimer's Association US (IM), Biogen (CM), Avanex (CM), Janssen (CM) and Green Valley (CM).

**Conflicts of Interest.** IM has received licensing fees from Prevail Therapeutics related to US patent 12/302691 and support to attend the PLS Conference and annual meeting of the CANP. CT Has a leadership role on boards of the PSP Society of Canada, Alzheimer's Society of Toronto, Women's Brain Project and Brain Injury Canada.

Statement of Authorship. MT and IM wrote and edited the manuscript.

#### References

- Pottier C, Ravenscroft TA, Sanchez-Contreras M, Rademakers R. Genetics of FTLD: overview and what else we can expect from genetic studies. J Neurochem. 2016;138:32–53. doi: 10.1111/jnc.13622.
- Woollacott IO, Rohrer JD. The clinical spectrum of sporadic and familial forms of frontotemporal dementia. J Neurochem. 2016;138:6–31. doi: 10. 1111/jnc.13654.
- Onyike CU, Diehl-Schmid J. The epidemiology of frontotemporal dementia. Int Rev Psychiatry. 2013;25:130–37.
- Galvin JE, Howard DH, Denny SS, Dickinson S, Tatton N. The social and economic burden of frontotemporal degeneration. Neurology. 2017;89:2049–056. doi: 10.1212/WNL.000000000004614.
- Gorno-Tempini ML, Hillis AE, Weintraub S, et al. Classification of primary progressive aphasia and its variants. Neurology. 2011;76: 1006–014. doi: 10.1212/WNL.0b013e31821103e6.
- Rascovsky K, Hodges JR, Knopman D, et al. Sensitivity of revised diagnostic criteria for the behavioural variant of frontotemporal dementia. Brain. 2011;134:2456–477. doi: 10.1093/brain/awr179.
- Lomen-Hoerth C, Anderson T, Miller B. The overlap of amyotrophic lateral sclerosis and frontotemporal dementia. Neurology. 2002;59: 1077–079. doi: 10.1212/wnl.59.7.1077.
- Padovani A, Agosti C, Premi E, Bellelli G, Borroni B. Extrapyramidal symptoms in Frontotemporal Dementia: prevalence and clinical correlations. Neurosci Lett. 2007;422:39–42. doi: 10.1016/j.neulet.2007.05.049.
- Mackenzie IR, Neumann M. Molecular neuropathology of frontotemporal dementia: insights into disease mechanisms from postmortem studies. J Neurochem. 2016;138:54–70. doi: 10.1111/jnc.13588.
- Ljubenkov PA, Boxer AL. FTLD treatment: current practice and future possibilities. Adv Exp Med Biol. 2021;1281:297–10. doi: 10.1007/978-3-030-51140-1\_18.
- Tsai RM, Boxer AL. Therapy and clinical trials in frontotemporal dementia: past, present, and future. J Neurochem. 2016;138:211–21. doi: 10. 1111/jnc.13640.
- 12. Constantinidis J, Richard J, Tissot R. Pick's disease. Histological and clinical correlations. Eur Neurol. 1974;11:208–17. doi: 10.1159/000114320.
- McKhann GM, Albert MS, Grossman M, et al. Clinical and pathological diagnosis of frontotemporal dementia: report of the Work Group on Frontotemporal Dementia and Pick's Disease. Arch Neurol. 2001;58:1803–809. doi: 10.1001/archneur.58.11.1803.
- Neary D, Snowden JS, Gustafson L, et al. Frontotemporal lobar degeneration: a consensus on clinical diagnostic criteria. Neurology. 1998;51: 1546–554. doi: 10.1212/wnl.51.6.1546.
- The Lund and Manchester Groups. Clinical and neuropathological criteria for frontotemporal dementia. J Neurol Neurosurg Psychiatry. 1994;57:416–18. doi: 10.1136/jnnp.57.4.416.
- Mackenzie IR, Neumann M, Bigio EH, et al. Nomenclature and nosology for neuropathologic subtypes of frontotemporal lobar degeneration: an update. Acta Neuropathol. 2010;119:1–4. doi: 10.1007/s00401-009-0612-2.
- Armstrong MJ, Litvan I, Lang AE, et al. Criteria for the diagnosis of corticobasal degeneration. Neurology. 2013;80:496–03. doi: 10.1212/WNL. 0b013e31827f0fd1.

- Höglinger GU, Respondek G, Stamelou M, et al. Clinical diagnosis of progressive supranuclear palsy: The movement disorder society criteria. Mov Disord. 2017;32:853–64. doi: 10.1002/mds.26987.
- Strong MJ, Abrahams S, Goldstein LH, et al. Amyotrophic lateral sclerosis

   frontotemporal spectrum disorder (ALS-FTSD): Revised diagnostic criteria. Amyotroph Lateral Scler Frontotemporal Degener. 2017;18:153–74. doi: 10.1080/21678421.2016.1267768.
- Coyle-Gilchrist IT, Dick KM, Patterson K, et al. Prevalence, characteristics, and survival of frontotemporal lobar degeneration syndromes. Neurology. 2016;86:1736–743. doi: 10.1212/WNL.000000000002638
- Johnson JK, Diehl J, Mendez MF, et al. Frontotemporal lobar degeneration: demographic characteristics of 353 patients. Arch Neurol. 2005;62:925–30. doi: 10.1001/archneur.62.6.925.
- Caswell C, McMillan CT, Xie SX, et al. Genetic predictors of survival in behavioral variant frontotemporal degeneration. Neurology. 2019;93: e1707–e1714. doi: 10.1212/WNL.00000000008387.
- Lomen-Hoerth C. Characterization of amyotrophic lateral sclerosis and frontotemporal dementia. Dement Geriatr Cogn Disord. 2004;17: 337–41. doi: 10.1159/000077167.
- 24. Torralva T, Gleichgerrcht E, Torres Ardila MJ, Roca M, Manes FF. Differential cognitive and affective theory of mind abilities at mild and moderate stages of behavioral variant frontotemporal dementia. Cogn Behav Neurol. 2015;28:63–70. doi: 10.1097/WNN.000000000000053.
- Balasa M, Gelpi E, Martín I, et al. Diagnostic accuracy of behavioral variant frontotemporal dementia consortium criteria (FTDC) in a clinicopathological cohort. Neuropathol Appl Neurobiol. 2015;41:882–92. doi: 10. 1111/nan.12194.
- Harris JM, Gall C, Thompson JC, et al. Sensitivity and specificity of FTDC criteria for behavioral variant frontotemporal dementia. Neurology. 2013;80:1881–887. doi: 10.1212/WNL.0b013e318292a342.
- 27. Mesulam MM. Primary progressive aphasia. Ann Neurol. 2001;49: 425-32.
- Mesulam MM. Primary progressive aphasia-a language-based dementia. N Engl J Med. 2003;349:1535–42. doi: 10.1056/NEJMra022435.
- Mesulam M, Wieneke C, Rogalski E, Cobia D, Thompson C, Weintraub S. Quantitative template for subtyping primary progressive aphasia. Arch Neurol. 2009;66:1545–551. doi: 10.1001/archneurol.2009.288.
- Ulugut Erkoyun H, Groot C, Heilbron R, et al. A clinical-radiological framework of the right temporal variant of frontotemporal dementia. Brain. 2020;143:2831–843. doi: 10.1093/brain/awaa225.
- Rohrer JD, Rossor MN, Warren JD. Alzheimer's pathology in primary progressive aphasia. Neurobiol Aging. 2012;33:744–52. doi: 10.1016/j. neurobiolaging.2010.05.020.
- 32. Ghetti B, Wszolek ZK, Boeve BF, Spina S, Goedert M. Frontotemporal dementia and parkinsonism linked to chromosome 17. In: Dickson DW, Weller RO, editors. Neurodegeneration: the molecular pathology of dementia and movement disorders, Chichester, UK: Blackwell Publishing Ltd.; 2011, pp. 110–34. doi: 10.1002/9781444341256.
- Baker M, Mackenzie IR, Pickering-Brown SM, et al. Mutations in progranulin cause tau-negative frontotemporal dementia linked to chromosome 17. Nature. 2006;442:916–19. doi: 10.1038/nature05016.
- Cruts M, Gijselinck I, van der Zee J, et al. Null mutations in progranulin cause ubiquitin-positive frontotemporal dementia linked to chromosome 17q21. Nature. 2006;442:920–24. doi: 10.1038/nature05017.
- Neumann M, Sampathu DM, Kwong LK, et al. Ubiquitinated TDP-43 in frontotemporal lobar degeneration and amyotrophic lateral sclerosis. Science. 2006;314:130–33. doi: 10.1126/science.1134108.
- Neumann M, Rademakers R, Roeber S, Baker M, Kretzschmar HA, Mackenzie IR. A new subtype of frontotemporal lobar degeneration with FUS pathology. Brain. 2009;132:2922–931. doi: 10.1093/brain/awp214.
- 37. Neumann M, Bentmann E, Dormann D, et al. FET proteins TAF15 and EWS are selective markers that distinguish FTLD with FUS pathology from amyotrophic lateral sclerosis with FUS mutations. Brain. 2011;134:2595–609. doi: 10.1093/brain/awr201.
- DeJesus-Hernandez M, Mackenzie IR, Boeve BF, et al. Expanded GGGGCC hexanucleotide repeat in noncoding region of C9ORF72 causes chromosome 9p-linked FTD and ALS. Neuron. 2011;72:245–56. doi: 10. 1016/j.neuron.2011.09.011.

- Renton AE, Majounie E, Waite A, et al. A hexanucleotide repeat expansion in C9ORF72 is the cause of chromosome 9p21-linked ALS-FTD. Neuron. 2011;72:257–68. doi: 10.1016/j.neuron.2011.09.010.
- Neumann M, Kovacs GG, Mackenzie IRA. Neuropathology of Frontotemporal dementia and related disorders. In: Dickerson B, editor. Hodges' Frontotemporal Dementia, 2nd ed. New York: Cambridge University Press; 2014, pp. 165–84. doi: 10.1017/CBO9781316091586.016
- Kertesz A, McMonagle P, Jesso S. Extrapyramidal syndromes in frontotemporal degeneration. J Mol Neurosci. 2011;45:336–42. doi: 10.1007/ s12031-011-9616-1.
- Kertesz A, McMonagle P, Blair M, Davidson W, Munoz DG. The evolution and pathology of frontotemporal dementia. Brain. 2005;128: 1996–005. doi: 10.1093/brain/awh598.
- Peterson KA, Patterson K, Rowe JB. Language impairment in progressive supranuclear palsy and corticobasal syndrome. J Neurol. 2021;268: 796–09. doi: 10.1007/s00415-019-09463-1.
- 44. Burrell JR, Hodges JR, Rowe JB. Cognition in corticobasal syndrome and progressive supranuclear palsy: a review. Mov Disord. 2014;29:684–93. doi: 10.1002/mds.25872.
- Anor CJ, Xi Z, Zhang M, Moreno D, Sato C, Rogaeva E, Tartaglia MC. Mutation analysis of C9orf72 in patients with corticobasal syndrome. Neurobiol Aging. 2015;36:2905.e1–5. doi: 10.1016/j.neurobiolaging. 2015.06.008.
- Estevez-Fraga C, Magrinelli F, Hensman Moss D, et al. Expanding the Spectrum of Movement Disorders Associated With C9orf72 Hexanucleotide Expansions. Neurol Genet. 2021;7:e575. doi: 10.1212/ NXG.000000000000575.
- Masellis M, Momeni P, Meschino W, et al. Novel splicing mutation in the progranulin gene causing familial corticobasal syndrome. Brain. 2006;129:3115–123. doi: 10.1093/brain/awl276.
- Tremolizzo L, Bertola F, Casati G, Piperno A, Ferrarese C, Appollonio I. Progressive supranuclear palsy-like phenotype caused by progranulin p. Thr272fs mutation. Mov Disord. 2011;26:1964–966. doi: 10.1002/mds. 23749.
- Lomen-Hoerth C, Murphy J, Langmore S, Kramer JH, Olney RK, Miller B. Are amyotrophic lateral sclerosis patients cognitively normal? Neurology. 2003;60:1094–097. doi: 10.1212/01.wnl.0000055861.95202.8d.
- Mackenzie IR, Rademakers R. The role of transactive response DNAbinding protein-43 in amyotrophic lateral sclerosis and frontotemporal dementia. Curr Opin Neurol. 2008;21:693–700. doi: 10.1097/WCO. 0b013e3283168d1d.
- Freischmidt A, Wieland T, Richter B, et al. Haploinsufficiency of TBK1 causes familial ALS and fronto-temporal dementia. Nat Neurosci. 2015;18:631–36. doi: 10.1038/nn.4000.
- Gass J, Cannon A, Mackenzie IR, et al. Mutations in progranulin are a major cause of ubiquitin-positive frontotemporal lobar degeneration. Hum Mol Genet. 2006;15:2988–001. doi: 10.1093/hmg/ddl241.
- Chare L, Hodges JR, Leyton CE, et al. New criteria for frontotemporal dementia syndromes: clinical and pathological diagnostic implications. J Neurol Neurosurg Psychiatry. 2014;85:865–70. doi: 10.1136/jnnp-2013-306948.
- Fernández-Matarrubia M, Matías-Guiu JA, Cabrera-Martín MN, et al. Episodic memory dysfunction in behavioral variant frontotemporal dementia: a clinical and FDG-PET study. J Alzheimers Dis. 2017; 57:1251–64. doi: 10.3233/JAD-160874.
- Hornberger M, Piguet O. Episodic memory in frontotemporal dementia: a critical review. Brain. 2012;135:678–92. doi: 10.1093/brain/aws011.
- Ducharme S, Dols A, Laforce R, et al. Recommendations to distinguish behavioural variant frontotemporal dementia from psychiatric disorders. Brain. 2020;143:1632–650. doi: 10.1093/brain/awaa018.
- 57. Woolley JD, Khan BK, Murthy NK, Miller BL, Rankin KP. The diagnostic challenge of psychiatric symptoms in neurodegenerative disease: rates of and risk factors for prior psychiatric diagnosis in patients with early neurodegenerative disease. J Clin Psychiatry. 2011;72:126–33. doi: 10. 4088/JCP.10m063820li.
- Benussi A, Padovani A, Borroni B. Phenotypic heterogeneity of monogenic frontotemporal dementia. Front Aging Neurosci. 2015;7:171. doi: 10.3389/fnagi.2015.00171.

492

- Boccardi M, Laakso MP, Bresciani L, et al. The MRI pattern of frontal and temporal brain atrophy in fronto-temporal dementia. Neurobiol Aging 2003;24:95–103. doi: 10.1016/s0197-4580(02)00045-3.
- Harper L, Fumagalli GG, Barkhof F, et al. MRI visual rating scales in the diagnosis of dementia: evaluation in 184 post-mortem confirmed cases. Brain. 2016;139:1211–225. doi: 10.1093/brain/aww005.
- Likeman M, Anderson VM, Stevens JM, et al. Visual assessment of atrophy on magnetic resonance imaging in the diagnosis of pathologically confirmed young-onset dementias. Arch Neurol. 2005;62:1410–415. doi: 10.1001/archneur.62.9.1410.
- Pan PL, Song W, Yang J, et al. Gray matter atrophy in behavioral variant frontotemporal dementia: a meta-analysis of voxel-based morphometry studies. Dement Geriatr Cogn Disord. 2012;33:141–48. doi: 10.1159/ 000338176.
- Whitwell JL, Przybelski SA, Weigand SD, et al. Distinct anatomical subtypes of the behavioural variant of frontotemporal dementia: a cluster analysis study. Brain. 2009;132:2932–946. doi: 10.1093/brain/awp 232.
- Gorno-Tempini ML, Dronkers NF, Rankin KP, et al. Cognition and anatomy in three variants of primary progressive aphasia. Ann Neurol. 2004;55:335–46. doi: 10.1002/ana.10825.
- Rohrer JD, Warren JD, Modat M, et al. Patterns of cortical thinning in the language variants of frontotemporal lobar degeneration. Neurology. 2009;72:1562–569. doi: 10.1212/WNL.0b013e3181a4124e.
- Rogalski E, Cobia D, Harrison TM, Wieneke C, Weintraub S, Mesulam MM. Progression of language decline and cortical atrophy in subtypes of primary progressive aphasia. Neurology. 2011;76:1804–810. doi: 10. 1212/WNL0b013e31821ccd3c.
- Whitwell JL, Weigand SD, Boeve BF, et al. Neuroimaging signatures of frontotemporal dementia genetics: C9ORF72, tau, progranulin and sporadics. Brain. 2012;135:794–06. doi: 10.1093/brain/aws001.
- Rohrer JD, Nicholas JM, Cash DM, et al. Presymptomatic cognitive and neuroanatomical changes in genetic frontotemporal dementia in the Genetic Frontotemporal dementia Initiative (GENFI) study: a cross-sectional analysis. Lancet Neurol. 2015;14:253–62. doi: 10.1016/S1474-4422(14)70324-2.
- Foster NL, Heidebrink JL, Clark CM, et al. FDG-PET improves accuracy in distinguishing frontotemporal dementia and Alzheimer's disease. Brain. 2007;130:2616–635. doi: 10.1093/brain/awm177.
- Rabinovici GD, Rosen HJ, Alkalay A, et al. Amyloid vs FDG-PET in the differential diagnosis of AD and FTLD. Neurology. 2011;77:2034–042. doi: 10.1212/WNL.0b013e31823b9c5e.
- Popuri K, Beg MF, Lee H, et al. FDG-PET in presymptomatic C9orf72 mutation carriers. Neuroimage Clin. 2021;31:102687. doi: 10.1016/j. nicl.2021.102687.
- Gordon E, Rohrer JD, Fox NC. Advances in neuroimaging in frontotemporal dementia. J Neurochem. 2016;138:193–10. doi: 10.1111/jnc.13 656.
- Villemagne VL, Ong K, Mulligan RS, et al. Amyloid imaging with (18)Fflorbetaben in Alzheimer disease and other dementias. J Nucl Med. 2011;52:1210–217. doi: 10.2967/jnumed.111.089730.
- Ossenkoppele R, Rabinovici GD, Smith R, et al. Discriminative accuracy of [18F]flortaucipir positron emission tomography for alzheimer disease vs other neurodegenerative disorders. JAMA. 2018;320:1151–162. doi: 10. 1001/jama.2018.12917.
- Tsai RM, Bejanin A, Lesman-Segev O, et al. <sup>18</sup>F-flortaucipir (AV-1451) tau PET in frontotemporal dementia syndromes. Alzheimers Res Ther. 2019;11:13. doi: 10.1186/s13195-019-0470-7.
- Shi Y, Zhang W, Yang Y, et al. Structure-based classification of tauopathies. Nature. 2021;598:359–63. doi: 10.1038/s41586-021-03911-7.
- Leuzy A, Chiotis K, Lemoine L, et al. Tau PET imaging in neurodegenerative tauopathies-still a challenge. Mol Psychiatry 2019;24:1112–134. doi: 10.1038/s41380-018-0342-8.
- Cassinelli Petersen G, Roytman M, Chiang GC, Li Y, Gordon ML, Franceschi AM. Overview of tau PET molecular imaging. Curr Opin Neurol. 2022;35:230–39. doi: 10.1097/WCO.000000000001035.
- 79. Tahmasian M, Shao J, Meng C, et al. Based on the network degeneration hypothesis: separating individual patients with different

neurodegenerative syndromes in a preliminary hybrid PET/MR study. J Nucl Med. 2016;57:410-15. doi: 10.2967/jnumed.115.165464.

- Vijverberg EG, Wattjes MP, Dols A, et al. Diagnostic Accuracy of MRI and Additional [18F]FDG-PET for Behavioral Variant Frontotemporal Dementia in Patients with Late Onset Behavioral Changes. J Alzheimers Dis. 2016;53:1287–297. doi: 10.3233/JAD-160285.
- Jack CR, Albert MS, Knopman DS, et al. Introduction to the recommendations from the National Institute on Aging-Alzheimer's Association workgroups on diagnostic guidelines for Alzheimer's disease. Alzheimers Dement. 2011;7:257–62. doi: 10.1016/j.jalz.2011.03.004.
- van Harten AC, Kester MI, Visser PJ, et al. Tau and p-tau as CSF biomarkers in dementia: a meta-analysis. Clin Chem Lab Med. 2011;49:353–66. doi: 10.1515/CCLM.2011.086.
- Rivero-Santana A, Ferreira D, Perestelo-Pérez L, et al. Cerebrospinal fluid biomarkers for the differential diagnosis between Alzheimer's Disease and frontotemporal lobar degeneration: systematic review, HSROC analysis, and confounding factors. J Alzheimers Dis. 2017;55:625–44. doi: 10. 3233/JAD-160366.
- Irwin DJ, Lleó A, Xie SX, et al. Ante mortem cerebrospinal fluid tau levels correlate with postmortem tau pathology in frontotemporal lobar degeneration. Ann Neurol. 2017;82:247–58. doi: 10.1002/ana.24996.
- Rosso SM, van Herpen E, Pijnenburg YA, et al. Total tau and phosphorylated tau 181 levels in the cerebrospinal fluid of patients with frontotemporal dementia due to P301L and G272V tau mutations. Arch Neurol. 2003;60:1209–13. doi: 10.1001/archneur.60.9.1209.
- Borroni B, Benussi A, Archetti S, et al. Csf p-tau181/tau ratio as biomarker for TDP pathology in frontotemporal dementia. Amyotroph Lateral Scler Frontotemporal Degener. 2015;16:86–91. doi: 10.3109/21678421.2014. 971812.
- Hu WT, Watts K, Grossman M, et al. Reduced CSF p-Tau181 to Tau ratio is a biomarker for FTLD-TDP. Neurology. 2013;81:1945–952. doi: 10. 1212/01.wnl.0000436625.63650.27.
- Foiani MS, Cicognola C, Ermann N, et al. Searching for novel cerebrospinal fluid biomarkers of tau pathology in frontotemporal dementia: an elusive quest. J Neurol Neurosurg Psychiatry. 2019;90:740–46. doi: 10.1136/ jnnp-2018-319266.
- Feneberg E, Gray E, Ansorge O, Talbot K, Turner MR. Towards a TDP-43-based biomarker for ALS and FTLD. Mol Neurobiol. 2018;55:7789– 801. doi: 10.1007/s12035-018-0947-6.
- Atarashi R, Sano K, Satoh K, Nishida N. Real-time quaking-induced conversion: a highly sensitive assay for prion detection. Prion. 2011;5:150–3. doi: 10.4161/pri.5.3.16893.
- Hock EM, Polymenidou M. Prion-like propagation as a pathogenic principle in frontotemporal dementia. J Neurochem. 2016;138:163–83. doi: 10. 1111/jnc.13668.
- Saijo E, Ghetti B, Zanusso G, et al. Ultrasensitive and selective detection of 3-repeat tau seeding activity in Pick disease brain and cerebrospinal fluid. Acta Neuropathol. 2017;133:751–65. doi: 10.1007/s00401-017-1692-z.
- Saijo E, Metrick MA, Koga S, et al. 4-Repeat tau seeds and templating subtypes as brain and CSF biomarkers of frontotemporal lobar degeneration. Acta Neuropathol. 2020;139:63–77. doi: 10.1007/s00401-019-02080-2.
- Scialò C, Tran TH, Salzano G, et al. TDP-43 real-time quaking induced conversion reaction optimization and detection of seeding activity in CSF of amyotrophic lateral sclerosis and frontotemporal dementia patients. Brain Commun. 2020;2:fcaa142. doi: 10.1093/braincomms/ fcaa142.
- Ashton NJ, Janelidze S, Al Khleifat A, et al. A multicentre validation study of the diagnostic value of plasma neurofilament light. Nat Commun. 2021;12:3400. doi: 10.1038/s41467-021-23620-z.
- Petzold A. Neurofilament phosphoforms: surrogate markers for axonal injury, degeneration and loss. J Neurol Sci. 2005;233:183–98. doi: 10. 1016/j.jns.2005.03.015.
- Landqvist Waldö M, Frizell Santillo A, Passant U, et al. Cerebrospinal fluid neurofilament light chain protein levels in subtypes of frontotemporal dementia. BMC Neurol. 2013;13:54. doi: 10.1186/1471-2377-13-54.
- Rohrer JD, Woollacott IO, Dick KM, et al. Serum neurofilament light chain protein is a measure of disease intensity in frontotemporal dementia. Neurology. 2016;87:1329–336. doi: 10.1212/WNL.000000000003154.

- Zhao Y, Xin Y, Meng S, He Z, Hu W. Neurofilament light chain protein in neurodegenerative dementia: A systematic review and network metaanalysis. Neurosci Biobehav Rev. 2019;102:123–38. doi: 10.1016/j. neubiorev.2019.04.014.
- 100. Al Shweiki MR, Steinacker P, Oeckl P, et al. Neurofilament light chain as a blood biomarker to differentiate psychiatric disorders from behavioural variant frontotemporal dementia. J Psychiatr Res. 2019;113:137–40. doi: 10.1016/j.jpsychires.2019.03.019.
- 101. Finch N, Baker M, Crook R, et al. Plasma progranulin levels predict progranulin mutation status in frontotemporal dementia patients and asymptomatic family members. Brain. 2009;132:583–91. doi: 10.1093/brain/ awn352.
- 102. Galimberti D, Fumagalli GG, Fenoglio C, et al. Progranulin plasma levels predict the presence of GRN mutations in asymptomatic subjects and do not correlate with brain atrophy: results from the GENFI study. Neurobiol Aging. 2018;62:245.e9–245.e12. doi: 10.1016/j.neurobiolaging. 2017.10.016
- Ash PE, Bieniek KF, Gendron TF, et al. Unconventional translation of C9ORF72 GGGGCC expansion generates insoluble polypeptides specific to c9FTD/ALS. Neuron. 2013;77:639–46. doi: 10.1016/j.neuron.2013.02.004.
- 104. Mori K, Weng SM, Arzberger T, et al. The C9orf72 GGGGCC repeat is translated into aggregating dipeptide-repeat proteins in FTLD/ALS. Science. 2013;339:1335–338. doi: 10.1126/science.1232927.
- Gendron TF, Chew J, Stankowski JN, et al. Poly(GP) proteins are a useful pharmacodynamic marker for C9ORF72-associated amyotrophic lateral

sclerosis. Sci Transl Med. 2017;9:eaai7866. doi: 10.1126/scitranslmed. aai7866.

- Finger EC, MacKinley J, Blair M, et al. Oxytocin for frontotemporal dementia: a randomized dose-finding study of safety and tolerability. Neurology. 2015;84:174–81. doi: 10.1212/WNL.000000000001133.
- 107. Benussi, A, Dell'Era, V, Cosseddu, M, et al. Transcranial stimulation in frontotemporal dementia: A randomized, double-blind, sham-controlled trial. Alzheimers Dement. 2020;6:e12033. doi: 10.1002/trc2.12033.
- Jadhav S, Avila J, Schöll M, et al. A walk through tau therapeutic strategies. Acta Neuropathol Commun. 2019;7:22. doi: 10.1186/s40478-019-0 664-z.
- 109. Cenik B, Sephton CF, Dewey CM, et al. Suberoylanilide hydroxamic acid (vorinostat) up-regulates progranulin transcription: rational therapeutic approach to frontotemporal dementia. J Biol Chem. 2011;286: 16101–6108. doi: 10.1074/jbc.M110.193433
- Hinderer C, Miller R, Dyer C, et al. Adeno-associated virus serotype 1-based gene therapy for FTD caused by GRN mutations. Ann Clin Transl Neurol. 2020;7:1843–853. doi: 10.1002/acn3.51165.
- Lee WC, Almeida S, Prudencio M, et al. Targeted manipulation of the sortilin-progranulin axis rescues progranulin haploinsufficiency. Hum Mol Genet. 2014;23:1467–478. doi: 10.1093/hmg/ddt534.
- 112. Jiang J, Zhu Q, Gendron TF, et al. Gain of Toxicity from ALS/FTD-Linked Repeat Expansions in C9ORF72 Is Alleviated by Antisense Oligonucleotides Targeting GGGGCC-Containing RNAs. Neuron. 2016;90:535–50. doi: 10.1016/j.neuron.2016.04.006.