# **Developments in Tau PET Imaging**

Eduardo Rigon Zimmer, Antoine Leuzy, Serge Gauthier, Pedro Rosa-Neto

**ABSTRACT:** The presence of neurofibrillary tangles in the brain is a hallmark feature of several neurodegenerative diseases termed "tauopathies," including Alzheimer's disease (AD) and the tau molecular subgroup of frontotemporal lobar degeneration (FTLD-tau). Recently, several positron emission tomography (PET) radiopharmaceuticals targeting abnormal conformations of the tau protein have been developed. To date, six novel tau imaging agents—[<sup>18</sup>F]THK523, [<sup>18</sup>F]THK5105, [<sup>18</sup>F]THK5117, [<sup>18</sup>F] T807, [<sup>18</sup>F]T808, and [<sup>11</sup>C]PBB3—have been described and are considered promising as potential tau radioligands. Tau imaging agents offer the opportunity of in vivo topographical mapping and quantification of tau aggregates in parallel with clinical and cognitive assessments. As such, tau imaging is considered of key importance for progress toward earlier and more accurate diagnosis of tauopathies as well as for the monitoring of therapeutic interventions and drug development. Here, we shed light on the most important developments in tau radiopharmaceuticals, highlighting challenges, possibilities and future directions.

**RÉSUMÉ:** La présence d'enchevêtrements neurofibrillaires dans le cerveau est une des caractéristiques dans plusieurs maladies neurodégénératives appelées «tauopathies» dont font partie la maladie d'Alzheimer (MA) et le sous-moléculaire de la protéine tau de la dégénérescence fronto-temporale lobaire (DFTL-tau). Récemment, plusieurs tomographies par émission de positons (TEP) radiopharmaceutiques ont été mises au point afin de cibler avec précision les conformations anormales de la protéine tau. Six nouveaux agents d'imagerie tau [<sup>18</sup>F]THK523, [<sup>18</sup>F]THK5105, [<sup>18</sup>F]THK5117, [<sup>18</sup>F] T807, [<sup>18</sup>F]T808, et [<sup>11</sup>C]PBB3 ont été décrits à ce jour et sont considérés très prometteurs en tant que radioligands tau potentiels. Les agents d'imagerie tau ouvrent de nouvelles voies à la cartographie topographique et à la quantification in vivo des agrégats de la protéine tau en parallèle avec les évaluations cliniques et cognitives en cours. L'imagerie de la protéine tau est considérée en tant que telle comme ayant une importance capitale pour faire progresser les diagnostics actuels vers des diagnostics plus précoces et plus précis de tauopathies, ainsi que pour le suivi des interventions thérapeutiques et le développement de médicaments. La suite de cet article permettra, nous l'espérons, d'apporter plus de lumière sur les développements radiopharmaceutiques les plus importants de la protéine tau, les défis et possibilités, tout en mettant en évidence les orientations futures de cette imagerie.

Keywords: Dementia, positron emission tomography (PET), radiopharmaceuticals, tau, tauopathy

doi:10.1017/cjn.2014.15

Can J Neurol Sci. 2014; 41: 547-553

### Introduction

Tau is a phosphoprotein that belongs to the microtubule-associated family (MAP). In the human brain, tau proteins can assume six different isoforms, with each variant containing a microtubule-binding domain comprising three repeat (3R) or four repeat (4R) regions in the protein carboxy-terminal (C-terminal) as well as one or two amino acid terminal (N-terminal) inserts. Importantly, the expression of tau isoforms may not be equal across neurons. For instance, tau messenger RNAs containing exon 10—which encodes the fourth microtubule-binding domain—are not found in granular cells within the dentate gyrus. As such, tau isoforms are thought to be differentially distributed within neuronal subpopulations.

A key mediator of microtubule assembly and stability,<sup>3-5</sup> tau functionality is regulated by a wide range of serine and threonine phosphorylation sites. In addition to reducing tau's affinity for microtubules, abnormal phosphorylation of these sites results in a complementary toxic gain of function—in the form of an increased propensity for misfolding and subsequent polymerization—with this mechanism believed to occupy a central role in various

neurodegenerative conditions,  $^{6,7}$  including Alzheimer's disease (AD), and the tau molecular subgroup of frontotemporal lobar degeneration (FLTD-tau) (Table 1). In the case of AD, the accumulation of abnormally phosphorylated tau is known to proceed hierarchically—affecting first the transentorhinal pre- $\alpha$  layer (Braak stage I–II), before progressing toward limbic (Braak stage III/IV) and isocortical areas (Braak stage V/VI)—with its spread thought to occur following a shift toward prion-like self-propagation.  $^{8,9}$ 

Though quantitative assessment of cerebrospinal fluid (CSF) levels of tau and phosphorylated tau (p-tau) are currently acknowledged as biomarkers of neurodegeneration, <sup>10</sup> with levels shown to correlate with cognitive impairment in AD, <sup>11-13</sup> the collection of

From the Translational Neuroimaging Laboratory (ERZ, AL, PR-N); Alzheimer's Disease Research Unit (ERZ, AL, SG, PR-N), McGill Centre for Studies in Aging, Douglas Mental Health University Institute, Montreal, Quebec, Canada; Department of Biochemistry (ERZ), Federal University of Rio Grande do Sul, Brazil.

RECEIVED FEBRUARY 10, 2014. FINAL REVISIONS SUBMITTED APRIL 11, 2014. Correspondence to: Pedro Rosa-Neto, McGill Center for Studies in Aging, 6825 LaSalle Blvd., Montreal, Canada H4H 1R3. Email: pedro.rosa@mcgill.ca

Table 1: Tau isoforms in AD and various non-AD tauopathies

Pathology	Tau isoform
AD	3R + 4R
Diffuse neurofibrillary tangle dementia with calcifications	3R+4R
Pick's disease	3R
Cortical basal degeneration	4R
Progressive supranuclear palsy	4R
Argyrophilic grain disease	4R
Multisystem tauopathy with globular inclusions	4R

3R = three repeat tau microtubule binding domains; 4R = four repeat tau microtubule binding domains; AD = Alzheimer's disease.

CSF via lumbar puncture is invasive in nature and is associated with high inter-laboratory variability, hampering comparison of data across centers. <sup>14</sup> In addition, levels of tau and p-tau are unable to provide information regarding the topography of tau pathology in the brain, which is critical to the differential diagnosis of certain tauopathies. <sup>15,16</sup> The concept of misfolded tau as a central process underlying neurodegeneration <sup>17-20</sup> has led to the development of tau-focused therapeutics aiming to reduce tau-mediated neurodegeneration, with approaches including microtubule stabilizing agents, reduction of tau hyperphosphorylation, inhibition of tau fibril aggregation, and promotion of microtubule stability. <sup>21</sup> As such, the development of noninvasive methodologies has a high priority for determining tau pathology propagation and monitoring treatment effects in clinical trials.

Positron emission tomography (PET), a noninvasive molecular imaging method, allows for quantitative analysis of a wide array of biological processes in the living human brain. Recently, three new classes of radiopharmaceuticals with a high affinity for tau tangles have been described (Table 2). PET using tau radiopharmaceuticals holds the promise of accurate, reliable, and reproducible quantification of both regional and global tau burden, which could translate into earlier and more accurate differential diagnosis, as well as aid in monitoring disease progression and therapeutic efficacy in clinical trials.

In a recent review, we underscored the opportunity for improved modeling using tau radiopharmaceuticals and animals models. Here, we shed light on the most promising tau radiopharmaceuticals and highlight future directions for tracking tau pathology using PET molecular imaging.

### TAU RADIOPHARMACEUTICALS

Until recently, the main focus of PET molecular imaging has been the development of highly specific ligands for early detection of amyloid deposition. A variety of such tracers, including Pittsburgh compound B ([\$^{11}\$C]PiB) and several [\$^{18}\$F]-labeled tracers, have been developed and have provided important new insights into the role played by amyloid deposition in neurodegenerative disorders. \$^{27}\$ Though one tracer among these [\$^{18}\$F]FDDNP, appeared to bind both amyloid plaques and tau tangles, \$^{28}\$ a subsequent study using [\$^{3}\$H]FDDNP autoradiography in sections containing neurofibrillary tangles (NFTs) failed to demonstrate overt labeling of tau pathology because of a low affinity for NFTs.  $^{29}$  In fact, low levels of tau aggregates in the brain (relative to \$\beta\$-amyloid), as well as the multiple structural conformations it can assume, make tau tracking a more complicated task when compared with detection of \$\beta\$-amyloid deposition.  $^{30}$ 

Recently, three new classes of compounds have been developed aiming to bind tau fibrils and stand as potential tau imaging biomarkers. These include: (1) quinoline derivatives, (2) benzimidazole pyrimidine derivatives, and (3) benzothiazole derivatives. <sup>15,23,25</sup> In the following paragraphs, we describe the most important insights generated from in vitro and in vivo studies using these novel tracers (for detailed information, see Table 3).

### **Quinoline Derivatives**

The first quinoline derived tau ligand was [18F]THK523. Following optimization in the form of improved specificity, secondgeneration tracers were released in the form of [18F]THK5105 and [18F]THK5117. In vitro binding assays involving such tracers were performed using synthetic truncated tau (K18 $\Delta$ K280) fibrils, comprising four repeat regions (244-372) in the absence of lysine 280 ( $\Delta$ K280). K18 $\Delta$ K280 tau aggregates form rapidly without cofactors and exhibit similar characteristics to paired helical filamentous (PHF) tau. <sup>34,35</sup> These studies demonstrated that [<sup>18</sup>F]THK5105 and [<sup>18</sup>F]THK5117 are associated with higher binding for K18 $\Delta$ K280 tau aggregates, relative to [ $^{18}$ F] THK523.<sup>22</sup> Using histofluorescence analysis, Fodero-Tavoletti and colleagues<sup>15</sup> showed that [<sup>18</sup>F]THK523 colocalizes with tau tangles and presents negligible binding to β-amyloid plaques in hippocampal tissue obtained from AD patients. Furthermore, they showed colocalization of [18F]THK523 and tau tangles in mouse (Tg4510, tau model) tissue immunostained with tau antibodies. In contrast, there was no colocalization in a mouse model harboring human amyloid precursor protein (APP) and presentilin 1 (PS1)

Table 2: Tau Radiopharmaceutica
---------------------------------

Tracer	Biological target	K <sub>D</sub> (High-affinity binding site)	References
[18F]THK523	Tau fibrils	1.67 nM	15
[ <sup>18</sup> F]THK5105	Tau fibrils	1.45 nM	22
[ <sup>18</sup> F]THK5117	Tau fibrils	5.19 nM	22
[18F]T807	Tau fibrils	14.6 nM	23
[18F]T808	Tau fibrils	22 nM	24
[ <sup>11</sup> C]PBB3	Tau fibrils	2.5 nM	25

 $K_D$  = ligand property equal to the inverse of affinity

Table 3: Most relevant in vitro and in vivo studies conducted with tau radiopharmaceuticals

Binding studies				
Radiopharmaceutical	Binding target	Expected findings	Results	References
[ <sup>18</sup> F]THK523	Synthetic tau fibrils	Binding to tau fibrils	Two binding sites on tau fibrils (high- and low-affinity sites)	15,31
[ <sup>18</sup> F]THK5105	Synthetic tau fibrils	Binding to tau fibrils	Two binding sites on tau fibrils (high- and low-affinity sites)	22
Immunohistochemistry	7			
Fluorescence probes	Tissue	Expected findings	Results	References
THK523	Tau Tg mice (rTg4510 model)	Colocalization	THK523 colocalized with tau staining	15
THK523	AD	Colocalization	THK523 colocalized with tau tangles staining	15
THK5105	AD	Colocalization	THK5105 colocalized with tau staining	22
THK5117	AD	Colocalization	THK5117 colocalized with tau staining	22
T726 (T807 analogue)	AD	Colocalization	T726 colocalized with tau staining	23
PBB3	Tau Tg mice (PS19 mice)	Colocalization	PBB3 colocalized with tau staining	25
PBB3	AD, PID, PSP, CDB	Colocalization	PBB3 colocalized with tau staining	25
Autoradiography		•	•	•
Radiopharmaceutical	Tissue	Expected findings	Results	References
[ <sup>18</sup> F]THK523	AD	Binding to tau tangles	High binding to tau fibrils	15,31
[ <sup>18</sup> F]THK5105	AD	Binding to tau tangles	High binding to tau fibrils	22
[ <sup>18</sup> F]THK5117	AD	Binding to tau tangles	High binding to tau fibrils	22
[ <sup>18</sup> F]T807	AD	Binding to tau tangles	High binding to tau fibrils	23,32
[ <sup>18</sup> F]T808	AD	Binding to tau tangles	High binding to tau fibrils	24
[ <sup>11</sup> C]PBB3	Tau Tg mice (PS19 mice)	Binding to tau tangles	High binding to tau fibrils	25
[ <sup>11</sup> C]PBB3	AD	Binding to tau tangles	High binding to tau fibrils	25
PET				•
Radiopharmaceutical	Model/disease	Expected findings	Results	References
[ <sup>18</sup> F]THK523	Tau Tg mice (rTg4510)	High binding	Tg>Wt	15
[ <sup>18</sup> F]THK523	Amyloid Tg mice (APP/PS1 mice)	No binding	Tg = Wt	15
[ <sup>18</sup> F]THK523	AD patients	High binding	AD>HC	33
[ <sup>18</sup> F]T807	Tau/amyloid Tg mice (APPswe-Tau mice)	High binding	Tg = Wt	23
[ <sup>11</sup> C]PBB3	Tau mice (PS19)	High binding	Tg > Wt	25
[ <sup>18</sup> F]T807	AD patients	High binding	AD>MCI>HC	32
[ <sup>18</sup> F]T808	AD patients	High binding	AD>HC	37
[ <sup>11</sup> C]PBB3	AD patients	High binding	AD>HC	25
[ <sup>11</sup> C]PBB3	CBS patient	High binding	CBS > HC	25

AD = Alzheimer's disease; HC = healthy control; CBS = corticobasal syndrome; MCI = mild cognitive impairment; PID = Pick's disease; PSP = progressive supranuclear palsy; Tg = transgenic; Wt = wild-type.

mutations, a model that displays amyloidosis, but not tau tangles. [<sup>18</sup>F]THK523 bound to tau aggregates in AD hippocampal sections and not to amyloid pathology confirmed using anti-β-amyloid and anti-tau antibodies. <sup>15</sup> Furthermore, [<sup>18</sup>F]THK523 was found to accumulate in Sommer's sector (CA1) as well in layers pre- and pri-α of the entorhinal cortex in AD brain sections. These findings were consistent with the density of PHF-tau deposition, as confirmed via immunohistochemistry. <sup>31</sup> However, a recent autoradiography study showed that [<sup>18</sup>F]THK523 has affinity only for tau filaments present in AD brains, but not for tau lesions present in non-AD tauopathies. <sup>36</sup> Immunostaining with fluorescent THK5105 and THK5117 indicated colocalization with tau (AT8 antibody) in human hippocampal brain sections. <sup>22</sup>

In addition, autoradiography using [<sup>18</sup>F]THK5117 showed strong accumulation in regions displaying high amounts of tau deposition, such as the subiculum, parahippocampus, CA1 subfield, insula, inferior and middle temporal gyri, and the cingulate gyrus.<sup>22</sup> Importantly, in vitro validation using binding assays and autoradiography combined with immunohistochemistry is sine qua non for the development of novel radiopharmaceuticals. In fact, these parameters are used to define which radiopharmaceuticals should be further investigated in in vivo studies.

In vivo studies showed that [<sup>18</sup>F]THK523, [<sup>18</sup>F]THK5105, and [<sup>18</sup>F]THK5117 exhibited sufficient amounts of tracer uptake in the mouse brain after intravenous infusion, although [<sup>18</sup>F]THK5105 and [<sup>18</sup>F]THK5117 showed higher brain uptake and

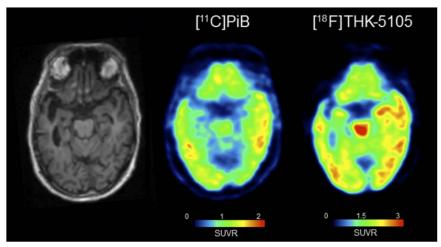

Figure 1: Co-registered MRI, [11C]PiB and [18F]THK-5105 images in a patient with Alzheimer's disease (AD). Figure depicts a structural MRI (left), [11C]PiB (center), and [18F]THK-5105 PET images (right), from a patient with dementia resulting from AD (images courtesy of Profs. V. Villemagne and N. Okamura). Images were co-registered in the plane encompassing the temporal lobe, hippocampus, orbitofrontal cortex, amygdala, midbrain, and cerebellum. MRI shows bilateral hippocampal atrophy (right > left). [11C]PIB images show high uptake (yellow-red spots) in the temporal neocortex. [18F]THK-5105 shows high uptake (yellow-red spots) in the mesial temporal as well as the temporal neocortex. The high [18F]THK-5105 uptake in the midbrain possibly represents high nonspecific binding, a finding that would prove consistent with the vast literature addressing AD imaging and neuropathology. Of note, low uptake of both [11C]PIB and [18F]THK-5105 can be seen in the cerebellum, an important finding because the cerebellum serves as the reference region when determining the standardized uptake value ratio (SUVR). A semiquantitative approach, SUVR is defined as the ratio of cortical to reference region radioactivity (i.e. tracer retention). In the case of [11C]PiB and [18F]THK-51505 here shown, the reference regions are the cerebellum (vermis excluded) and the pons, respectively.

faster clearance than [<sup>18</sup>F]THK523.<sup>22</sup> Though microPET assessment using [<sup>18</sup>F]THK523 showed higher retention in rTg4510 mice relative to APP/PS1 mice and wild-type littermates, the first clinical PET study revealed elevated white matter (WM) retention, precluding future use of [<sup>18</sup>F]THK523 in research or clinical settings.<sup>33</sup> In the case of [<sup>18</sup>F]THK5105, however, unpublished preliminary data (courtesy of professors Okamura and Villemagne) revealed labeling of tau pathology in a subject with AD, with delineated areas (e.g. hippocampus) differing from those identified using [<sup>11</sup>C]PiB (Figure 1).

### **Benzimidazole Pyrimidines**

After screening more than 900 compounds, benzimidazole pyrimidines derivatives [ $^{18}$ F]T807 and [ $^{18}$ F]T808 were developed. For characterization, a T807 analogue (T726) was used by Xia and colleagues $^{23}$  and showed a high degree of colocalization with PHF-tau but not with A $\beta_{1-42}$  in frontal lobe postmortem tissue exhibiting AD pathology.

Autoradiography using [ $^{18}$ F]T807 was conducted on frontal brain sections in three different groups classified as high PHF-tau and  $\beta$ -amyloid (group A); low PHF-tau, high  $\beta$ -amyloid (group B); and negative PHF-tau/ $\beta$ -amyloid (group C). Although strong gray matter signals were detected in group A, cortical regions from group B emitted only weak signals, and group C emitted only background signal. Comparison between double immunostained adjoining brain sections and [ $^{18}$ F]T807 autoradiography revealed that [ $^{18}$ F]T807 signals colocalized with immunostaining for PHF-tau but not with  $A\beta_{1.42}$  plaques.  $^{23}$  [ $^{18}$ F]T807 autoradiographic analysis using frontal

lobe sections provided a selectivity estimate of 29-fold for tau relative to β-amyloid, confirmed by immunohistochemistry. <sup>32</sup> In agreement, autoradiography with [<sup>18</sup>F]T808 also showed increased binding in "tau-rich" regions in AD brains, and a significant overlap in areas stained with anti-tau antibodies. <sup>24</sup> Further, [<sup>18</sup>F]T807 and [<sup>18</sup>F]T808 tracers showed fast brain uptake followed by a rapid washout in normal mice, suggesting low nonspecific binding. <sup>23,24</sup> However, [<sup>18</sup>F]T807 was insensitive to differences between APPswe-Tau and wild-type background mice. <sup>15</sup>

The first [<sup>18</sup>F]T807 PET imaging results obtained in healthy controls (HCs), mild cognitive impairment (MCI), and AD subjects showed favourable kinetics—with both rapid brain delivery and WM clearance—as well as low nonspecific WM and cortical binding in HCs. In patients with MCI and AD, a distinct pattern of tracer uptake was observed, relative to the cerebellum—comprising lateral temporal, mesial temporal, parietal, occipital, and frontal cortices—mirroring the current understanding of tau deposition, as described by Braak and Braak.<sup>32</sup> Similar findings were obtained using [<sup>18</sup>F]T808, with increasing signal intensity within these regions noted as a function of clinical severity. Although difficult to determine because of the small sample size, these results suggest that a 30- to 50-minute imaging time point may prove sufficient with respect to differentiating HCs from subjects with AD, with a time frame of 80 to 100 minutes optimal for detection of smaller amounts of tau deposits.<sup>37</sup>

### Benzothiazole Derivative: [11C]PBB3

Following a screening of several fluorescent chemicals with affinity for  $\beta$ -sheet conformations, a PBB class of ligands was

recently developed for visualization of diverse structural forms of tau inclusions. The most promising of these tracers is [<sup>11</sup>C]PBB3, which shows good pharmacokinetic properties and robust binding to tau inclusions in small animals and humans.<sup>25</sup>

In vitro and ex vivo fluorescence microscopy showed that PBB3 clearly identified tau inclusions in tau transgenic mice (PS19 line, harbouring P301S FTDP-17 mutation). Additionally, in vitro autoradiography studies showed that [\$^{11}\$C]PBB3 produced high-contrast signals in the tissue of PS19 mice and AD patients with low nonspecific binding. Ex vivo autoradiography likewise demonstrated selectivity for tau inclusions in the PS19 mouse model. \$^{25}\$ These findings were supported by preclinical in vivo assessment showing that [\$^{11}\$C]PBB3 identified tau inclusions in the PS19 mouse model.

The first exploratory clinical [\$^{11}\$C]PBB3 PET study for patients with probable AD showed minimal nonspecific WM binding and rapid brain delivery. [\$^{11}\$C]PBB3 signal was found to accumulate in the limbic system in mild AD, with expansion to most cortical areas with progression through moderate AD, consistent with Braak stage V/VI. Interestingly, a slight retention of [\$^{11}\$C]PBB3 was noted around the hippocampus in a normal control subject who had shown a decline of several points on the Mini-Mental Status Examination (MMSE), similar to early Braak stages. Finally, elevated [\$^{11}\$C]PPB3 binding was noted in the basal ganglia of a patient diagnosed with corticobasal syndrome, supporting the use of [\$^{11}\$C]PPB3 to detect tau lesions in both AD and non-AD tauopathies.

## SUMMARY OF GENERAL PROPERTIES OF TAU RADIOPHARMACEUTICALS

The association between autoradiographic and immunohistochemical findings across multiple brain regions in both human and transgenic mouse brain tissue revealed the colocalization of all tracers with immunoreactive tau antibodies, indicating high selectivity for tau aggregates. Furthermore, autoradiography studies have provided specific and nonspecific binding, number of available binding sites, and affinity, parameters crucial for the interpretation of PET studies (for review, see (39); Table 2). Additionally, the tau tracers here reviewed possess desirable properties for consideration as potential neuroimaging probes, including high lipophilicity, low molecular weight, high selectivity/ affinity, and rapid plasma clearance. <sup>39,40</sup>

# Possibilities and Challenges for in vivo Tracking of Tau Pathology

Clinical PET using such tau radiopharmaceuticals should be viewed as a work in progress. Initial PET studies using [<sup>18</sup>F] THK523 ruled out its use in clinical settings because of elevated WM binding. However, optimized second-generation compounds remain under investigation and carry promise for future use because of their expected specificity for AD forms of tau. In the case of [<sup>18</sup>F]T807 and [<sup>18</sup>F]T808, clinical studies conducted thus far indicate their ability to track cognitive decline—as indexed by MMSE scores—as well as the propagation of tau pathology, according to Braak staging. In the case of [<sup>11</sup>C]PBB3, despite findings highlighting its potential to detect tau pathology in both AD and non-AD tauopathies, its short half-life (20 minutes) limits its use to imaging centers possessing an onsite cyclotron and

specialized radiochemistry, making it unsuitable for widespread clinical use.

Based on these early clinical studies, tau tracers may facilitate the differential diagnosis of AD—where tau tangles are composed of equimolar 3R and 4R isoforms<sup>41</sup>—and non-AD tauopathies, where tau tangles contain predominantly 3R or 4R isoforms. When combined with complementary structural and functional imaging approaches, the use of tau tracers may allow for improved detection and characterization of mixed pathology and refine our current understanding of the link between tau deposition, metabolic change, and brain atrophy. At the same time, tau tracers may provide further insight into the link between alterations in tau protein distribution that accompany normal aging and performance decrements on neuropsychological measures in nondemented elderly individuals. <sup>42</sup> In the context of clinical trials involving tau-directed therapeutics, tau PET ligands may serve as diagnostic biomarkers to guide population enrichment strategies, to calculate sample size, and to increase the statistical power via population stratification or through use as baseline predictors. 43 In parallel, tau-ligands can serve as endpoint biomarkers to monitor the rate of disease progression as well as response to therapy. Finally, tau ligands may aid in the testing of new hypotheses, including the hypothesis that β-amyloid and tau pathology arise independently in sporadic AD, with incident β-amyloid pathophysiology interacting synergistically with an antecedent limbic/brainstem tauopathy. 10,44

Despite the promise held by the tracers discussed here, a number of challenges remain. Given that structural polymorphisms are the rule rather than the exception, 45 with a given tau isoform assuming various conformations, and different isoforms assuming similar forms ultrastructurally, 46 the distribution of such tau aggregates within the brain varies by phenotype. 45 Though an advantage in terms of differential diagnosis, the underlying assumption-namely, that binding of tau ligands will be comparable across the spectrum of tau polymorphisms—is unlikely. 45 In addition, the ability of tracers to bind tau may be affected by different posttranslational modifications<sup>47</sup> such that a given radiotracer may be able to bind PHF-tau but not other ultrastructural tau conformations, such as straight filaments or randomly coiled filaments. Additionally, tau deposition from normal aging must be addressed to provide a reliable threshold and avoid false positives given the presence of tau pathology in a certain percentage of cognitively normal individuals. 48,49 Finally, additional PET studies incorporating increased subject numbers and a wider range of tauopathies are necessary to further validate the use of tau ligands in clinical settings.

### CONCLUSION

The growing interest in tau radiopharmaceutical will surely contribute to significant advancements in the field. Indeed, it is expected that many additional tau-focused radiopharmaceuticals will soon be examined. Current tau tracers hold translational value in terms of characterizing the link between the progression of tau pathology and cognitive impairment as well as in terms of monitoring treatment effects in clinical trials using tau-focused therapeutics. Finally, tau tracers hold the potential for inclusion as biomarkers of neurodegeneration, to be used alone or in parallel with CSF tau measurements in order to achieve an improved understanding of tauopathies.

### ACKNOWLEDGEMENTS AND FUNDING

The authors thank Professors Victor Villemagne and Noboyuki Okamura for providing Figure 1.

This work was supported by the Canadian Institutes of Health Research (CIHR; MOP-11-51-31), Alzheimer's Association (NIRG-12-259245), Fonds de Recherche du Québec - Santé (FRQS; Chercheur Boursier), the Allan Tiffin Trust (Infrastructure), the Conselho Nacional de Desenvolvimento Cientifico e Tecnológico (CNPq, Brazil), Fundação de Amparo à Pesquisa do Rio Grande do Sul (Fapergs, Brazil), and INCT for Excitotoxicity and Neuroprotection/CNPq.

### STATEMENT OF AUTHORSHIP

ERZ and AL contributed equally to this work. ERZ and AL were responsible for the conception and design of the review and for drafting and revising the manuscript. SG and PRN were responsible for revising the manuscript.

#### REFERENCES

- Buee L, Bussiere T, Buee-Scherrer V, Delacourte A, Hof PR. Tau protein isoforms, phosphorylation and role in neurodegenerative disorders. Brain Res Brain Res Rev. 2000;33(1):95-130.
- Goedert M, Spillantini MG, Jakes R, Rutherford D, Crowther RA. Multiple isoforms of human microtubule-associated protein tau: sequences and localization in neurofibrillary tangles of Alzheimer's disease. Neuron. 1989;3(4):519-26.
- Weingarten MD, Lockwood AH, Hwo SY, Kirschner MW. A protein factor essential for microtubule assembly. Proc Natl Acad Sci U S A. 1975;72(5):1858-62.
- Cleveland DW, Hwo SY, Kirschner MW. Physical and chemical properties of purified tau factor and the role of tau in microtubule assembly. J Mol Biol. 1977;116(2):227-47.
- Horio T, Hotani H. Visualization of the dynamic instability of individual microtubules by dark-field microscopy. Nature. 1986; 321(6070):605-7.
- Jucker M, Walker LC. Pathogenic protein seeding in Alzheimer disease and other neurodegenerative disorders. Ann Neurol. 2011;70(4):532-40.
- Spires-Jones TL, Stoothoff WH, de Calignon A, Jones PB, Hyman BT. Tau pathophysiology in neurodegeneration: a tangled issue. Trends Neurosci. 2009;32(3):150-9.
- de Calignon A, Polydoro M, Suarez-Calvet M, et al. Propagation of tau pathology in a model of early Alzheimer's disease. Neuron. 2012;73(4):685-97.
- Braak H, Braak E. Neuropathological stageing of Alzheimer-related changes. Acta Neuropathol. 1991;82(4):239-59.
- Jack CR Jr., Knopman DS, Jagust WJ, et al. Tracking pathophysiological processes in Alzheimer's disease: an updated hypothetical model of dynamic biomarkers. Lancet Neurol. 2013;12(2):207-16.
- Shaw LM, Vanderstichele H, Knapik-Czajka M, et al. Cerebrospinal fluid biomarker signature in Alzheimer's disease neuroimaging initiative subjects. Ann Neurol. 2009;65(4):403-13.
- Buerger K, Teipel SJ, Zinkowski R, et al. CSF tau protein phosphorylated at threonine 231 correlates with cognitive decline in MCI subjects. Neurology. 2002;59(4):627-9.
- Augustinack JC, Schneider A, Mandelkow EM, Hyman BT. Specific tau phosphorylation sites correlate with severity of neuronal cytopathology in Alzheimer's disease. Acta Neuropathol. 2002; 103(1):26-35.
- Mattsson N, Blennow K, Zetterberg H. Inter-laboratory variation in cerebrospinal fluid biomarkers for Alzheimer's disease: united we stand, divided we fall. Clin Chem Lab Med. 2010;48(5):603-7.
- Fodero-Tavoletti MT, Okamura N, Furumoto S, et al. 18F-THK523: a novel in vivo tau imaging ligand for Alzheimer's disease. Brain. 2011;134(Pt 4):1089-100.
- Spies PE, Claassen JAHR, Slats D, Olde Rikkert MGM, Verbeek MMK, Kessels RPC. Cerebrospinal fluid tau and amyloid

- beta proteins do not correlate with cognitive functioning in cognitively impaired memory clinic patients. CNS Spectrum. 2010;15(9):588-93.
- Goedert M, Jakes R. Mutations causing neurodegenerative tauopathies. Biochim Biophys Acta. 2005;1739(2-3):240-50.
- von Bergen M, Barghorn S, Li L, et al. Mutations of tau protein in frontotemporal dementia promote aggregation of paired helical filaments by enhancing local beta-structure. J Biol Chem. 2001;276(51):48165-74.
- Gotz J, Gladbach A, Pennanen L, et al. Animal models reveal role for tau phosphorylation in human disease. Biochim Biophys Acta. 2010;1802(10):860-71.
- Roberson ED, Scearce-Levie K, Palop JJ, et al. Reducing endogenous tau ameliorates amyloid beta-induced deficits in an Alzheimer's disease mouse model. Science. 2007;316 (5825):750-4.
- Giacobini E, Gold G. Alzheimer disease therapy-moving from amyloid-beta to tau. Nat Rev Neurol. 2013;9(12):677-86.
- Okamura N, Furumoto S, Harada R, et al. Novel 18F-labeled arylquinoline derivatives for noninvasive imaging of tau pathology in Alzheimer disease. J Nucl Med. 2013;54(8):1420-7.
- Xia CF, Arteaga J, Chen G, et al. [(18)F]T807, a novel tau positron emission tomography imaging agent for Alzheimer's disease. Alzheimers Dement. 2013;9(6):666-76.
- Zhang W, Arteaga J, Cashion DK, et al. A highly selective and specific PET tracer for imaging of tau pathologies. J Alzheimers Dis. 2012;31(3):601-12.
- Maruyama M, Shimada H, Suhara T, et al. Imaging of tau pathology in a tauopathy mouse model and in Alzheimer patients compared to normal controls. Neuron. 2013;79(6): 1094-1108.
- Zimmer ER, Leuzy A, Bhat V, Gauthier S, Rosa-Neto P. In vivo tracking of tau pathology using positron emission tomography (PET) molecular imaging in small animals. Transl Neurodegener. 2014;3(1):6.
- Rowe CC, Ng S, Ackermann U, et al. Imaging beta-amyloid burden in aging and dementia. Neurology. 2007;68(20):1718-25.
- Agdeppa ED, Kepe V, Liu J, et al. Binding characteristics of radiofluorinated 6-dialkylamino-2-naphthylethylidene derivatives as positron emission tomography imaging probes for beta-amyloid plaques in Alzheimer's disease. J Neurosci. 2001; 21(24):RC189.
- Thompson PW, Ye L, Morgenstern JL, et al. Interaction of the amyloid imaging tracer FDDNP with hallmark Alzheimer's disease pathologies. J Neurochem. 2009;109(2):623-30.
- Mukaetova-Ladinska EB, Harrington CR, Roth M, Wischik CM. Biochemical and anatomical redistribution of tau protein in Alzheimer's disease. Am J Pathol. 1993;143(2):565-78.
- Harada R, Okamura N, Furumoto S, et al. Comparison of the binding characteristics of [18F]THK-523 and other amyloid imaging tracers to Alzheimer's disease pathology. Eur J Nucl Med Mol Imaging. 2013;40(1):125-32.
- Chien DT, Bahri S, Szardenings AK, et al. Early clinical PET imaging results with the novel PHF-tau radioligand [F-18]-T807.
   J Alzheimers Dis. 2013;34(2):457-68.
- Villemagne VL, Furumoto S, Fodero-Tavoletti MT, et al. In vivo evaluation of a novel tau imaging tracer for Alzheimer's disease. Eur J Nucl Med Mol Imaging. 2014;41(5):816-26.
- Barghorn S, Davies P, Mandelkow E. Tau paired helical filaments from Alzheimer's disease brain and assembled in vitro are based on beta-structure in the core domain. Biochemistry. 2004;43 (6):1694-703.
- von Bergen M, Barghorn S, Muller SA, et al. The core of tau-paired helical filaments studied by scanning transmission electron microscopy and limited proteolysis. Biochemistry. 2006;45(20): 6446-57.
- Fodero-Tavoletti MT, Furumoto S, Taylor L, et al. Assessing THK523 selectivity for tau deposits in Alzheimer's disease and non Alzheimer's disease tauopathies. Alzheimers Res Ther. 2014;6(1):11.
- Chien DT, Szardenings AK, Bahri S, et al. Early clinical PET imaging results with the novel PHF-tau radioligand [F18]-T808.
  J Alzheimers Dis. 2014;38(1):171-84.

- Langstrom B, Andren PE, Lindhe O, Svedberg M, Hall H. In vitro imaging techniques in neurodegenerative diseases. Mol Imaging Biol. 2007;9(4):161-75.
- Laruelle M, Slifstein M, Huang Y. Relationships between radiotracer properties and image quality in molecular imaging of the brain with positron emission tomography. Mol Imaging Biol. 2003;5(6):363-75.
- Pike VW. PET radiotracers: crossing the blood-brain barrier and surviving metabolism. Trends Pharmacol Sci. 2009;30(8):431-40.
- Kouri N, Whitwell JL, Josephs KA, Rademakers R, Dickson DW. Corticobasal degeneration: a pathologically distinct 4R tauopathy. Nat Rev Neurol. 2011;7(5):263-72.
- Mukaetova-Ladinska EB, Harrington CR, Roth M, Wischik CM. Alterations in tau protein metabolism during normal aging. Dementia. 1996;7(2):95-103.
- Wu L, Rosa-Neto P, Gauthier S. Use of biomarkers in clinical trials of Alzheimer disease: from concept to application. Mol Diagn Ther. 2011;15(6):313-25.

- Braak H, Del Tredici K. The pathological process underlying Alzheimer's disease in individuals under thirty. Acta Neuropathol. 2011;121(2):171-81.
- Villemagne VL. The challenges of tau imaging. Future Neurol. 2012;7(4):409-21.
- Wegmann S, Jung YJ, Chinnathambi S, Mandelkow EM, Mandelkow E, Muller DJ. Human tau isoforms assemble into ribbon-like fibrils that display polymorphic structure and stability. J Biol Chem. 2010;285(35):27302-13.
- Martin L, Latypova X, Terro F. Post-translational modifications of tau protein: implications for Alzheimer's disease. Neurochem Int. 2011;58(4):458-71.
- Braak H, Braak E. Frequency of stages of Alzheimer-related lesions in different age categories. Neurobiol Aging. 1997;18(4):351-7.
- Knopman DS, Parisi JE, Salviati A, et al. Neuropathology of cognitively normal elderly. J Neuropathol Exp Neurol. 2003; 62(11):1087-95.