Suprasellar Mature Teratoma/Dermoid Cyst with the Poké Ball Sign

Artur Ramos Sarmet dos Santos[®], Danilo Alves de Araujo, Ananda Altoé, Diogo Goulart Corrêa

Keywords: Dermoid cyst, Poké Ball sign, MRI

doi:10.1017/cjn.2021.210

Can J Neurol Sci. 2022; 49: 797-798

A 15-year-old male patient presented with persistent headache, refractory to analgesia, and panhypopituitarism. Brain magnetic resonance imaging (MRI) revealed a well-defined suprasellar cystic lesion, with internal fat-fluid level, presenting hyperintense signal in its upper aspect, due to fat, low signal in its lower portion, due to fluid, and a floating round structure with isointense signal in the central region, on T1-weighted imaging, without gadolinium enhancement (Figure 1). The lesion had the appearance of the "Poké Ball sign," compatible with suprasellar mature cystic teratoma/dermoid cyst. The patient was submitted to craniotomy for lesion resection and histopathological analysis, which confirmed the diagnosis.

Although some authors consider dermoid cyst and mature cystic teratoma to be synonymous, others consider that mature

cystic teratomas are congenital inclusion cysts composed of well-differentiated cells from at least two of the three germ cell layers (ectoderm, mesoderm, and endoderm), whereas dermoid cysts occur when the ectodermal component predominates in the cyst. Generally, they contain sebaceous glands and desquamated epithelium. They are also extremely rare, accounting for 0.5% of all primary intracranial tumors and are slightly more common in females. 3

Dermoid cyst in the central nervous system is usually identified by the demonstration of internal fat on imaging exams. On MRI, this lesion has a high signal on T1-weighted imaging, associated with signal suppression on fat-suppressed sequences, confirming the fat content. On computed tomography, fat can be characterized by its low density.^{3,4}

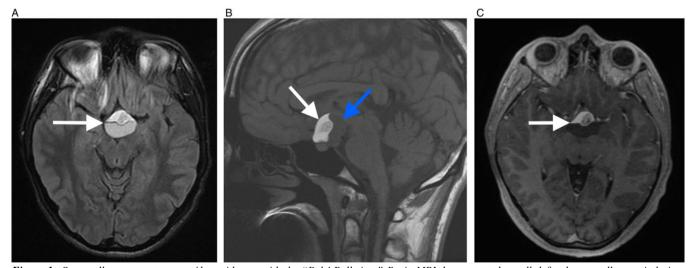

Figure 1: Suprasellar mature teratoma/dermoid cyst, with the "Poké Ball sign." Brain MRI demonstrated a well-defined suprasellar cystic lesion, with internal fat-fluid level on FLAIR (arrow in A). On T1-weighted imaging, the lesion presented with hyperintense signal in its upper aspect, which represented the fat portion (white arrow in B), and hypointense signal in its dependent portion, which represented the fluid portion (blue arrow in B). The lesion also had a floating round structure, with isointense signal, configuring the "Poké Ball sign." There was no gadolinium enhancement (arrow in C). Histopathologic examination revealed a mature teratoma/dermoid cyst.

From the Department of Radiology, Federal Fluminense University, Niterói, Brazil (ARSdS, DAdA, DGC); and Department of Radiology, State Brain Institute, Rio de Janeiro, Brazil (AA, DGC)

Received June 25, 2021. Final Revisions Submitted August 6, 2021. Date of Acceptance August 30, 2021.

Correspondence to: Artur Ramos Sarmet dos Santos, Department of Radiology, Federal Fluminense University, Avenida Marquês de Paraná, 303, Centro, Niterói, Rio de Janeiro 24070-035, Brazil. Email: a.sarmet@hotmail.com



Figure 2: Drawing of the original Poké Ball, from the Pokémon series. The red portion represents the fat, which is less dense and stays in the upper portion of the cyst. The white portion represents the fluid, which is in denser, and stays in the dependent portion of the cyst. The central round portion represents the floating nodule in the fat-fluid interface, composed of multiple spherules of fibrin, keratin, fat, sebum, and hair.

Originally, Poké Ball is a round compartment, used to store pokémons, from the Japanese cartoon series Pokémon (Figure 2). The "Poké Ball sign" is a radiological finding widely described in mature ovarian cystic teratomas, characterized by a cyst with a fat-fluid level, associated with a globular structure floating in its central portion. Histopathologically, the cyst is represented by oily fluid in its dependent portion and fat in its superior portion. The central floating round component usually is composed of multiple spherules of fibrin, keratin, fat, sebum, and hair. To the best of our knowledge, this sign has not yet been described in intracranial mature teratomas/dermoid cysts, although it is well described in the ovaries. Although some authors reported a sensitivity of 25% for this sign, it can be considered pathognomonic of teratoma. Use of the diagnosis of intracranial dermoid cyst/teratoma.

Imaging exams are fundamental for both diagnosis and surgical planning. Resection is the only effective treatment for dermoid cysts. MRI accurately evaluates the topography, size, structures involved by the lesion and estimates the extent of resection, allowing an appropriate surgical approach and early diagnosis. This is important because one possible complication of a dermoid cyst is rupture, in which fat droplets spread out into

the subarachnoid space, causing chemical meningitis.⁷ Thus, an early diagnosis may prevent this complication and assist in the proper surgical planning, reducing the risk of intraoperative rupture.

Therefore, the "Poké Ball sign" is very illustrative of the importance of imaging in diagnosis and surgical planning in these cases, by directly suggesting a histological diagnosis.

DISCLOSURES

The authors do not have anything to disclose.

STATEMENT OF AUTHORSHIP

ARSdS undertook conception, drafted the article, and had final approval of the last version.

DAdA collected the patient data, edited the article, and had final approval of the last version.

AA collected the patient data and had final approval of the last version

DGC edited the article, provided direct supervision, and had final approval of the last version.

REFERENCES

- Outwater EK, Siegelman ES, Hunt JL. Ovarian teratomas: tumor types and imaging characteristics. Radiographics. 2001;21:475– 90. DOI 10.1148/radiographics.21.2.g01mr09475.
- Chen VW, Ruiz B, Killeen JL, Coté TR, Wu XC, Correa CN. Pathology and classification of ovarian tumors. Cancer. 2003;97:2631–42. DOI 10.1002/cncr.11345.
- Giambelluca D, Caruana G, Cannella R. The Poké Ball sign in mature ovarian cystic teratoma. Abdom Radiol (NY). 2021;46:396–97. DOI 10.1007/s00261-020-02608-1.
- Kuyumcu G, Jhaveri M. Ruptured spinal dermoid cyst. Can J Neurol Sci. 2017;44:601–02. DOI 10.1017/cjn.2017.26.
- Şahin H, Akdoğan AI, Ayaz D, Karadeniz T, Sancı M. Utility of the "foating ball sign" in diagnosis of ovarian cystic teratoma. Turk J Obstet Gynecol. 2019;16:118–23. DOI 10.4274/tjod.galenos. 2019.67209.
- Vaz-Guimaraes F, Koutourousiou M, de Almeida JR, et al. Endoscopic endonasal surgery for epidermoid and dermoid cysts: a 10-year experience. J Neurosurg. 2019;130:368–78. DOI 10. 3171/2017.7.JNS162783.
- Osborn AG, Preece MT. Intracranial cysts: radiologic-pathologic correlation and imaging approach. Radiology. 2006;239:650– 64. DOI 10.1148/radiol.2393050823.