# The Canadian Le Journal Journal of Canadien des Neurological Sciences Sciences Neurologiques

#### **SPECIAL FEATURES**

Article Sinal Cord Blood Flow Measured with Microspheres Following Spinal Cord Injury in the Rat M. Christopher Wallace and Charles H. Tator Modification of Motor Output to Compensate for Unanticipated Load Condi- tions During Rapid Voluntary Movements R. C. Lee, C. Lucier, B.E. Mustard and D.G. White Vein of Galen Malformation with Cerebral Calcification: A Reversible Cause of Neurodegenerative Disease Stephen J. Phillips, Joseph M. Dooley and Peter R. Camfield Numbness of Half of the Tongue R.M. Sadler, T. Curran and W.E.M. Pryce-Phillips Hemiageusia, Hemianaesthesia and Hemiatrophy of the Tongue Michael J. Strong and John H. Noseworthy An Unusual Form of Motor Neuron Disease Following a Cat Bite Arthur J. Hudson, Harry V. Vinters, R. Charles Povey, Leslie A. Hatch, Dean H. Percy, John H. Noseworthy and John C.E. Kaufmann Marcelino G. Reyes, Alexander Tal, David Abrahamson and Maurice Schwartz 1 Creutzfeldt-Iakob Disease: Correlation of Focal Electroencephalographic Abnormalities and Clinical Signs Douglas E. Eggertson and Neelan Pillay 17 Optic Neuritis and Myelopathy in Systemic Lupus Erythematosus Stephen Oppenheimer and B.I. Hoffbrand "Whiplash" - Injury of the 2nd Cervical Ganglion and Nerve Milliam S. Keith 1 Malignant Intracranial Fibrous Histiocytomas. Histologic, Ultrastructural and Immunohistochemical Studies of Two Cases A.A.F. Sima, R.T. Ross, G. Hoag, B. Rozdilsky and M. Diocee 1 Primary Malignant Tumours of the Trigeminal Nerve F.B. Maroun, M. Sadler, G.P. Murray, M. Mangan, G. Mathieson, J.C. Jacob and A. Kwan 1 CORRESPONDENCE BOOK REVIEWS NOTES AND ANNOUNCEMENTS CALENDAR OF EVENTS	Harold J. Hoffman and May S.M. Smith diopathic Spasmodic Torticollis: Pathophysiology and Treatment — Review	8
Spinal Cord Blood Flow Measured with Microspheres Following Spinal Cord Injury in the Rat       M. Christopher Wallace and Charles H. Tator         Modification of Motor Output to Compensate for Unanticipated Load Condi- tions During Rapid Voluntary Movements       R.G. Lee, G.E. Lucier, B.E. Mustard and D.G. White         Vein of Galen Malformation with Cerebral Calcification: A Reversible Cause of Neurodegenerative Disease       Stephen J. Phillips, Joseph M. Dooley and Peter R. Camfield         Numbness of Half of the Tongue       R.M. Sadler, T. Curran and W.E.M. Pryce-Phillips         Hemiageusia, Hemianaesthesia and Hemiatrophy of the Tongue       Pryce-Phillips         Michael J. Strong and John H. Noseworthy       Michael J. Strong and John H. Noseworthy         An Unusual Form of Motor Neuron Disease Following a Cat Bite Arthur J. Hudson, Harry V. Vinters, R. Charles Povey, Leslie A. Hatch, Dean H. Percy, John H. Noseworthy and John C.E. Kaufmann       Maurice Schwartz         Nemaline Myopathy in an Adult with Primary Hypothyroidism Marcelino G. Reyes, Alexander Tal, David Abrahamson and Maurice Schwartz       Maurice Schwartz         Creutzfeldt-Jakob Disease: Correlation of Focal Electroencephalographic Abnormalities and Clinical Signs       Douglas E. Eggertson and Neelan Pillay         Optic Neuritis and Myelopathy in Systemic Lupus Erythematosus Stephen Oppenheimer and B.I. Hoffbrand       Milliam S. Keith         "Whiplash" - Injury of the 2nd Cervical Ganglion and Nerve       William S. Keith         "Whiplash" - Injury of the 2nd Cervical Ganglion and Nerve       William S. Ke		8
Injury in the Rat	ORIGINAL ARTICLES	
Injury in the Rat	Spinal Cord Blood Flow Measured with Microspheres Following Spinal Cord	
Vein of Galen Malformation with Cerebral Calcification: A Reversible Cause of         Neurodegenerative Disease       Stephen J. Phillips, Joseph M. Dooley         and Peter R. Camfield       11         Numbness of Half of the Tongue       Pryce-Phillips         Hemiageusia, Hemianaesthesia and Hemiatrophy of the Tongue       Pryce-Phillips         Michael J. Strong and John H. Noseworthy       10         An Unusual Form of Motor Neuron Disease Following a Cat Bite       Michael J. Strong and John H. Noseworthy         Arthur J. Hudson, Harry V. Vinters, R. Charles Povey, Leslie A. Hatch, Dean H. Percy, John H. Noseworthy and John C.E. Kaufmann       11         Nemaline Myopathy in an Adult with Primary Hypothyroidism       Maurice Schwartz       11         Creutzfeldt-Jakob Disease: Correlation of Focal Electroencephalographic       11         Abnormalities and Clinical Signs       Douglas E. Eggertson and Neelan Pillay       11         Tourette-like Syndrome Following Low Dose Short-term Neuroleptic Treatment       Samarthji Lal and Esam AlAnsari       11         Optic Neuritis and Myelopathy in Systemic Lupus Erythematosus Stephen Oppenheimer and B.I. Hoffbrand       11         "Whiplash" - Injury of the 2nd Cervical Ganglion and Nerve William S. Keith       11         Malignant Intracranial Fibrous Histiocytomas. Histologic, Ultrastructural and Immunohistochemical Studies of Two Cases G. Hoag, B. Rozdilsky and M. Diocee       11 <t< td=""><td>njury in the Rat</td><td>9</td></t<>	njury in the Rat	9
and Peter R. Camfield Numbness of Half of the Tongue R.M. Sadler, T. Curran and W.E.M. Pryce-Phillips Hemiageusia, Hemianaesthesia and Hemiatrophy of the Tongue Michael J. Strong and John H. Noseworthy An Unusual Form of Motor Neuron Disease Following a Cat Bite Arthur J. Hudson, Harry V. Vinters, R. Charles Povey, Leslie A. Hatch, Dean H. Percy, John H. Noseworthy and John C.E. Kaufmann Marcelino G. Reyes, Alexander Tal, David Abrahamson and Maurice Schwartz 1 Creutzfeldt-Jakob Disease: Correlation of Focal Electroencephalographic Abnormalities and Clinical Signs Douglas E. Eggertson and Neelan Pillay Tourette-like Syndrome Following Low Dose Short-term Neuroleptic Treat- ment Optic Neuritis and Myelopathy in Systemic Lupus Erythematosus Stephen Oppenheimer and B.I. Hoffbrand 1 "Whiplash" - Injury of the 2nd Cervical Ganglion and Nerve William S. Keith Malignant Intracranial Fibrous Histiocytomas. Histologic, Ultrastructural and Immunohistochemical Studies of Two Cases A.A.F. Sima, R.T. Ross, G. Hoag, B. Rozdilsky and M. Diocee 1 Primary Malignant Tumours of the Trigeminal Nerve Malignant Tumours of the Trigeminal Nerve Maignant Announ, M. Sadler, G.P. Murray, M. Mangan, G. Mathieson, J.C. Jacob and A. Kwan 1 CORRESPONDENCE BOOK REVIEWS NOTES AND ANNOUNCEMENTS CALENDAR OF EVENTS 1 1 1 1 1 1 1 1 1 1 1 1 1	Vein of Galen Malformation with Cerebral Calcification: A Reversible Cause of	9
Pryce-Phillips 11 Hemiageusia, Hemianaesthesia and Hemiatrophy of the Tongue Michael J. Strong and John H. Noseworthy 11 An Unusual Form of Motor Neuron Disease Following a Cat Bite Arthur J. Hudson, Harry V. Vinters, R. Charles Povey, Leslie A. Hatch, Dean H. Percy, John H. Noseworthy and John C.E. Kaufmann Nemaline Myopathy in an Adult with Primary Hypothyroidism Marcelino G. Reyes, Alexander Tal, David Abrahamson and Maurice Schwartz Creutzfeldt-Jakob Disease: Correlation of Focal Electroencephalographic Abnormalities and Clinical Signs Douglas E. Eggertson and Neelan Pillay Tourette-like Syndrome Following Low Dose Short-term Neuroleptic Treat- ment Optic Neuritis and Myelopathy in Systemic Lupus Erythematosus Stephen Oppenheimer and B.I. Hoffbrand "Whiplash" - Injury of the 2nd Cervical Ganglion and Nerve William S. Keith Malignant Intracranial Fibrous Histiocytomas. Histologic, Ultrastructural and Immunohistochemical Studies of Two Cases A.A.F. Sima, R.T. Ross, G. Hoag, B. Rozdilsky and M. Diocee Primary Malignant Tumours of the Trigeminal Nerve M. Sadler, C.P. Murray, M. Mangan, G. Mathieson, J.C. Jacob and A. Kwan CORRESPONDENCE BOOK REVIEWS NOTES AND ANNOUNCEMENTS CALENDAR OF EVENTS	and Peter R. Camfield	10
Hemiageusia, Hemianaesthesia and Hemiatrophy of the Tongue       Michael J. Strong and John H. Noseworthy         An Unusual Form of Motor Neuron Disease Following a Cat Bite       Arthur J. Hudson, Harry V. Vinters, R. Charles Povey, Leslie A. Hatch, Dean H. Percy, John H. Noseworthy and John C.E. Kaufmann       1         Nemaline Myopathy in an Adult with Primary Hypothyroidism       1         Marcelino G. Reyes, Alexander Tal, David Abrahamson and Maurice Schwartz       1         Creutzfeldt-Jakob Disease: Correlation of Focal Electroencephalographic Abnormalities and Clinical Signs       1         Courtete-like Syndrome Following Low Dose Short-term Neuroleptic Treat- ment       Samarthji Lal and Esam AlAnsari         Whiplash" - Injury of the 2nd Cervical Ganglion and Nerve       1         William S. Keith       1         Malignant Intracranial Fibrous Histiocytomas. Histologic, Ultrastructural and Immunohistochemical Studies of Two Cases       A.A.F. Sima, R.T. Ross, G. Hoag, B. Rozdilsky and M. Diocee         Primary Malignant Tumours of the Trigeminal Nerve       F.B. Maroun, M. Mangan, G. Mathieson, J.C. Jacob and A. Kwan         NoCRRESPONDENCE       1         BOOK REVIEWS       1         NOTES AND ANNOUNCEMENTS       1         CALENDAR OF EVENTS       1		10
Michael J. Strong and John H. Noseworthy An Unusual Form of Motor Neuron Disease Following a Cat Bite Arthur J. Hudson, Harry V. Vinters, R. Charles Povey, Leslie A. Hatch, Dean H. Percy, John H. Noseworthy and John C.E. Kaufmann Nemaline Myopathy in an Adult with Primary Hypothyroidism Marcelino G. Reyes, Alexander Tal, David Abrahamson and Maurice Schwartz Creutzfeldt-Jakob Disease: Correlation of Focal Electrooencephalographic Abnormalities and Clinical Signs Douglas E. Eggertson and Neelan Pillay Tourette-like Syndrome Following Low Dose Short-term Neuroleptic Treat- ment Optic Neuritis and Myelopathy in Systemic Lupus Erythematosus Stephen Oppenheimer and B.I. Hoffbrand "Whiplash" - Injury of the 2nd Cervical Ganglion and Nerve William S. Keith Immunohistochemical Studies of Two Cases G. Hoag, B. Rozdilsky and M. Diocee Primary Malignant Tumours of the Trigeminal Nerve Solder, G.P. Murray, M. Mangan, G. Mathieson, J.C. Jacob and A. Kwan NOTES AND ANNOUNCEMENTS CALENDAR OF EVENTS	Hemiageusia, Hemianaesthesia and Hemiatrophy of the Tongue	
Arthur J. Hudson, Harry V. Vinters, R. Charles Povey, Leslie A. Hatch, Dean H. Percy, John H. Noseworthy and John C.E. Kaufmann Marcelino G. Reyes, Alexander Tal, David Abrahamson and Maurice Schwartz 1 Creutzfeldt-Jakob Disease: Correlation of Focal Electroencephalographic Abnormalities and Clinical Signs Douglas E. Eggertson and Neelan Pillay Tourette-like Syndrome Following Low Dose Short-term Neuroleptic Treat- ment	Michael J. Strong and John H. Noseworthy	10
Nemaline Myopathy in an Adult with Primary Hypothyroidism       Marcelino G. Reyes, Alexander Tal, David Abrahamson and Maurice Schwartz         Marcelino G. Reyes, Alexander Tal, David Abrahamson and Maurice Schwartz       Maurice Schwartz         Creutzfeldt-Jakob Disease: Correlation of Focal Electroencephalographic         Abnormalities and Clinical Signs       Douglas E. Eggertson and Neelan Pillay         Tourette-like Syndrome Following Low Dose Short-term Neuroleptic Treatment       Samarthji Lal and Esam AlAnsari         Optic Neuritis and Myelopathy in Systemic Lupus Erythematosus       Stephen Oppenheimer and B.I. Hoffbrand         "Whiplash" - Injury of the 2nd Cervical Ganglion and Nerve       William S. Keith         Malignant Intracranial Fibrous Histiocytomas. Histologic, Ultrastructural and Immunohistochemical Studies of Two Cases       A.A.F. Sima, R.T. Ross, G. Hoag, B. Rozdilsky and M. Diocee         Primary Malignant Tumours of the Trigeminal Nerve       F.B. Maroun, M. Sadler, G.P. Murray, M. Mangan, G. Mathieson, J.C. Jacob and A. Kwan       NCORRESPONDENCE         BOOK REVIEWS       1         NOTES AND ANNOUNCEMENTS       1         CALENDAR OF EVENTS       1	Arthur J. Hudson, Harry V. Vinters, R. Charles Povey, Leslie A. Hatch,	
Maurice Schwartz       1         Creutzfeldt-Jakob Disease: Correlation of Focal Electroencephalographic       1         Abnormalities and Clinical Signs       Douglas E. Eggertson and Neelan Pillay       1         Tourette-like Syndrome Following Low Dose Short-term Neuroleptic Treat- ment       Samarthii Lal and Esam AlAnsari       1         Optic Neuritis and Myelopathy in Systemic Lupus Erythematosus       1       1         "Whiplash" - Injury of the 2nd Cervical Ganglion and Nerve       William S. Keith       1         Malignant Intracranial Fibrous Histiocytomas. Histologic, Ultrastructural and Immunohistochemical Studies of Two Cases       A.A.F. Sima, R.T. Ross,       1         Primary Malignant Tumours of the Trigeminal Nerve       F.B. Maroun,       1         M. Sadler, G.P. Murray, M. Mangan, G. Mathieson, J.C. Jacob and A. Kwan       1         CORRESPONDENCE       1         BOOK REVIEWS       1         NOTES AND ANNOUNCEMENTS       1         CALENDAR OF EVENTS       1	Nemaline Myopathy in an Adult with Primary Hypothyroidism	1
Creutzfeldt-Jakob Disease: Correlation of Focal Electroencephalographic         Abnormalities and Clinical Signs       Douglas E. Eggertson and Neelan Pillay         Tourette-like Syndrome Following Low Dose Short-term Neuroleptic Treatment       Samarthji Lal and Esam AlAnsari         Optic Neuritis and Myelopathy in Systemic Lupus Erythematosus       Stephen Oppenheimer and B.I. Hoffbrand         "Whiplash" - Injury of the 2nd Cervical Ganglion and Nerve       William S. Keith         Malignant Intracranial Fibrous Histiocytomas. Histologic, Ultrastructural and         Immunohistochemical Studies of Two Cases       A.A.F. Sima, R.T. Ross,         G. Hoag, B. Rozdilsky and M. Diocee       Primary Malignant Tumours of the Trigeminal Nerve       F.B. Maroun,         M. Sadler, G.P. Murray, M. Mangan, G. Mathieson, J.C. Jacob and A. Kwan       1         CORRESPONDENCE       1         BOOK REVIEWS       1         NOTES AND ANNOUNCEMENTS       1		1
Tourette-like Syndrome Following Low Dose Short-term Neuroleptic Treat- ment       Samarthji Lal and Esam AlAnsari       11         Optic Neuritis and Myelopathy in Systemic Lupus Erythematosus       Stephen Oppenheimer and B.I. Hoffbrand       11         "Whiplash" - Injury of the 2nd Cervical Ganglion and Nerve       William S. Keith       11         "Whiplash" - Injury of the 2nd Cervical Ganglion and Nerve       William S. Keith       11         Malignant Intracranial Fibrous Histiocytomas. Histologic, Ultrastructural and Immunohistochemical Studies of Two Cases       A.A.F. Sima, R.T. Ross,       1         Malignant Tumours of the Trigeminal Nerve       F.B. Maroun,       1         M. Sadler, G.P. Murray, M. Mangan, G. Mathieson, J.C. Jacob and A. Kwan       1         CORRESPONDENCE       1         BOOK REVIEWS       1         NOTES AND ANNOUNCEMENTS       1         CALENDAR OF EVENTS       1		•
Optic Neuritis and Myelopathy in Systemic Lupus Erythematosus       Stephen Oppenheimer and B.I. Hoffbrand       1         "Whiplash" - Injury of the 2nd Cervical Ganglion and Nerve       William S. Keith       1         "Malignant Intracranial Fibrous Histiocytomas. Histologic, Ultrastructural and       1         Immunohistochemical Studies of Two Cases       A.A.F. Sima, R.T. Ross,         G. Hoag, B. Rozdilsky and M. Diocee       1         Primary Malignant Tumours of the Trigeminal Nerve       F.B. Maroun,         M. Sadler, G.P. Murray, M. Mangan, G. Mathieson, J.C. Jacob and A. Kwan       1         CORRESPONDENCE       1         BOOK REVIEWS       1         NOTES AND ANNOUNCEMENTS       1         CALENDAR OF EVENTS       1		1
"Whiplash" - Injury of the 2nd Cervical Ganglion and Nerve       William S. Keith         Malignant Intracranial Fibrous Histiocytomas. Histologic, Ultrastructural and       Immunohistochemical Studies of Two Cases         Malignant Intracranial Fibrous Histiocytomas. Histologic, Ultrastructural and       Immunohistochemical Studies of Two Cases         Malignant Intracranial Fibrous Histiocytomas. Histologic, Ultrastructural and       Immunohistochemical Studies of Two Cases         Primary Malignant Tumours of the Trigeminal Nerve       A.A.F. Sima, R.T. Ross,         M. Sadler, G.P. Murray, M. Mangan, G. Mathieson, J.C. Jacob and A. Kwan       Immunohistochemical Studies         CORRESPONDENCE       1         BOOK REVIEWS       1         NOTES AND ANNOUNCEMENTS       1         CALENDAR OF EVENTS       1	Optic Neuritis and Myelopathy in Systemic Lupus Erythematosus	
Malignant Intracranial Fibrous Histiocytomas. Histologic, Ultrastructural and         Immunohistochemical Studies of Two Cases       A.A.F. Sima, R.T. Ross,         G. Hoag, B. Rozdilsky and M. Diocee       1         Primary Malignant Tumours of the Trigeminal Nerve       F.B. Maroun,         M. Sadler, G.P. Murray, M. Mangan, G. Mathieson, J.C. Jacob and A. Kwan       1         CORRESPONDENCE       1         BOOK REVIEWS       1         NOTES AND ANNOUNCEMENTS       1         CALENDAR OF EVENTS       1	"Whiplash" - Injury of the 2nd Cervical Ganglion and Nerve	-
Primary Malignant Tumours of the Trigeminal Nerve       F.B. Maroun,         M. Sadler, G.P. Murray, M. Mangan, G. Mathieson, J.C. Jacob and A. Kwan       1         CORRESPONDENCE       1         BOOK REVIEWS       1         NOTES AND ANNOUNCEMENTS       1         CALENDAR OF EVENTS       1	Malignant Intracranial Fibrous Histiocytomas. Histologic, Ultrastructural and	1
CORRESPONDENCE       1         BOOK REVIEWS       1         NOTES AND ANNOUNCEMENTS       1         CALENDAR OF EVENTS       1	Primary Malignant Tumours of the Trigeminal Nerve F.B. Maroun,	1
BOOK REVIEWS 1 NOTES AND ANNOUNCEMENTS 1 CALENDAR OF EVENTS 1	M. Sadler, G.P. Murray, M. Mangan, G. Mathieson, J.C. Jacob and A. Kwan	1
NOTES AND ANNOUNCEMENTS	CORRESPONDENCE	1
CALENDAR OF EVENTS		1
		1
XXIst CANADIAN CONGRESS OF NEUROLOGICAL SCIENCES		1



XXI Canadian Congress of Neurological Sciences London, Ontario

June 24 - 28, 1986

https://doi.org/10.1017/S0317167100035939 Published online by Cambridge University Pr

## The Official Journal of

The Canadian Neurological Society The Canadian Neurosurgical Society The Canadian Society of Clinical Neurophysiologists The Canadian Association for Child Neurology

# FOR THE VASCULAR HEAD PAIN PUZZLE







Sandoz Canada Inc., Dorval, Quebec H9R 4P5

https://doi.org/10.1017/S0317167100035939 Published online by Cambridge University Press

# The Canadian Journal of Neurological Sciences



## Le Journal Canadien des Sciences Neurologiques

Editor/Rédacteur en chef Robert G. Lee Calgary Associate Editors/Rédacteurs associés André Barbeau Montreal Harvey B. Sarnat Calgary Founding Editor/Fondateur-rédacteur Robert T. Ross Winnipeg Book Review Editor/Rédacteur de critiques de livres T. Peter Seland Calgary Managing Editor/Adjoint administratif Sally A. Gregg Calgary News Editor/Rédacteur des Nouvelles Thomas P. Morley Toronto

## **Editorial Board/Conseil Scientifique**

Albert J. Aguayo Montreal Henry J.M. Barnett London Larry Becker Toronto Paul Bédard Quebec George Ebers London Guy Geoffroy Montreal Yves Lamarre Montreal William J. Logan Toronto Morton Low Vancouver John Murphy Toronto Thomas J. Murray Halifax André Olivier Montreal Donald Paty Vancouver Sidney J. Peerless London Terry Picton Ottawa Jean Reiher Sherbrooke Leo P. Renaud Montreal Matthew W. Spence Halifax John Stewart Montreal Charles Tator Toronto Simon Verret Quebec Bryce Weir Edmonton

### Publications Committee/Comité de Rédaction

John Wherre	tt Toronto
Terry Myles	Calgary

Andrew Eisen Vancouver John Tibbles Halifax

The Canadian Neurosurgical Society

#### The Official Journal of:/La Revue Officielle de:

## The Canadian Neurological Society

La Société Canadienne	0		de Neurochirurgie	
President/Président —	Robert F. Nelson	President/Président —	Charles Tator	
Secretary-Treasurer/	Garth M. Bray,	Secretary-Treasurer/ —	Alain Godon,	
Secrétaire-Trésorier	650 Cedar Avenue,	Secrétaire-Trésorier	12361 Notre-Dame-des Anges St.,	
	Montreal, Quebec		Montreal, Quebec	
	H3G 1A4		H4J 2C3	
The Canadian Society of Clinical Neurophysiologists		The Canadian Association for Child Neurology L'Association Canadienne de Neurologie Pédiatrique		
La Société Canadienne de Neurophysiologues Clinics				
La Société Canadienne	de Neurophysiologues Clinics	L'Association Canadien	ne de Neurologie Pédiatrique	
	de Neurophysiologues Clinics Terence Picton	L'Association Canadien President/Président —	<b>3</b>	
	Terence Picton		Frederick Andermann	
President/Président —	Terence Picton	President/Président	Frederick Andermann	
President/Président — Secretary-Treasurer/ —	Terence Picton R. Gordon Blair	President/Président — Secretary-Treasurer/ —	Frederick Andermann Daune L. McGregor,	
President/Président — Secretary-Treasurer/ —	Terence Picton R. Gordon Blair 25 Leonard Avenue	President/Président — Secretary-Treasurer/ —	Frederick Andermann Daune L. McGregor, Hospital for Sick Children	

The Canadian Journal of Neurological Sciences is published quarterly by University of Calgary Press. The annual subscription rate is \$40.00 for Canada and the U.S.A. \$44.00 elsewhere. Interns, Residents Pre- and Post-Doctoral Students \$20.00 per annum. Single copies \$12.00 each. All communications and subscriptions should be sent to the Editor, Canadian Journal of Neurological Sciences, Room 1496, Faculty of Medicine, University of Calgary, 330 Hospital Drive N.W., Calgary, Alberta, Canada T2N 4N1. Telephone: (403) 220-3062. COPYRIGHT # 1985 by THE CANADIAN JOURNAL OF NEUROLOGICAL SCIENCES INC. No part of this journal may be reproduced in any form without the prior permission of The Canadian Journal of Neurological Sciences. Mailed under second class registration number 3307. Postage paid at Calgary, Alberta. This journal is indexed by Index Medicus, Excerpta Medica and Current Contents — Clinical Practice and Life Sciences.

Le Journal Canadien des Sciences Neurologiques est publié trimestriellement par les Presses de l'Université de Calgary. L'abonnement annuel est de \$40.00 pour le Canada et les Etats-Unis; \$44.00 ailleurs. Internes, résidents, fellows pré et post-doctoral: \$20.00 par an. Toutes les communications et les abonnement doivent être adressés à l'Editeur, Journal des Sciences Neurologiques, chambre 1496, Faculté de Médecine, Université de Calgary, 3330 Hospital Drive N.W., Calgary, Alberta, T2N 4N1. Téléphone (403) 220-3062. DROITS D'AUTEUR & 1985: THE CANADIAN JOURNAL OF NEUROLOGICAL SCIENCES INC. Aucune partie de ce Journal ne peut être reproduite, sous quelque forme que ce soit, sans la

DROITS D'AUTEUR \* 1985: THE CANADIAN JOURNAL OF NEUROLOGICAL SCIENCES INC. Aucune partie de ce Journal ne peut être reproduite, sous quelque forme que ce soit, sans la permission préalable du Journal Canadien des Sciences Neurologiques. Posté sous permis de second classe no 3307. Port payé à Calgary, Alberta. Le Journal est cité et indexé dans Index Medicus, Excerpta Medica et Current Contents — Clinical Practice et Life Sciences.

Advertising representative/Représentant de publicité Keith Health Care Communications, 289 Rutherford Road S.,

Suite 11, Brampton, Ontario, Canada L6W 3R9 — (416) 457-8009

Printer/Imprimeur McAra Printing Limited, 105, 2507 - 12th Street N.E., Calgary, Alberta T2E 7L5

ISSN 0317 - 1671

# CONFRONT THE REALITIES OF PARKINSON'S DISEASE

# Problems of long-term therapy with levodopa compounds

- Performance fluctuations Early morning stiffness
- End-of-dose deterioration
- On-off phenomenon

# During the course of a day<sup>(1)</sup>



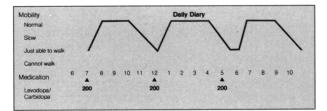

Once a clear pattern is determined, two treatment approaches are possible:

and/or
 More frequent, smaller doses
 of levodopa

# Add PARIODE For improved quality of life

# A case of study: Wearing-off of levodopa



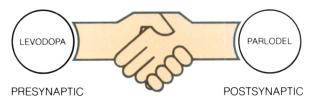

# After an average of seven years of therapy with levodopa compounds, adding Parlodel resulted in...<sup>(2)</sup>

# A reduced severity of levodopa complications

## % patients improved



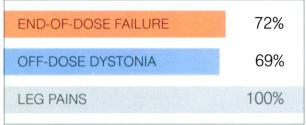

Adapted from the Hoehn Study<sup>(2)</sup>. Parlodel dose range: 12.4-20 mg/day

# An improvement in mean neurological scores

% improvement





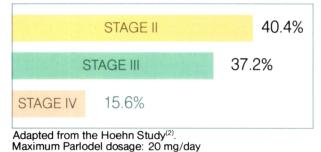

# An effective alternative to increased levodopa



# ADD PARIODE For added control

ACTIONS Parlodel (bromocriptine mesylate) is a dopaminomimetic ergot derivate with D<sub>2</sub> type dopamine receptor agonist activity, and has also D<sub>1</sub> dopamine receptor antagonist properties. The dopaminomimetic activity of bromocriptine in the striatum is considered responsible for the clinical benefits seen in selected patients with Parkinson's Disease, when low doses of the drug are gradually added to levodopa therapy in patients on long-term treatment who develop late side effects of levodopa or no longer respond to the medication. Excessive dopaminomimetic drive may, however, provoke psychotic and other adverse reactions

LISTED ON ALL LISTED UNCIAL FORMULARIES

The extreme variability in G.I. tract absorption, and the extensive and individually variable first-pass metabolism is responsible for the broad variability in plasma concentrations of bromocriptine and, in part, for the variability in dose response.

INDICATIONS\* Parkinson's Disease: Parlodel (bromcoriptine mesylate) has been found to be clinically useful as an adjunct to levodopa (usually with a decar-boxylase inhibitor), in the symptomatic management of selected patients with Parkinson's Disease who experience prominent dyskinesia or wearing off reactions on long-term levodopa therapy.

Patients on long-term treatment who are beginning to deteriorate on levodopa therapy may be controlled by reducing the dose of levodopa and adjusting the frequency and schedule of drug administration. Patients maintained on optimal dosages of levodopa who still experience prominent dyskinesia and/or end-of-dose there here a therapy here of the mother accommitmet up of Failure, may benefit from the concomitant use of Parlodel, by decreasing the occurrence and/or severity of these manifestations. Since rapid escalation of bromocriptine doses causes severe adverse reactions, bromocriptine doses causes severe adverse reactions, it is recommended to combine a slow increase of Parlodel, usually with a concomitant, gradual and limit-ed reduction of levodopa dosage. Continued efficacy of bromocriptine for more than two years has not been established and there is some evidence that its efficacy tends to wane. Evidence available indicates that there is tends to wane. Evidence available indicates that there is no consistent benefit from bromocriptine in patients who have not responded previously to levodopa, and studies have shown significantly more adverse reactions in bromocriptine treated patients than in patients treated with levodopa. Parlodel is not recommended in the treatment of newly diagnosed patients or as the sole treatment of newly diagnosed patients or as the sole medication in Parkinson's Disease.

CONTRAINDICATIONS Other than sensitivity to ergot alkaloids, no absolute contraindications to treatmen with Parlodel (bromocriptine mesylate) are known. For procedure during pregnancy see "Use in Pregnancy" under Precautions.

WARNINGS Long-term treatment (6-36 months) with Parlodel in doses of 20 to 100 mg/day has been associated with pulmonary infiltrates, pleural effusion and thickening of the pleura in a few patients. Where Parlodel was discontinued, these changes slowly reverted to normal.

**PRECAUTIONS** Parlodel (bromocriptine mesylate) may cause hypotension, primarily postural; periodic monitoring of the blood pressure, particularly during the first days of therapy, is advisable. In some patients *dizzi-ness* (vertigo) may occur with Parlodel; patients should therefore be cautioned against activities requiring rapid and provide represent the division and attractivities requiring rapid and precise responses such as driving an automobile or operating dangerous machinery until their response has been determined.

Care should be exercised when administering Parlodel concomitantly with phenothiazines or antihypertensive agents. Due to drug interaction at the receptor site, dosage should be adjusted accordingly.

Alcohol should be avoided during treatment with Parlodel. In some patients, the concomitant use of Parlodel and alcohol has given rise to alcohol intoler-ance and an increase in the severity and incidence of Parlodel's possible adverse reactions.

Parlodel should always be taken with food. In cases where severe adverse effects, such as nausea, vomiting, vertigo or headaches are severe or persisting, the therapeutic dosage of Parlodel should be reduced to one-hall tablet daily (1.25 mg) and increased gradually to that recommended.

As with all medication, Parlodel should be kept safely out of the reach of children.

Use in Pregnancy If the patient wishes to become pregnant, Parlodel (bromocriptine mesylate) should be stopped as soon as possible after conception is sus-pected. In this event immunological confirmation should be done immediately. When pregnancy is confirmed, Parlodel, like all other drugs, should be discontinued un-less, in the opinion of the treating physician, the possi-ble benefit to the patient outweighs the potential risk to

In human studies with Parlodel (reviewed by Turkalj, I.), there were 1410 reported pregnancies, which yielded 1236 live and 5 stillborn infants from women who took Parlodel (bromocriptine mesylate) during early pregnan-cy. Among the 1241 infants, 43 cases (31 minor and 12 major) of congenital anomalies were reported. The inci-dence (446%) and two of conceptible melformations dence (3.46%) and type of congenital malformations and the incidence of spontaneous abortions (11.13%) in this group of pregnancies does not exceed that gen-erally reported for such occurrences in the population at large

Gynecological Supervision All women patients receiving Parlodel continuously for six months or more should have a gynecological examination before therapy, yearly if still menstruating, and six-monthly if menopausal. The examination should include cervical and, if possible, endometrial cytology. Post-menopausal women on estrogen therapy should be excluded from Parlodel therapy at the discretion of the physican be-cause estrogen induced uterine bleeding may mask the presence of pathological lesions. presence of pathological lesions.

A lifetime rat study revealed that some animals devel-oped uterine tumors and endometrial carcinoma thought to be due to a state of induced estrogen dominance. However, clinical experience in women with a variety of hyperprolactinemic and other conditions, treated with Parlodel for months or years, failed to demonstrate abnormal trends in hormonal levels or in endometrial cytology.

Normoprolactinemic women treated with Parlodel should be given the lowest effective dose necessary to relieve their symptoms, in order to avoid the possibility of suppression of prolactin below normal levels, with a consequent impairment of luteal function.

Use in Parkinson's Disease: Use of Parlodel (bromocriptine mesylate), particularly in high doses, may be associated with mental confusion and mental disturbances. Since patients with Parkinson's Disease may manifest varying degrees of dementia, caution should be exercised when treating such patients with Parlodel

Parlodel administered alone or concomitantly with levodopa may cause visual or auditory hallucinations. These usually resolve with dosage reduction, but dis-continuation of Parlodel may be required in some cases. Rarely, after high doses, have hallucinations persisted for several weeks following discontinuations persisted for several weeks following discontinuation of Parlodel. Caution should be exercised when administering Parlodel to patients with a history of myocardial infarction, particularly if they have a residual atrial, nodal or ventricular arrhythmia.

Symptomatic hypotension can occur and, therefore, caution should be exercised when administering Parlodel, particularly in patients receiving antihyper-tensive medication. Periodic evaluation of hepatic, hematopoietic, cardiovascular and renal function is recommended

Drug Interactions: The concomitant use of erythromycin may increase bromocriptine plasma levels

ADVERSE REACTIONS The most frequently ob-ADVERSE REACTIONS THE most inequently dob served adverse reactions are nausea, vomiting, headache and gastrointestinal side effects such as abdominal pain, diarrhea and constipation. All these effects may be minimized or even prevented by giving small initial doses of bromocriptine and by taking it with food.

Postural hypotension which can, on rare occasions, lead to fainting and "shock-like" syndromes have been reported in sensitive patients. This is most likely to occur during the first few days of Parlodel treatment. When bromocriptine is added to levodopa therapy, the when bronder burne is added to levelop a therapy, the incidence of adverse reactions may increase. The most common newly appearing adverse reactions in combi-nation therapy were: nausea, abnormal involuntary movements, hallucinations, confusion, "on-off" phenomenon, dizziness, drowsiness, faintness, fainting, vomiting, asthenia, abdominal discomfort, visual dis-vertexes the taking increasing development. turbance, ataxia, insomnia, depression, hypotension, shortness of breath, constipation and vertigo.

Less common adverse reactions include, anorexia Less common adverse reactions include, anorexia, anxiety, blepharospasm, dry mouth, dysphagia, edema of the feet and ankles, erythromelalgia, epileptiform seizures, fatigue, headache, lethargia, mottling of skin, nasal stuffiness, nervousness, nightmares, parethesia, skin rash, urinary frequency, urinary incontinence, uri-nary retention and rarely signs of symptoms of ergotism such as tingling of fingers, cold feet, numbness, muscle cramps of feet and legs or exacerbation of Raynaud's eventrome. syndrome

Parlodel, like all other drugs, should be discontinued un-less, in the opinion of the treating physician, the possi-ble benefit to the patient outweighs the potential risk to https://db/df/90.1017/S0317167100035939 Published online by Cambridge University Press

The occurrence of adverse reactions may be lessened by temporarily reducing dosage to one-half tablet two or three times daily.

SYMPTOMS AND TREATMENT OF OVERDOSE There have been several reports of acute overdosage

with Parlodel (bromocriptine mexylate) in children and adults. No life threatening reactions have occurred. Symptoms reported included nausea, vomiting, dizzi-ness, drowsiness, hypotension, sweating and hallu-cinations. Management is largely symptomatic; the cardiovascular system should be monitored. Metoclopramide can be used to antagonize the emesis and hallucinations in patients who have taken high doses.

DOSAGE AND ADMINISTRATION Parlodel (bromocriptine mesylate) should always be taken with food.

Although Parlodel (bromocriptine mesylate) has been found clinically useful in decreasing the severity and frequency of "on-off" fluctuations of late levodopa thera py, the decision to use bromcoriptine as adjunctive treat-ment and the selection of dosage rust be individualized in each case. A low dose is recommended. The initial dose of Pariodel is one half of a 2.5 mg tablet (1.25 mg) at bedtime with food to establish initial tolerance. Theredose of Parlocel is one hair of a 2.5 mg tablet (1.25 mg) at bedtime with food to establish initial tolerance. There-after, the recommended dosage is 2.5 mg tablet twice divided doses, with meals, (half a 2.5 mg tablet twice daily). The dosage may be increased very gradually, if necessary, by adding an additional 2.5 mg per day, once every 2 to 4 weeks, to be taken always in divided doses with meals. Increments should usually never exceed 2.5 mg. Clinical assessments are recommended at two week intervals or less during dosage ittration, to ensure that the lowest effective dosage is not exceeded. The usual dosage range is from a few milligrams to 40 mg daily in two or three divided doses with meals. The median dose varies with the experience of individual investigators, but can be around 10 mg daily or higher. During initial titration it is recommended that the dosage of levodopa should be maintained, if possible. Subse-quently, it might be desirable to combine a slow in-crease of bromocriptine with a concomitant, limited and gradual reduction of levodopa.

#### AVAILABILITY

- 1. TABLETS each containing 2.5 mg bromocriptine, as mesylate, available in bottles of 100.
- Scored 7 mm, round compressed white tablets with "XC" on one side and "PARLODEL" on the reverse.
- 2. CAPSULES each containing 5 mg bromocriptine, as mesylate, available in bottles of 100. Caramel and white size 3 hard shell capsules with "PARLODEL" on one side and "5 mg" on the other.

#### REFERENCES

- . Grimes J.D. Medical Review Series (Handbook No. 4) 1984;14
- Hoehn M, Elton RL. Low dosages of bromocriptine added to levodopa in Parkinson's disease. Neurology 1985;35:199-206





PAAB CCPP

For information on other approved indications, please consult the Parlodel product monograph, available to physicians and pharmacists on request.



**DANTEC** 

DANTEC Electromedical & Scientific Equipment Ltd. 140 Shorting Road, Scarborough, Ontario, M1S 3S6, Canada Phone: (416) 298-2091 — Telex: 065-25137

# Evomatic<sup>®</sup> 4000/8000

– for evoked potentials in:

#### **Neurophysiology** Evaluation of Tumors, Traumas, Degenerative and Vascular diseases.

**Psychology & Psychiatry** The study of Language, Performance, Senile Dementia and Psychosis.

## Otolaryngology

Early detection of Tumors, Lesions of the Cochlear Organ and the Brain Stem.

## Ophthalmology

Separating Retinal Lesions from Opacities in the Refractory Media.

### Surgery

Intraoperative monitoring during surgery of Spine, Heart, Eye and Posterior Fossa.

## **Pediatrics**

Assessment of Hearing and Visual Acuity.

## Research

In Neurophysiology, Drug Industry, Psychology, Space Science, etc.





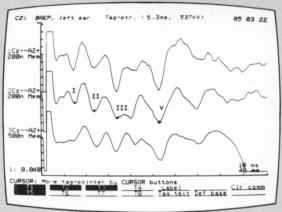

Auditory Objective Hearing Level 50 dB

(v)



# For the management of Vertigo

## Proven efficacy

"(Serc) is now a proven, useful therapeutic agent in the treatment of Ménière's disease, especially in the control of vertigo."1

## Restores vestibular responses

"In a preliminary trial (Wilmot 1971) using objective testing of both auditory and vestibular function,...the results showed statistical significance in favour of Serc."2

# Reduced severity of episodic vertigo

"...a significant improvement in favour of the drug (Serc) with regard to vertigo, tinnitus and deafness. Vertigo was the most responsive symptom."1

# Well tolerated

"No adverse reactions were observed."1

### **REFERENCES:**

1 Frew, I.J.C. et al: Postgrad. Med. J.; 52:501-503, 1976. 2Wilmot, T.J. et al: J. Laryng. Otol; 9:833-840, 1976.

## PRESCRIBING INFORMATION

INDICATIONS: SERC may be of value in reducing the episodes of vertigo in Meniere's disease. No claim is made for the effectiveness of SERC in the symptomatic treatment of any form of vertigo other than that associated with Meniere's disease.

DOSAGE AND ADMINISTRATION: The usual adult dosage has been one to two tablets (4 mg. each) ad-ministered orally three times a day.

Recommended starting dose is two tablets three times daily. Therapy is then adjusted as needed to maintain patient response. The dosage has ranged from two tablets per day to eight tablets per day. No more than eight tablets are recommended to be taken in any one day

SERC (betahistine hydrochloride) is not recommended for use in children. As with all drugs, SERC should be kept out of reach of children.

CONTRAINDICATIONS: Several patients with a history of peptic ulcer have experienced an exacerbation of symptoms while using SERC. Although no causual relation has been established SERC is contraindicated in the presence of peptic ulcer and in patients with a history of this condition. SERC is also contraindicated in patients with pheochromocytoma.

PRECAUTIONS: Although clinical intolerance to SERC by patients with bronchial asthma has not been demonstrated, caution should be exercised if the drug is used in these patients.

USE IN PREGNANCY: The safety of SERC in pregnancy has not been established. Therefore, its use in pregnancy or lactation, or in women of childbearing age requires that its potential benefits be weighed against the possible risks.

ADVERSE REACTIONS: Occasional patients have experienced gastric upset, nausea and headache HOW SUPPLIED: Scored tablets of 4 mg each in bottles of 100 tablets

Full prescribing information available on request.





PAAB CCPP

# Something



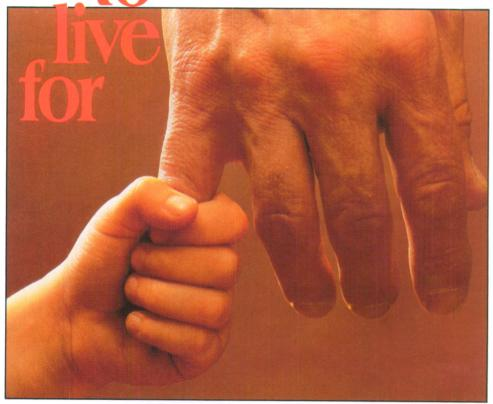

Parkinson's syndrome is an insidious assault on the lifestyles of more than 58,000 Canadians.

For these individuals, daily, routine habits like knotting a tie, or pinning the hair, are often impossible tasks.

Symmetrel<sup>®</sup> can help many of these patients gain a better hold on their daily lives, and helps you to control the syndrome.

As initial, or adjunctive therapy, Symmetrel<sup>®</sup> for Parkinson's syndrome offers:

- few significant side effects, even after long-term use.<sup>1</sup>
- noticeable benefits within 24 hours of start-up dose.<sup>1</sup>
- easy usage with levodopa and anticholinergics.<sup>1</sup>
- simple dosage regimen; simple titration.



For brief prescribing information see page xv

Du Pont Pharmaceuticals Mississauga, Ontario L5M 2J4



®TM CCPP

## **BRIEF PRESCRIBING INFORMATION**

# ANOTHER UNEVENTFUL DAY.

# DILANTIN

Extended Phenytoin Sodium Capsules, U.S.P. 100 mg ANTICONVULSANT

### INDICATIONS

Dilantin is indicated for the control of generalized tonic-clonic (grand mal) seizures and complex partial (psychomotor) seizures.

### CONTRAINDICATIONS

Dilantin is contraindicated in those patients with a history of hypersensitivity to hydantoin products.

### WARNINGS

Abrupt withdrawal of phenytoin in epileptic patients may precipitate status epilepticus.

Phenytoin is not indicated in seizures due to hypoglycemia or other causes which may be immediately identified and corrected.

Phenytoin metabolism may be significantly altered by the concomitant use of other drugs such as:

**A.** Barbiturates may enhance the rate of metabolism of phenytoin. This effect, however, is variable and unpredictable. It has been reported that in some patients the concomitant administration of carbamazepine resulted in an increased rate of phenytoin metabolism.

**B.** Coumarin anticoagulants, disulfiram, phenylbutazone, and sulfaphenazole may inhibit the metabolism of phenytoin, resulting in increased serum levels of the drug. This may lead to an increased incidence of nystagmus, ataxia, or other toxic signs.

**C.** Isoniazid inhibits the metabolism of phenytoin so that with combined therapy, patients who are slow acetylators may suffer from phenytoin intoxication.

**D.** Tricyclic antidepressants in high doses may precipitate seizures, and the dosage of phenytoin may have to be adjusted accordingly.

**Usage in Pregnancy:** The effects of Dilantin in human pregnancy and nursing infants are unknown.

The prescribing physician will have to determine the risk/benefit in treating or counselling epileptic women of childbearing potential.

#### PRECAUTIONS

The liver is the chief site of biotransformation of phenytoin, patients with impaired liver function may show early signs of toxicity. Elderly patients or those who are gravely ill may show early signs of toxicity.

A small percentage of individuals who have



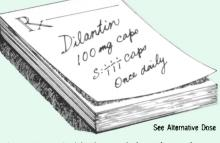

been treated with phenytoin have been shown to metabolize the drug slowly. Slow metabolism may be due to limited enzyme availability and lack of induction; it appears to be genetically determined.

Phenytoin has been associated with reversible lymph node hyperplasia. If lymph node enlargement occurs in patients on phenytoin, every effort should be made to substitute another anticonvulsant drug or drug combination.

Drugs that control generalized tonic-clonic (grand mal) seizures are not effective for absence (petit mal) seizures. Therefore, if both conditions are present, combined drug therapy is needed.

Hyperglycemia, resulting from the drug's inhibitory effect on insulin release, has been reported. Phenytoin may also raise the blood sugar level in persons already suffering from hyperglycemia.

### **ADVERSE REACTIONS**

**Central Nervous System:** The most common manifestations encountered with phenytoin therapy include nystagmus, ataxia, slurred speech, and mental confusion. Dizziness, insomnia, transient nervousness, motor twitchings, and headache have also been observed. These side effects may disappear with continuing therapy at a reduced dosage level.

Gastrointestinal System: Phenytoin may cause nausea, vomiting, and constipation. Administration of the drug with or immediately after meals may help prevent gastrointestinal discomfort.

**Integumentary System:** Dermatological manifestations sometimes accompanied by fever have included scarlatiniform or morbil-liform rashes.

Hemopoietic System: Hemopoietic complications, some fatal, have occasionally been reported in association with administration of phenytoin. These have included thrombocytopenia, leukopenia, granulocytopenia, agranulocytosis, and pancytopenia. Other: Gingival hyperplasia occurs frequently; this incidence may be reduced by good oral hygiene including gum massage, frequent brushing and appropriate dental care. Polyarthropathy and hirsutism occur occasionally. Hyperglycemia has been reported. Toxic hepatitis, liver damage, and periarteritis nodosa may occur and can be fatal.

#### **MANAGEMENT OF OVERDOSE**

The mean lethal dose in adults is estimated to be 2 to 5 grams. The cardinal initial symptoms are nystagmus, ataxia and dysarthria. The patient then becomes comatose, the pupils are unresponsive and hypotension occurs. Death is due to respiratory depression and apnea. Treatment is nonspecific since there is no known antidote. First, the stomach should be emptied. If the gag reflex is absent, the airway should be supported. Oxygen, vasopressors and assisted ventilation may be necessary for central nervous system, respiratory and cardiovascular depression. Finally, hemodialysis can be considered since phenytoin is not completely bound to plasma proteins.

## **DOSAGE AND ADMINISTRATION**

Dosage should be individualized to provide maximum benefit. In some cases, serum blood level determinations may be necessary for optimal dosage adjustments — the clinically effective serum level is usually 10-20 mcg/mL.

Adult Dose: Patients who have received no previous treatment may be started on one 100 mg Dilantin Capsule three times daily and the dose then adjusted to suit individual requirements.

**Pediatric Dose:** Initially, 5 mg/kg/day in two or three equally divided doses, with subsequent dosage individualized to a maximum of 300 mg daily. A recommended daily maintenance dosage is usually 4 to 8 mg/kg. Children over 6 years old may require the minimum adult dose (300 mg/day). Pediatric dosage forms available include a 30 mg Capsule, a 50 mg palatably flavoured Infatab, or an oral suspension form containing 30 or 125 mg of Dilantin in each 5 mL.

Alternative Dose: Once-a-day dosage for adults with 300 mg of Dilantin may be considered if seizure control is established with divided doses of three 100 mg Capsules daily.

### **HOW SUPPLIED**

Dilantin 100 mg Capsules; in bottles of 100 & 1000.

Complete prescribing information available upon request.

Dilantin. Start with it. Stay with it.

# HOLD IT!

For the treatment of Parkinson Syndrome – "levodopa, combined with a decarboxylase inhibitor, remains the best treatment for most patients."1

In most Parkinsonian patients 'Prolopa':

□ improves motor movement rapidly<sup>2</sup>

achieves high serum levels quickly<sup>2</sup>
 minimizes common side effects like nausea

and vomiting
 all three 'Prolopa' dose forms contain the established 4:1 ratio

The use of the 4:1 levodopa/decarboxylase inhibitor combination has been shown to reduce significantly the incidence of side effects attributed to the 10:1 ratio3,4,5



Helps return the simple pleasures of living.

ROCHE

# Productive Antispastic





# Without Therapy.

## Information for Authors

The Canadian Journal of Neurological Sciences publishes original articles in the clinical and basic neurosciences. Manuscripts are considered for publication with the understanding that, except for identified review articles, they have not been published elsewhere except in abstract form and are not under simultaneous consideration by another publication. Manuscripts should be submitted to:

The Editor

Canadian Journal of Neurological Sciences

Faculty of Medicine,

University of Calgary

3330 Hospital Drive N.W.

Calgary, Alberta T2N 4N1

Manuscripts and all illustrations should be submitted in triplicate. Papers will be accepted in English or French. All papers should be accompanied by an abstract or a résumé of approximately 150 words on a separate page, preferably in both languages, although the Journal will provide the translation if requested. All manuscripts should be double spaced throughout, including references and legends for illustrations. Margins of at least 25 mm should be left on all sides.

For detailed instructions regarding style and layout, authors should refer to "Uniform requirements for manuscripts submitted to biomedical journals". Copies of this document may be obtained by writing to the Journal office, but the main points will be summarized here. Articles should be subdivided under conventional headings of "introduction", "methods and materials", "results" and "discussion" but other headings and subheadings will be considered if more suitable for a particular manuscript. A title page should identify the title of the article, authors, name of institution(s) from which the work originated, and the address and telephone number of the author to whom communications should be addressed. Pages of text should be numbered consecutively. Acknowledgements, including recognition of financial support, should be typed on a separate page at the end of the text.

**References** are to be numbered in the order of citation in the text. Those cited only in tables or in legends for illustrations are numbered in accordance with a sequence established by the first identification in the text of a particular table or illustration. Titles of journals should be abbreviated according to the style used in Index Medicus. References should be complete including the names of the first three authors followed by "et al"

# With Overse dation.

if there are more than three authors, full title, year of publication, volume number, and inclusive pagination for journal articles. Book or chapter references should also include the place of publication and name of the publisher. Examples of correct forms of references follow:

Journals

Poirier LJ, Filion M, Larochelle L, et al. Physiopathology of experimental parkinsonism in the monkey. Can J Neurol Sci 1975; 2: 255-263 Chapter in a book

McGeer PL, McGeer EG. Amino acid neurotransmitters. In: Siegel GJ, Albers RW, Agranoff BW, Katzman R, eds. Basic Neurochemistry. Boston: Little, Brown & Co, 1981: 233-254

**Illustrations** should be high quality glossy black-and-white photographic prints, preferably 127 x 173 mm (5 x 7"). Original artwork and radiographs should not be submitted. The additional cost of colour illustration must be borne by the author; quotations are available upon request from the Journal office. All figures should be identified on the back with the author's name and figure number. Letters and arrows applied to the figures to identify particular findings should be professional appliques suitable for publication. Photomicrographs should include a calibration bar with the scale indicated on the figure or in the legend. Legends for illustrations should be typed on a separate page from the illustrations themselves.

**Tables** should each be on a separate page and be identified with the title or heading. Particular care should be taken in the preparation of tables to ensure that the data are presented in the most clear and precise format. Each column should have a short or abbreviated heading. Place explanatory matter in footnotes, not in the heading. Do not submit tables as photographs.

The SI system (système international d'unités) should be used in reporting all laboratory data, even if originally reported in another system. Temperatures are reported in degrees Celsius. Other measurements should be reported in the metric system. English language text may use either British or American spelling, but should be consistent throughout.

**Review articles** on selected topics also are published by the Journal. These are usually invited, but unsolicited reviews will be considered. It is suggested that authors intending to submit reviews contact the Editor in advance.

Letters to the Editor are welcome. These should be limited to two double-spaced pages and may include one illustration and a maximum of four references.

# Therapy Is a Fine Art.

Successful rehabilitation requires both spinal spasticity control and alertness. And that's why Lioresal® stands out. Lioresal can control painful flexor spasms, but unlike diazepam, oversedation is rarely a problem<sup>(1,2,3)</sup>. And it effectively stops most flexor spasms overnight, so patients can sleep naturally. Now there's two strengths: Lioresal 10mg to initiate therapy and Lioresal D.S. 20mg for maintenance. Considering that Lioresal has an excellent long-term safety profile, it

may be your most effective choice for long-term control of spinal spasticity.

> Lioresal 10 mg (initiation therapy) Lioresal D.S. 20 mg (maintenance therapy)

(baclofen)

With Lioresal.

For brief prescribing information see page xv

## **Information aux Auteurs**

Le Journal Canadien des Sciences Neurologiques publie des articles originaux dans les sciences neurologiques, cliniques et fondamentales. Les manuscrits ne sont considérés pour publication qu'à la condition expresse, à l'exception des articles de revue clairement identifiés comme tel, qu'ils n'aient pas été publiés ailleurs, sauf sous forme de résumé et qu'ils ne soient pas sous considération simultanée par un autre journal. Les manuscrits doivent être soumis à:

L'Editeur

Journal Canadien des Sciences Neurologiques,

Faculté de Médecine,

Université de Calgary,

3330 Hospital Drive, N.W.,

Calgary, Alberta T2N 4N1

Les manuscrits et toutes les illustrations doivent être soumis en triplicata. Les articles seront acceptés en français ou en anglais. Tous les articles doivent être accompagnés d'un résumé d'environ 150 mots, sur page séparée, préférablement dans les deux langues, quoique le Journal puisse fournir cette traduction sur requête. Les manuscrits doivent être dactylographiés complètement à double interligne y compris les références et les légendes pour illustrations. Des marges d'au moins 25 mm doivent être laissées de tous les côtés.

Pour les conseils plus détaillés sur le style et la présentation du texte, les auteurs doivent se référer au texte intitulé "Règlements uniformes pour les manuscrits soumis aux journaux biomédicaux". On peut obtenir une copie de ce document en écrivant au bureau du Journal, mais en voici les principaux points: Les articles doivent être présentés selon le plan habituel: "Introduction", "Matériel et méthodes", "Résultats" et "Discussion", mais il est possible d'employer d'autres titres ou sous-titres si nécessaire pour un manuscrit en particulier. Sur une page titre séparée on doit identifier le titre de l'article, les auteurs, les institutions d'où origine le travail, ainsi que l'adresse et le numéro de téléphone de l'auteur à qui devront être adressées les communications. Les remerciements, incluant ceux pour l'appui financier, doivent être dactylographiés sur page séparée à la fin du texte. Les références doivent être numérotées dans l'ordre où elles sont citées dans le texte. Celles qui sont citées seulement dans les tableaux ou légendes d'illustrations sont numérotées selon la séguence établie par la première identification dans le texte de ces tableaux ou illustrations particulières. Les titres des Journaux doivent être abrégés selon le style utilisé dans Index Medicus. Les références doivent être complètes, incluant le nom des trois premiers auteurs suivis de "et al", s'il y a plus de trois auteurs, le titre complet, l'année de publication, le

numéro du volume et les premières et dernières pages de l'article. Les références aux livres et chapitres de livres doivent aussi inclure le lieu de la publication et le nom de la maison d'édition. Les exemples corrects suivants peuvent être utilisés:

Journaux

Poirier LJ, Filion M, Larochelle L, et al. Physiopathology of experimental parkinsonism in the monkey. Can J Neurol Sci 1975; 2: 255-263 **Chapitre de livre** 

McGeer PL, McGeer EG, Amino acid neurotransmitters. In: Siegel GJ, Albers RW, Agranoff BW, Katzman R, eds. Basic Neurochemistry. Boston: Little, Brown & Co, 1981: 233-254

Les **illustrations** doivent être sur papier brillant de haute qualité et imprimés en blanc et noir, préférablement 127 x 173 mm (5 x 7"). Les illustrations et photographies originales ne doivent pas être soumises. Le coût supplémentaire des illustrations en couleur revient entièrement à l'auteur; les coûts détaillés peuvent être obtenus directement au bureau du Journal. Il faut identifier toutes illustrations en inscrivant au dos le nom de l'auteur et le numéro. Toutes lettres ou flèches appliquées aux illustrations pour identifier un aspect particulier doivent être de qualité professionnelle. Les photomicrographies doivent inclure une barre de calibration dont l'échelle est mentionée dans la légende. Les légendes des illustrations doivent être dactylographiées sur une page séparée de celles-ci.

Les **tableaux** doivent être sur des pages séparées et être identifiés avec titre. On doit prendre un soin particulier dans la préparation de ces tableaux afin d'assurer que les données soient présentées avec le format le plus clair et le plus précis possible. Chaque colonne doit avoir un court titre. Les explications doivent être placées en dessous du tableau et non en sous-titre. Un tableau ne doit pas être soumis sous forme de photographie.

On doit employer le système international d'unités (SI) pour toutes données de laboratoire, même si celles-ci sont originellement présentées dans un autre système. Les températures doivent être citées en degrés Celcius. Les autres données doivent utiliser le système métrique. Les textes en anglais peuvent utiliser l'orthographe anglais ou américain, mais cet usage doit être constant.

Le Journal publie également des **articles de revue** sur des sujets sélectionnées. Ces articles sont généralement sur invitation, mais, à l'occasion, une revue non sollicitée peut être acceptée. Il serait préférable que les auteurs ayant l'intention de soumettre une telle revue contactent d'abord l'Éditeur.

Nous accueillons les **lettres à l'Editeur**. Celles-ci doivent se limiter à deux pages, double interligne et peuvent contenir une seule illustration et ne citer qu'un maximum de quatre références.

# FOR THE HEAD PAIN PUZZLE...

# FIORINAL

# Two stat for TENSION headache



Complete headache therapy Sandoz Canada Inc., Dorval, Quebec H9R 4P5 https://doi.org/10.1017/S0317167100035939 Published online by Cambridge University Press (xii)

Fiorinal contains: ASA/caffeine/butalbital Full prescribing information available on request.

() TM