Women with autistic-spectrum disorder: magnetic resonance imaging study of brain anatomy

MICHAEL C. CRAIG, SHAHID H. ZAMAN, EILEEN M. DALY,
WILLIAM J. CUTTER, DENE M. W. ROBERTSON, BRIAN HALLAHAN,
FIONA TOAL, SUZIE REED, ANITA AMBIKAPATHY, MICK BRAMMER,
CLODAGH M. MURPHY and DECLAN G. M. MURPHY

Background Our understanding of anatomical differences in people with autistic-spectrum disorder, is based on mixed-gender or male samples.

Aims To study regional grey-matter and white-matter differences in the brains of women with autistic-spectrum disorder.

Method We compared the brain anatomy of 14 adult women with autistic-spectrum disorder with 19 controls using volumetric magnetic resonance imaging and voxel-based morphometry.

Results Women with autistic-spectrum disorder had a smaller density bilaterally of grey matter in the fronto-temporal cortices and limbic system, and of white matter in the temporal lobes (anterior) and pons. In contrast, they had a larger white-matter density bilaterally in regions of the association and projection fibres of the frontal, parietal, posterior temporal and occipital lobes, in the commissural fibres of the corpus callosum (splenium) and cerebellum (anterior lobe). Further, we found a negative relationship between reduced grey-matter density in right limbic regions and social communication ability.

Conclusions Women with autistic-spectrum disorder have significant differences in brain anatomy from controls, in brain regions previously reported as abnormal in adult men with the disorder. Some anatomical differences may be related to clinical symptoms.

Declaration of interest None.

The prevalence of autistic-spectrum disorder in the UK has recently been estimated to be approximately 1%, and is 3–4 times higher in males than in females (Baird *et al*, 2006). However, despite the relatively high prevalence and heritability of this disorder, its pathophysiology remains incompletely defined. Recent studies have helped define the neuroanatomical and functional abnormalities underlying the condition (reviewed by Toal *et al*, 2005); however, these data have been acquired in male-only (or predominantly male) samples, and at different ages. To date there has been no study of regional differences in grey and white matter in female-only samples, or in adult women (when brain development is complete). Hence the biological associates of autistic-spectrum disorder in adult women are largely unknown. It has been reported that the behavioural phenotype of females with the disorder is different from that of males (Lord *et al*, 1982; McLennan *et al*, 1993; Gillberg & Coleman, 2000). Also, there are gender differences in postnatal brain development and ageing (Murphy *et al*, 1996; Giedd *et al*, 1997; Gur *et al*, 2002). It is therefore possible that the neuropathology of autistic-spectrum disorder in females is different from that reported in males.

Brain anatomy *in vivo* can be measured using magnetic resonance imaging (MRI) and a variety of analytical approaches, including hand tracing methods and voxel-based morphometry (VBM). Hand tracing allows measurement of relatively large regional bulk volumes (i.e. with no differentiation of grey and white matter), whereas the latter technique allows analysis of subtle regional differences in grey and white matter. We therefore used MRI and VBM to investigate the brain anatomy of women with autistic-spectrum disorder.

METHOD

The sample consisted of participants in a clinical research programme enabled by the Medical Research Council UK Autism Imaging Multicentre Study (AIMS) network, and the study was jointly conducted by South London and Maudsley National Health Service (NHS) Foundation Trust and the Institute of Psychiatry, London. We included 19 women in a control group (mean age 35.0 years, s.d.=14.0) and 14 women with an autistic-spectrum disorder: 10 with Asperger syndrome and 4 with autism (mean age 37.9 years s.d.=11.4). Participants were diagnosed using the ICD–10 clinical research criteria (World Health Organization, 1992). This was achieved by consensus between two clinicians, experienced in diagnosis of autistic-spectrum disorders, and a nurse, all trained in the use of the autism diagnostic measures used in the study. The diagnosis was based on clinical interviews, collateral information from family members and review of other information available, such as school reports. In addition, we were able to use the Autism Diagnostic Interview – Revised (ADI–R; Lord *et al*, 1994) to assess 7 individuals whose parental informants were willing and available and the Autism Diagnostic Observation Schedule (ADOS; Lord *et al*, 1989) to assess a further 5 participants who were willing to undertake further interviewing. Thus, we confirmed clinical research criteria in all participants using ICD–10, and in 12 of the 14 individuals with the ADI–R or ADOS. All assessments were masked to MRI data.

All participants underwent a structured clinical examination and routine clinical blood tests to exclude biochemical, haematological or chromosomal abnormalities. Individuals were excluded if they had a history of major psychiatric disorder (e.g. psychosis), head injury, toxic exposure, diabetes, abnormalities in routine blood tests, drug or alcohol misuse, clinical abnormality on routine MRI, or a medical or genetic disorder associated with autistic symptoms (e.g. epilepsy, tuberous sclerosis or fragile X syndrome). All participants gave informed consent and/or assent (as approved by the Institute of Psychiatry and the South London and Maudsley NHS Trust research ethics committee). None was taking medication at the time of testing.

Neuropsychological testing

Overall intellectual ability (IQ) was determined using an abbreviated Wechsler Adult Intelligence Scale (WAIS–R; Canavan & Beckmann, 1993).

Image acquisition

All MRI data were obtained using a GE Signa 1.5 T neuro-optimised magnetic resonance system (General Electric, Milwaukee, USA). Whole-head coronal three-dimensional spoiled gradient recalled (3D-SPGR) images (repetition time=13.8 ms, echo time=2.8 ms, 256×192 acquisition matrix, 124 slices, thickness 1.5 mm) were obtained from all participants.

VBM pre-processing

Voxel-based morphometry pre-processing was performed on the 3D-SPGR data using Statistical Parametric Mapping software (SPM; Wellcome Department of Imaging Neurosciences, University College London, UK). The image processing steps have been described in detail elsewhere (Abell et al, 1999; Good et al, 2001).

The segmentation algorithm implemented in SPM2 incorporates a priori knowledge of the likely spatial distribution of tissue types in the brain through use of prior probability tissue maps derived from a large number of individuals. To ensure the most accurate segmentation possible, we created study-specific customised prior probability maps based on all 33 participants. The pre-processing stages were as follows:

(a) scans were segmented into probabilistic maps of grey and white matter and cerebrospinal fluid using a modified mixture model clustering algorithm;

(b) the segmented grey matter map was mapped to a grey matter template and the derived warping parameters were applied to the original T_1-weighted image in order to map it into standard space (this procedure prevents skull and other non-brain voxels from contributing to the registration, while avoiding the need for explicit skull-stripping);

(c) the registered image was then resegmented, which is necessary as the a priori knowledge incorporated into the SPM2 segmentation algorithm means that it works optimally on images in standard space. The segmented maps were then corrected for volume changes introduced during the registration and smoothed using a Gaussian filter of 5 mm full width at half-maximum. Total grey and white matter densities were calculated from the segmented maps in native space.

VBM analysis

For the VBM analyses, between-group differences in grey- and white-matter density were calculated by fitting an analysis of covariance (ANCOVA) model at each intracerebral voxel in standard space, covarying for total grey-matter (or white-matter) density. Structural brain changes are likely to extend over a number of contiguous voxels and therefore test statistics incorporating spatial information, such as three-dimensional cluster mass (the sum of suprathreshold voxel statistics), are generally more powerful than other possible test statistics which are informed only by data at a single voxel. Therefore, our approach was to provisionally set a relatively lenient P value ($P \leqslant 0.05$) to detect voxels putatively demonstrating differences between groups. We then searched for spatial clusters of such voxels. At the cluster level, rather than set a single a priori P value below which we would regard findings as significant, we calculated for a range of P values the number of clusters that would be expected by chance alone. We then set the statistical threshold for cluster significance by data-driven permeation testing. This was done such that the expected number of false positive clusters is less than 1, and we quoted the P value at which this occurs (Bullmore et al, 1999; Sigmundsson et al, 2001).

Post hoc analysis of behavioural scores

Finally, we carried out a preliminary (post hoc) analysis to determine if differences in brain density were associated with behavioural abnormality within people with autistic-spectrum disorder. To do this, we related (using Pearson product-moment correlation coefficients) severity of clinical symptoms within people with the disorder as measured by the ADI–R to the density of brain regions, which differed significantly from controls.

RESULTS

The characteristics of the sample are given in Table 1. There was no significant difference between women with autistic-spectrum disorder and controls in age, IQ or total brain grey- and white-matter density (in native space generated by SPM2).

Voxel-based morphometry

The three-dimensional cluster maps of the between-group differences in grey- and white-matter volume were large and extended into several regions.

Grey matter

All grey-matter differences between the autistic-spectrum disorder group and the control group were significant at $P \leqslant 0.002$, the value at which less than 1 false positive cluster was expected by chance alone (Table 2). Women with the disorder had a significantly smaller grey-matter density than controls bilaterally in the temporal lobes (including parahippocampal gyrus), orbito-frontal cortex (medial and lateral) and the basal ganglia (lentiform nucleus and caudate nucleus), in the right medial occipital (left cuneus) lobe, and in the left frontal (right anterior cingulate) lobe (Fig. DS1 in the data suplement to the online version of this paper).

White matter

All white-matter differences between the groups were significant at $P \leqslant 0.01$, the value at which less than 1 false positive cluster was expected by chance alone (see Table 2). Women with the disorder had a significantly smaller white-matter density bilaterally in the anterior temporal lobes and brain-stem (pons). In contrast, they had a significantly increased white-matter density bilaterally in the association and projection fibres of the frontal, parietal, posterior temporal and occipital lobes, in the commissural fibres of the corpus callosum (splenium) and cerebellum (anterior lobe) (Fig. DS2).

VBM analysis of correlations with ADI score

There was a negative correlation ($r=-0.767$, $n=7$, $P=0.04$) between reduced grey matter in the right limbic regions (including anterior and posterior cingulate, parahippocampal gyrus and uncus) and qualitative abnormalities in reciprocal social interaction (Fig. 1).

DISCUSSION.

Our main study findings were that women with autistic-spectrum disorder have a significantly reduced density bilaterally of grey matter within the fronto-temporal cortices and limbic system, and of white matter in the anterior temporal lobes. In contrast, they have increased white matter bilaterally in the fronto-parietal, posterior temporal

Table I Sample characteristics and volumes of grey and white matter

	ASD (*n*=14) Mean (s.d.)	Controls (*n*=19) Mean (s.d.)	*P*
Age, years	37.9 (11.4)	35.0 (14.0)	0.52
FSIQ	103.4 (17.0)	111.2 (14.5)	0.17
VIQ	100.0 (20.3)	108.0 (13.7)	0.19
PIQ	105.1 (16.6)	113.8 (12.8)	0.10
Grey matter, ml	607.4 (51.2)	627.5 (37.2)	0.21
White matter, ml	368.1 (34.2)	364.3 (25.3)	0.72

ASD, autistic-spectrum disorder; FSIQ, full-scale IQ; PIQ, performance IQ; VIQ, verbal IQ.

lobes and the cerebellum. Our findings are broadly consistent with prior studies of men of normal IQ with autistic-spectrum disorder reported by our group and others (Abell *et al*, 1999; McAlonan *et al*, 2002). For example, we previously reported that men have reduced grey matter in the occipital and temporal cortices and the cingulate region, and white-matter deficits in the brain-stem and temporal lobe. This suggests that similar brain regions are affected in both genders, despite the higher prevalence of autistic-spectrum disorders in

Table 2 Clusters of significantly decreased and increased grey-matter (*P*=0.004) and white-matter (*P*=0.01) volume in women with autistic-spectrum disorder compared with controls

	Cluster centroid (and other regions included in cluster)	Brodmann area of centroid (and other BAs included in cluster)	*x*	*y*	*z*	Voxels *n*
Grey matter						
Decreases						
L. occipital lobe	Cuneus (lingual gyrus, precuneus, extending to right occipital lobe)	31 (18,31)	1	−66	7	462
L. temporal lobe	Inferior temporal gyrus (middle temporal/ fusiform gyri posterior cingulate, parahippocampal gyrus, uncus)	37 (18, 20, 28, 30, 31, amygdala, hippocampus)	59	−47	−9	880
L. temporal lobe	Superior temporal gyrus (transverse temporal gyrus extending to inferior frontal/subcallosal gyri, caudate, claustrum, lentiform nucleus)	38 (18, 22, 28, 30, 34, 42, 47)	34	0	−16	2314
R. temporal lobe	Middle temporal gyrus (transverse/inferior/superior temporal/fusiform gyri and subgyral extending to middle/ superior frontal and subcallosal gyri, and lentiform nucleus)	21(10, 11, 20, 34, 38, 42)	44	−5	−16	3097
R. limbic lobe	Anterior cingulate (posterior cingulate, parahippocampal gyrus, uncus)	32 (30, 38, amygdyla)	8	43	4	341
White matter						
Decreases						
L. temporal lobe	Superior temporal gyrus		46	−17	−10	232
R. temporal lobe	Middle temporal gyrus (inferior temporal gyrus)		43	−13	−21	340
R. brain-stem	Medulla (extending into left pons)		2	−20	−35	296
Increases						
L. frontal lobe	Precentral/subgryral frontal gyri, subgyral temporal, anterior / posterior cingulate, parahippocampus, inferior/ postcentral parietal gyri, cuneus, anterior lobe cerebellum		24	−23	24	5509
L. temporal lobe	Middle temporal gyrus		28	−60	22	200
R. frontal lobe	Medial frontal, middle/superior temporal/parahippocampal/ cingulate gyri and precuneus		28	−16	30	6137
R. temporal lobe	Middle temporal gyrus		27	−63	22	220
R. cerebellum	Anterior lobe		27	−29	41	2180

BA, Brodmann area; L, left; R, right.

males. Furthermore, these brain regions are implicated in some of the higher cognitive functions reported as abnormal in people with this disorder (e.g. social cognition, language, motor control and 'theory of mind').

Our preliminary finding was that in women with autistic-spectrum disorder reduced grey-matter density in limbic regions is correlated with abnormal social behaviour. It is possible that this finding is attributable to a type 1 error as we carried out multiple comparisons; however, it is tentatively supported by reports of social and emotional deficits in (macaque) monkeys following lesions of the anterior cingulate (Bachevalier & Merjanian, 1994; Rudebeck et al, 2006), and social cognitive deficits in humans following damage to the limbic system (Stone et al, 2002); further and larger studies are required to examine this issue.

However, there are some differences between our findings and previous neuroanatomical imaging studies of adult males with autistic-spectrum disorder (Abell et al, 1999; McAlonan et al, 2002). For example, in this study we found that women with this disorder have no difference in density of cerebellar grey matter, but they have excess white matter. Prior studies of men have reported both excess (Abell et al, 1999) and reduced (McAlonan et al, 2002) grey matter, but no difference in white matter. Cerebellar pathology has been reported in many post-mortem case studies across a variety of ages and IQ scores (21 out of 29 studies have reported reduced Purkinje cells; Palmen et al, 2004)
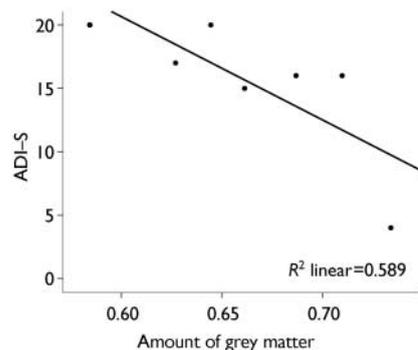

Fig. 1 Negative correlation between the amount of grey matter in the right limbic region, including the right anterior cingulate (centroid) extending into the posterior cingulate, parahippocampal gyrus and uncus, and abnormal reciprocal social interaction measured on the Autism Diagnostic Interview (ADI–S); $r = -0.767$, $n = 7$, $P = 0.04$.

and cerebellar hypoplasia has been found by some structural imaging studies (Ciesielski et al, 1997; Levitt et al, 1999; Carper & Courchesne, 2000; Courchesne et al, 2001). Thus the cerebellum is most probably abnormal in both men and women with autistic-spectrum disorder – but it is unclear if the neuropathology is similar in both genders.

In the light of our finding that women with autistic-spectrum disorders have abnormalities in brain anatomy that are broadly similar to those previously reported in men, the reasons for the gender difference in the prevalence of this disorder remain unclear. It has been suggested that there is a relative failure to diagnose these disorders in females because of differences in clinical presentation. For example (as noted above), it has been reported that females with the disorder have a different behavioural phenotype to males, with a lower frequency of comorbid challenging behaviours (McLennan et al, 1993) and fewer abnormal special interests (Gillberg & Coleman, 2000); they are less likely to exhibit stereotypic behaviour during play (Lord et al, 1982) and have better superficial social skills and language (Gillberg & Coleman, 2000). Alternatively, it might be that the increased prevalence of autistic-spectrum disorder reported in males (and gender differences in clinical presentation) is due to significant differences in biological vulnerability. Thus the underlying genetic susceptibility for the condition may be similar in both genders, but there may be a lower 'threshold' to developing autism in males. If so, the putative increased vulnerability of the male brain is probably due to a number of complex (and interacting) factors, including genomic imprinting (Badcock & Crespi, 2006), hormonal milieu (Baron-Cohen et al, 2005) and gender differences in the normal maturational trajectory of the brain regions implicated in this disorder (Giedd et al, 1999; Gogtay et al, 2004). For example, the development of frontal and parietal grey matter peaks approximately 1 year earlier in adolescent girls than in boys, and the amygdala increases in density in healthy boys but not in girls.

A further biological explanation for gender differences in the prevalence of autistic-spectrum disorder builds on the concept that autism represents an 'extreme male brain' (Asperger, 1944) by applying empathising–systemising theory (Baron-Cohen, 2002); this theory suggests that the female brain is predominantly 'hard-wired' for empathy, and that the male brain is predominantly 'hard-wired' for understanding and building systems (systematising). It is therefore proposed that people with autism may have an 'extreme male brain' that is even stronger at systemising and weaker at empathising than the normal male brain, and that this is underpinned by a skew of the normal gender differences in neurodevelopment. This may be due to an 'extreme' variation in the typical gender differences observed in brain regions that modulate processes involved in empathy (e.g. the amygdala) and/or systematising. Further, it has been suggested that normal gender differences postulated by empathising–systemising theory might be primarily due to an increase in the ratio of local white-matter tracts (important for systemising) to longer-range, interhemispheric tracts (important for empathising) in males, and that this skewed balance in connectivity is further exaggerated in autism (Baron-Cohen et al, 2005).

The 'extreme male brain' theory implicitly suggests that the skew in normal gender differences (i.e. in the maturation of specific brain regions such as the amygdala and of the ratio of interconnective white-matter tracts) will need to be even more 'extreme' in females compared with males with this disorder. The design of the study reported here did not allow us to test this hypothesis directly. Nevertheless, our results do suggest that females with autistic-spectrum disorder have abnormalities in brain regions and systems associated with empathising – such the parietal cortex and limbic regions – which are consistent with the theory. However, further imaging studies are needed to examine directly the differences in the brain anatomy of men and women with this condition.

Our study was limited by a number of factors, including a relatively small sample size, a cross-sectional design and the application of multiple statistical comparisons (i.e. increased risk of type 1 error). However, we believe these limitations are unlikely to explain our results fully. In particular, type 1 errors are unlikely to account for our reported findings with the minimal-assumption, data-driven (permutation) methods we used. Studies of the assumptions of normal theory based methods have often raised issues about the validity of these assumptions (see, for example, Hayasaka & Nichols, 2003; Thirion et al, 2007). However, we used a two-stage

inferential procedure in which permutation testing at voxel and cluster levels was used to set the expected type 1 error rate at less than 1 per whole brain with minimal assumptions. In the light of the likely incidence of non-normality in brain imaging data (see Thirion *et al*, 2007), we believe that such a minimal-assumption, data-driven inferential procedure is the best approach to inference in MRI analysis.

In summary, our study suggests that adult women with autistic-spectrum disorder have significant differences from controls in brain anatomy, and these abnormalities are broadly similar to those observed in predominantly male populations with this disorder of similar age and IQ. Larger studies are needed to relate anatomy to behaviour and directly compare females and males with autism across the life span.

ACKNOWLEDGEMENTS

MICHAEL C. CRAIG, BSc, MRCOG, MRCPsych, SHAHID H. ZAMAN, MRCPsych, EILEEN M. DALY, BA, WILLIAM J. CUTTER, MRCPsych, DENE M.W. ROBERTSON, MRCPsych, BRIAN HALLAHAN, MRCPsych, FIONA TOAL, MSc, SUZIE REED, MSc, ANITA AMBIKAPATHY, MRCPsych, MICK BRAMMER, PhD, CLODAGH M. MURPHY, MRCPsych, DECLAN G. M. MURPHY, MD, FRCPsych, Section of Brain Maturation, Department of Psychological Medicine, Institute of Psychiatry, London, UK

Correspondence: Dr Michael Craig, PO Box 50, Institute of Psychiatry, De Crespigny Park, Denmark Hill, London SE5 8AF, UK. Tel: +44 (0)20 7848 0364; fax: +44 (0)20 7848 0650; email: m.craig@iop.kcl.ac.uk

(First received 12 December 2006, final revision 24 April 2007, accepted 18 May 2007)

REFERENCES

Abell, F., Krams, M., Ashburner, J., et al (1999) The neuroanatomy of autism: a voxel-based whole brain analysis of structural scans. *NeuroReport*, **10**, 1647–1651.

Asperger, H. (1944) Die 'Autistischen Psychopathen' im Kindesalter. *Archive fur Psychiatrie und Nervenkrankheiten*, **117**, 76–136 (reprinted in Frith, U. (1991) *Autism and Asperger's Syndrome*. Cambridge University Press).

Bachevalier, J. & Merjanian, P. M. (1994) The contribution of medial temporal lobe structures in infantile autism: a neurobehavioural study in primates. In *The Neurobiology of Autism* (eds M. L. Bauman & T. L. Kemper), pp. 146-169. Johns Hopkins Press.

Badcock, C. & Crespi, B. (2006) Imbalanced genomic imprinting in brain development: an evolutionary basis for the aetiology of autism. *Journal of Evolutionary Biology*, **19**, 1007–1032.

Baird, G., Simonoff, E., Pickles, A., et al (2006) Prevalence of disorders of the autism spectrum in a population cohort of children in South Thames: the Special Needs and Autism Project (SNAP). *Lancet*, **368**, 210–215.

Baron-Cohen, S. (2002) The extreme male brain theory of autism. *Trends in Cognitive Sciences*, **6**, 248–254.

Baron-Cohen, S., Knickmeyer, R. C. & Belmonte, M. K. (2005) Sex differences in the brain: implications for explaining autism. *Science*, **310**, 819–823.

Bullmore, E. T. S., Suckling, J., Overmeyer, S., et al (1999) Global, voxel and cluster tests, by theory and permutation, for a difference between two groups of structural MR images of the brain. *IEEE Transactions in Medical Imaging*, **18**, 32–42.

Canavan, A. G. & Beckmann, J. (1993) Deriving principal component IQ scores from the WAIS–R. *British Journal of Clinical Psychology*, **32**, 81–86.

Carper, R. A. & Courchesne, E. (2000) Inverse correlation between frontal lobe and cerebellum sizes in children with autism. *Brain*, **123**, 836–844.

Ciesielski, K. T., Harris, R. J., Hart, B. L., et al (1997) Cerebellar hypoplasia and frontal lobe cognitive deficits in disorders of early childhood. *Neuropsychologia*, **35**, 643–655.

Courchesne, E., Karns, C. M., Davis, H. R., et al (2001) Unusual brain growth patterns in early life in patients with autistic disorder: an MRI study. *Neurology*, **57**, 245–254.

Giedd, J. N., Castellanos, F. X., Rajapakse, J. C., et al (1997) Sexual dimorphism of the developing human brain. *Progress in Neuropsychopharmacology and Biological Psychiatry*, **21**, 1185–1201.

Giedd, J. N., Blumenthal, J., Jeffries, N. O., et al (1999) Brain development during childhood and adolescence: a longitudinal MRI study. *Nature Neuroscience*, **2**, 861–863.

Gillberg, C. & Coleman, M. (2000) *The Biology of the Autistic Syndromes* (3rd edn). Cambridge University Press.

Gogtay, N., Giedd, J. N., Lusk, L., et al (2004) Dynamic mapping of human cortical development during childhood through early adulthood. *Proceedings of the Nationall Academy of Sciences of the USA*, **101**, 8174–8179.

Good, C. D., Johnsrude, I. S., Ashburner, J., et al (2001) A voxel-based morphometric study of ageing in 465 normal adult human brains. *NeuroImage*, **14**, 21–36.

Gur, R. C., Gunning-Dixon, F. M., Turetsky, B. I., et al (2002) Brain region and sex differences in age association with brain volume: a quantitative MRI study of healthy young adults. *American Journal of Geriatric Psychiatry*, **10**, 72–80.

Hayasaka, S. & Nichols, T. E. (2003) Validating cluster size inference: random field and permutation methods. *NeuroImage*, **20**, 2343–2356.

Levitt, J. G., Blanton, R., Capetillo-Cunliffe, L., et al (1999) Cerebellar vermis lobules VIII–X in autism. *Progress in Neuropsychopharmacology and Biological Psychiatry*, **23**, 625–633.

Lord, C., Schopler, E. & Revicki, D. (1982) Sex differences in autism. *Journal of Autism and Developmental Disorders*, **12**, 317–330.

Lord, C., Rutter, M., Goode, S., et al (1989) Autism diagnostic observation schedule: a standardized observation of communicative and social behavior. *Journal of Autism and Developmental Disorders*, **19**, 185–212.

Lord, C., Rutter, M. & Le Couteur, A. (1994) Autism Diagnostic Interview–Revised: a revised version of a diagnostic interview for caregivers of individuals with possible pervasive developmental disorders. *Journal of Autism and Developmental Disorders*, **24**, 659–685.

McAlonan, G. M., Daly, E., Kumari, V., et al (2002) Brain anatomy and sensorimotor gating in Asperger's syndrome. *Brain*, **125**, 1594–1606.

McLennan, J. D., Lord, C. & Schopler, E. (1993) Sex differences in higher functioning people with autism. *Journal of Autism and Developmental Disorders*, **23**, 217–227.

Murphy, D. G., DeCarli, C., McIntosh, A. R., et al (1996) Sex differences in human brain morphometry and metabolism: an in vivo quantitative magnetic resonance imaging and positron emission tomography study on the effect of aging. *Archives of General Psychiatry*, **53**, 585–594.

Palmen, S. J. M. C., van Engeland, H., Hof, P. R., et al (2004) Neuropathological findings in autism. *Brain*, **127**, 2572–2583.

Rudebeck, P. H., Buckley, M. J., Walton, M. E., et al (2006) A role for the macaque anterior cingulate gyrus in social valuation. *Science*, **313**, 1310–1312.

Sigmundsson, T., Suckling, J., Maier, M., et al (2001) Structural abnormalities in frontal, temporal, and limbic regions and interconnecting white matter tracts in schizophrenic patients with prominent negative symptoms. *American Journal of Psychiatry*, **158**, 234–243.

Stone, V. E., Cosmides, L., Tooby, J., et al (2002) Selective impairment of reasoning about social exchange in a patient with bilateral limbic system damage. *Proceedings of the National Academy of Sciences of the USA*, **99**, 11531–11536.

Thirion, B., Pinel, P., Meriaux, S., et al (2007) Analysis of a large fMRI cohort: statistical and methodological issues for group analyses. *NeuroImage*, **35**, 105–120.

Toal, F., Murphy, D. G. M. & Murphy, K. C. (2005) Autistic-spectrum disorders: lessons from neuroimaging. *British Journal of Psychiatry*, **187**, 395–397.

World Health Organization (1992) *International Statistical Classification of Diseases and Related Health Problems (ICD–10)*. WHO.