# Laryngology & Otology

cambridge.org/jlo

#### **Main Article**

Dr A L Pendolino takes responsibility for the integrity of the content of the paper

**Cite this article:** Pendolino AL, Bandino F, Navaratnam A, Ross T, Qureishi A, Randhawa P, Andrews P. The role of large cavity sinus surgery in the management of chronic rhinosinusitis in non-steroidal antiinflammatory drug exacerbated respiratory disease: a single-centre experience and longterm outcomes. *J Laryngol Otol* 2023;**137**: 883–889. https://doi.org/10.1017/ S0022215122002468

Accepted: 14 November 2022 First published online: 29 November 2022

#### Key words:

Nasal Polyps; Asthma; Aspirin; Steroids; Nasal Cavity

#### **Corresponding author:**

A L Pendolino

Department of ENT, Royal National ENT & Eastman Dental Hospitals, 47–49 Huntley St, Bloomsbury, London WC1E 6DG, UK Email: alfonso.pendolino@nhs.net

© The Author(s), 2022. Published by Cambridge University Press on behalf of J.L.O. (1984) LIMITED. This is an Open Access article, distributed under the terms of the Creative Commons Attribution licence (http:// creativecommons.org/licenses/by/4.0/), which permits unrestricted re-use, distribution and reproduction, provided the original article is properly cited.

## The role of large cavity sinus surgery in the management of chronic rhinosinusitis in non-steroidal anti-inflammatory drug exacerbated respiratory disease: a single-centre experience and long-term outcomes

### A L Pendolino<sup>1,2</sup> (b), F Bandino<sup>1</sup>, A Navaratnam<sup>1</sup> (b), T Ross<sup>1</sup>, A Qureishi<sup>3</sup>,

#### P Randhawa<sup>1</sup> and P Andrews<sup>1,2</sup>

<sup>1</sup>Department of ENT, Royal National ENT & Eastman Dental Hospitals, London, <sup>2</sup>Ear Institute, University College London and <sup>3</sup>ENT Department, Oxford University Hospital, United Kingdom

#### Abstract

**Objective.** This study aimed to discuss the role of large cavity functional endoscopic sinus surgery in the management of chronic rhinosinusitis with nasal polyps in patients with non-steroidal anti-inflammatory drug exacerbated respiratory disease.

**Methods.** This was a retrospective review of patients undergoing large cavity functional endoscopic sinus surgery for non-steroidal anti-inflammatory drug exacerbated respiratory disease from January 2016 to March 2022. Population characteristics, pre- and post-operative number of functional endoscopic sinus surgical procedures, endoscopic polyp grade, Lund–Mackay score and nasal symptoms were recorded.

**Results.** Thirteen consecutive patients with a median age of 47 years were included. They all failed maximal medical treatment and/or conservative functional endoscopic sinus surgery and underwent large cavity sinus surgery followed by post-operative maximal medical therapy. All patients showed an improvement in nasal symptoms with improved Lund–Mackay scores post-operatively. The median length of follow up was 1.5 years.

**Conclusion.** Large cavity functional endoscopic sinus surgery seems to halt the progression of chronic rhinosinusitis with nasal polyps in non-steroidal anti-inflammatory drug exacerbated respiratory disease. In this case series, large cavity functional endoscopic sinus surgery combined with optimal post-operative medical treatment appeared to switch off chronic rhinosinusitis with nasal polyps in patients with non-steroidal anti-inflammatory drug exacerbated respiratory disease.

#### Introduction

Non-steroidal anti-inflammatory drug (NSAID) exacerbated respiratory disease, also referred to as Samter's triad or aspirin-exacerbated respiratory disease, is a chronic, eosinophilic, inflammatory disorder of the respiratory tract occurring in patients with chronic rhinosinusitis with nasal polyps, asthma and hypersensitivity to cyclooxygenase-1 inhibiting drugs. It is estimated that up to 40 per cent of asthmatic patients with nasal polyposis potentially have NSAID-exacerbated respiratory disease.<sup>1</sup> Despite some progress in the understanding of its pathophysiology, it remains a diagnostic and therapeutic challenge.<sup>2</sup> Diagnosis is mainly based on patient history, and aspirin provocation tests are only needed when the history is not clear.<sup>3</sup>

Patients with NSAID-exacerbated respiratory disease typically have more extensive sinonasal disease when compared with patients without NSAID-exacerbated respiratory disease, and their polyps are more recalcitrant to both medical and surgical treatments.<sup>4-6</sup> Current medical treatment of patients with chronic rhinosinusitis in NSAID-exacerbated respiratory disease does not differ significantly from that of other chronic rhinosinusitis patients with nasal polyps and mainly consists of nasal corticosteroids, preferably in drop form, and nasal douches. Additional options include leukotriene receptor antagonists,<sup>7</sup> the use of aspirin treatment after aspirin desensitisation, longer (tapering) treatment with oral corticosteroids, and long-term antibiotic and/or biological treatments when indicated.<sup>3</sup>

Functional endoscopic sinus surgery (FESS) is key in the management of chronic rhinosinusitis with nasal polyps in NSAID-exacerbated respiratory disease and is primarily aimed at reducing tissue load and optimising local medical treatment. However, recurrence of nasal polyps after surgery is more frequent in NSAID-exacerbated respiratory disease than in patients with chronic rhinosinusitis with nasal polyps without NSAID-exacerbated respiratory disease.<sup>2,8</sup> Failure rates of standard FESS in these patients are reported to be as high as 90 per cent at 5 years, and rates of revision surgery range from 38 to 89 per cent at 10 years.<sup>4,9</sup> Furthermore, patients with NSAID-exacerbated respiratory disease undergo twice as many sinus surgical procedures over the course of their disease, and they are usually younger at the time of their first surgery.<sup>10</sup>

Guidelines have not been published on how best to manage recalcitrant nasal polyps in NSAID-exacerbated respiratory disease. It has been reported that patients with NSAID-exacerbated respiratory disease receiving more extensive FESS do better than those undergoing more conservative sinus surgery, with a reduction in disease recurrence, a reduced need for revision surgery and improved quality of life (QoL) scores.<sup>10–13</sup> However, there is no consensus among surgeons on the optimal FESS extension (i.e. limited FESS *vs* large cavity FESS with or without Draf IIa, IIb or III) in order to reduce the risk of polyp recurrence to a minimum. Similarly, there is still debate over which are the best medical treatments to adopt post-operatively.

We present our case series of 13 patients with NSAID-exacerbated respiratory disease who were successfully treated with large cavity FESS and maximal post-operative medical therapy. Based on the latest evidence available and on our personal experience, we aim to suggest a flow chart to adopt in patients with NSAID-exacerbated respiratory disease presenting with difficult-to-treat chronic rhinosinusitis with nasal polyps.

#### **Materials and methods**

A retrospective review of patients undergoing large cavity FESS (i.e. complete uncinectomy, wide middle meatal antrostomy, complete ethmoidectomy, wide sphenoidotomy and Draf IIb or III) for NSAID-exacerbated respiratory disease from January 2016 to March 2022 at the Royal National ENT Hospital (London, UK) was performed.

All patients were seen by a multidisciplinary team composed of a rhinology or allergy specialist and an ENT surgeon. The diagnosis of NSAID-exacerbated respiratory disease was confirmed by the presence of a diagnosis of asthma according to Global Initiative for Asthma guidelines,<sup>14</sup> the observed presence of nasal polyposis and a history of aspirin intolerance with a typical reaction to cyclooxygenase-1 medications.<sup>15</sup>

Population data including age, sex, co-morbidities, home medications, interval between diagnosis of NSAIDexacerbated respiratory disease and large cavity FESS, interval between first visit at our hospital and large cavity FESS, and interval between previous FESS and length of follow up were collected. In addition, pre- and post-operative number of FESS, endoscopic polyp grade, Lund–Mackay score and nasal symptoms were recorded.

Before considering surgical management, each patient had unsuccessfully undertaken a minimum three-month trial of maximal medical treatment, including intra-nasal topical corticosteroids, nasal douches with normal saline, a short course of oral steroids, a trial with Montelukast and a course of longterm oral antibiotics.

The study was conducted in accordance with the 1996 Helsinki Declaration and approved by the research ethic committee (reference: 06/Q0301/6). All investigations and treatments were carried out in line with accepted clinical practice. Quantitative variables were summarised using median and interquartile range (25–75), whereas qualitative variables were described using frequency and percentage.

#### Surgical technique

All patients underwent large cavity FESS under general anaesthesia with image guidance assistance. This surgery entailed a combination of a complete uncinectomy, wide middle meatal antrostomy, complete ethmoidectomy, wide bilateral sphenoidotomy, and a Draf IIb or III frontal sinus surgery. Draf III was performed by joining the Draf IIb bilaterally, thus removing the frontal sinus floor anterior to the olfactory cleft and the intersinus septum. The middle turbinate was resected very gently from an anterior to posterior direction, along its origin at the skull base. A diamond burr drill was used to reduce the frontal beak and the frontal intersinus septum or septa, if more than one was present.<sup>16</sup> Finally, the nose was packed with absorbable packs soaked in betamethasone 0.1 per cent drops to reduce scarring and post-operative oedema.

#### Results

#### Population

Thirteen consecutive patients (six female and seven male) undergoing large cavity FESS for NSAID-exacerbated respiratory disease with a median age of 47 years were included. All patients had a known diagnosis of NSAID-exacerbated respiratory disease and were referred to our tertiary referral centre for further management. Nine patients complained mainly of nasal blockage, four of sinus headache, five of postnasal drip and two of anterior nasal discharge. All but one patient had an absent sense of smell. All patients had undergone previous FESS for their chronic rhinosinusitis with nasal polyps, which failed to obtain optimal control of the disease. They were all under medical treatment with nasal steroids and douching for their chronic rhinosinusitis with nasal polyps and on regular inhalers for asthma treatment. Three patients had allergic rhinitis and were on oral antihistamines, and seven patients had benefitted from Montelukast and were continuing to take it daily. Clinical and demographic data are summarised in Tables 1 and 2.

#### Pre-operative assessment

All patients received a pre-operative assessment, which consisted of an endoscopic evaluation and a computed tomography (CT) scan of the sinuses. Nasal polyps were graded endoscopically according to the Meltzer Clinical Scoring System (0 = no polyps, 1 = polyps confined to the middle meatus, 2 = multiple polyps occupying the middle meatus, 3 = polyps extending beyond middle meatus, 4 = polyps completely obstructing the nasal cavity),<sup>17</sup> and radiological staging of chronic rhinosinusitis with nasal polyps was obtained by calculating the Lund–Mackay score.<sup>18</sup> Median polyp grade was 3, and the median Lund–Mackay score was 21, demonstrating an advanced stage of chronic rhinosinusitis with nasal polyps (Table 2).

#### Post-operative course

There were no acute complications. Histology of the specimens showed allergic-type inflammatory polyps in three cases and inflammatory polyps only in the remaining cases. Post-operatively, all patients received a long-term macrolide treatment (clarithromycin 500 mg twice a day for 2 weeks, then clarithromycin 250 mg daily for 10 weeks) and a short course of oral corticosteroid (prednisolone 40 mg daily for

Table 1. Demographic and clinical data

Parameter	Patients*
Age (median (IQR, 25–75); years)	47.0 (43.0–53.0)
Sex (n (%))	
– Female	6 (46.2)
– Male	7 (53.8)
Co-morbidity (n (%))	
– Allergic rhinitis	3 (23.1)
– Hypertension	1 (7.7)
– Diabetes (type 2)	1 (7.7)
- Rheumatoid arthritis	1 (7.7)
– Eczema	1 (7.7)
– Osteoporosis	1 (7.7)
– Glaucoma (borderline)	1 (7.7)
– None <sup>†</sup>	7 (53.8)
Home medications (n (%))	
– Nasal steroid drops	10 (76.9)
– Nasal steroid spray	3 (23.1)
- Nasal douche with saline	13 (100)
- Steroid + long-acting ß2-agonist inhaler	6 (46.2)
– Steroid inhaler	7 (53.8)
- Short-acting ß2-agonist inhaler (as needed)	13 (100)
– Tiotropium bromide inhaler	1 (7.7)
– Montelukast	7 (53.8)
– Oral anti-histamines	3 (23.1)
– Others	3 (23.1)
Previous FESS (median (IQR, 25–75); n)	2.0 (1.0-4.0)
Interval between diagnosis <sup>‡</sup> and large cavity FESS (median (IQR, 25–75); years)	9.9 (5.3–13.5)
Interval between first visit and large cavity FESS (median (IQR, 25–75); years)	2.0 (1.3-7.0)
Length of follow up (median (IQR, 25–75); years)	1.5 (0.5–2.7)

\*n = 13; <sup>T</sup>Please note that all non-steroidal anti-inflammatory drug (NSAD) exacerbated respiratory disease patients have asthma by definition; <sup>1</sup>first diagnosis of NSAID-exacerbated respiratory disease obtained from general practitioner records. IQR = interquartile range; FESS = functional endoscopic sinus surgery

5 days), if not contraindicated. They were asked to douche their nose with normal saline at least twice a day followed by application of intranasal steroid drops (betamethasone sodium phosphate 0.1 per cent, two drops per nostril twice a day) in the 'Kaiteki' position for the first two weeks. On the third week, endoscopic debridement was performed in outpatients under local anaesthesia to clear crusts and debris. Patients were asked to continue with douching and commence fluticasone propionate nasal drops ( $400 \mu g$  divided between the nostrils) long term.

#### Follow up and post-operative outcomes

All patients were followed up with nasendoscopy in an outpatient setting. The median length of the follow up was 1.5 years, ranging from a minimum of 3 months to a maximum of 66 months (5.5 years). Two patients were lost at follow up and did not complete the minimum length of follow-up period 
 Table
 2.
 Pre-operative
 and
 post-operative
 sinonasal
 symptoms
 and

 measurements

Parameter	Pre-operative*	Post-operative <sup>†,‡</sup>
Sinonasal symptoms (n (%))		
- Nasal obstruction	9 (69.2)	0 (0.0)
– Anterior nasal discharge	2 (15.4)	0 (0.0)
– Post-nasal drip	5 (38.5)	3 (23.1)
– Facial pain	4 (30.8)	1 (7.7)
- Loss of sense of smell	12 (92.3)	8 (61.5)
Measurements		
– Polyps grade (median (IQR, 25–75); grade)	3.0 (3.0–3.0)	0 (0.0–0.0)
– Lund–Mackay score (median (IQR, 25–75); score)	21.0 (20.0–22.0)	4.0 (2.0–6.0)
– Interval between FESS (median (IQR, 25–75); years) <sup>§</sup>	2.5 (0.7–3.2)	0 (0.0–0.0)

\**n* = 13; <sup>†</sup>*n* = 13; <sup>‡</sup>Post-operative symptoms and outcomes based on the latest available follow up; <sup>§</sup>interval between previous endoscopic sinus surgical procedures before undergoing large cavity functional endoscopic sinus surgery (FESS)

of one year as per our current practice. An interval CT scan of the sinuses was also arranged on average one year after the operation for those completing the minimum follow-up period (Figure 1).

In all cases, post-operative endoscopic evaluation showed well-controlled disease with a median polyp grade of 0 and a median Lund-Mackay score of 4 (Table 2). The operation was successful in all patients (100 per cent), and none of them needed a revision surgery. Most of the patients reported an improvement in their symptoms post-operatively. Sense of smell was still preserved in the patient who underwent Draf IIb, and it improved in four patients who underwent Draf III (Table 2, Figure 2).

#### Discussion

Despite advances in medical and surgical therapy, chronic rhinosinusitis with nasal polyps in NSAID-exacerbated respiratory disease remains a difficult disease to manage. The role of large cavity FESS in NSAID-exacerbated respiratory disease is still debated, and the extent of surgery used is highly variable among surgeons.

Draf III (or endoscopic modified Lothrop procedure) is widely accepted as the procedure of choice for recalcitrant frontal sinusitis, lateral frontal mucoceles, skull base tumours, trauma and cerebrospinal fluid leaks,19,20 even though NSAID-exacerbated respiratory disease has not been classically considered an indication. However, since its first description in the 1990s,<sup>21</sup> indications have expanded and broadened, due in part to advancements in frontal sinus instrumentation and also to increased experience of the surgeons. In a recent meta-analysis, Shih et al.<sup>10</sup> observed a reduced incidence of re-operation and increased symptom improvement in patients with NSAID-exacerbated respiratory disease receiving Draf III. Similarly, Naidoo et al.<sup>22</sup> reported a reduction of chronic rhinosinusitis with nasal polyps recurrence rates in patients with NSAID-exacerbated respiratory disease undergoing Draf III. Morrissey et al.<sup>11</sup> suggested complete sphenoethmoidectomy, maxillary antrostomy and Draf IIa frontal sinusotomy as the initial surgical treatment for these patients, while reserving

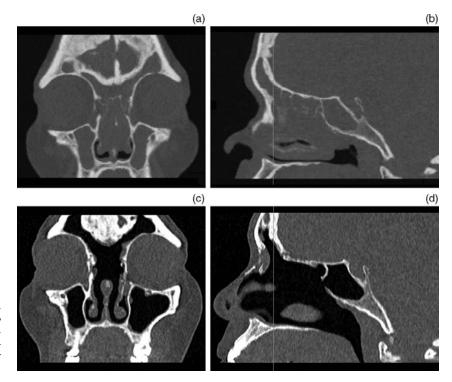

**Figure 1.** Pre-operative (a) coronal and (b) sagittal and postoperative (c) coronal and (d) sagittal computed tomography scans of a 60-year-old woman with non-steroidal antiinflammatory drug exacerbated respiratory disease who underwent large cavity functional endoscopic sinus surgery for uncontrolled chronic rhinosinusitis with nasal polyps.

Draf III for those who failed that treatment in addition to three months of maximal medical treatment. In line with other authors, they reported a reduction of polyp recurrence to 60 per cent and need for revision surgery to 22.5 per cent.<sup>11</sup>

In this regard, our results support the efficacy of large cavity FESS in the management of chronic rhinosinusitis with nasal polyps in patients with NSAID-exacerbated respiratory disease; in our case series, it halted the long-term progression of the disease, with no patients requiring further surgery at a median follow-up period of 1.5 years. The reasoning behind this is predicated on complete removal of all inflammatory burden within patients with NSAID-exacerbated respiratory disease through more extensive surgical removal.<sup>23</sup> In fact, more radical surgery allows the eradication of inflammatory mediators (eosinophils in mucosa, eosinophil mucus, fungal and staphylococcal antigens, bacterial load, osteitic bony lamellae), thus contributing to the reduction of the local inflammatory load.<sup>23</sup> In particular, we hypothesised that the two key areas that harbour residual disease load and cause early recurrence are the sphenoid and frontal sinus ostia regions. Therefore, a crucial step is to achieve a wide opening to all the sinuses, especially these two key areas. The aim is to ensure that all disease is removed with the creation of large sinus cavity openings. Currently, we suggest large cavity FESS, which includes Draf III, to all patients with NSAID-exacerbated respiratory disease with no sense of

smell who have failed maximal medical treatment and/or conservative FESS and reserving Draf IIb for those with a residual sense of smell who are keen to preserve it. This is linked to the potential risk of Draf III to affect olfactory function. Additionally, blood tests to exclude eosinophilic granulomatosis with polyangiitis or an allergic fungal sinusitis, along with a CT scan of the sinuses should be arranged in cases of refractory chronic rhinosinusitis with nasal polyps (Figure 3).

Unfortunately, even after extensive sinus surgery, polyps can still recur. To further minimise the chance of recurrence of nasal polyps, a very important step is to ensure patients receive the maximal medical treatment also in the postoperative period. Recommended post-operative treatments after FESS include topical and systemic corticosteroids as well as long-term antibiotics.<sup>3</sup> However, a lack of evidence exists on the best post-operative approach to adopt specifically in patients with NSAID-exacerbated respiratory disease. Rotenberg et al.<sup>24</sup> in a double-blinded, randomised, controlled trial compared three different methods of medical therapy following FESS in patients with NSAID-exacerbated respiratory disease. Interestingly, they found no clinical difference in terms of QoL and CT scan results at one year regardless of the post-operative irrigation used (either saline only, saline and nasal spray, or saline mixed with steroid).<sup>24</sup> The best delivery mechanism of nasal steroid after sinonasal surgery is still debated because spray molecules may not land properly on

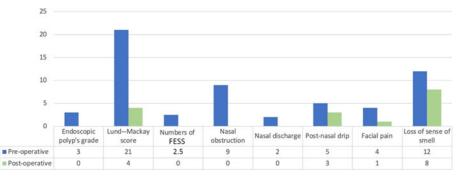

**Figure 2.** Pre-operative and post-operative sinonasal symptoms and measurements. FESS = functional endo-scopic sinus surgery

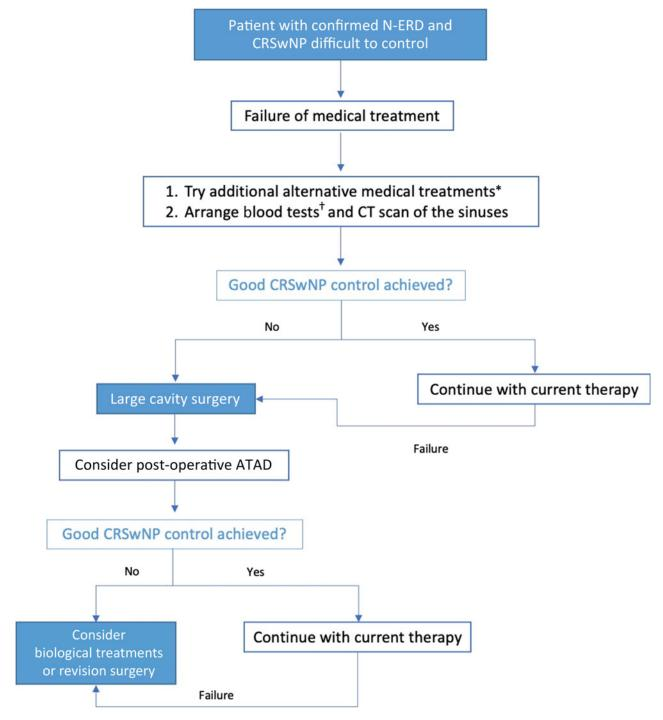

**Figure 3.** Flow-chart showing the suggested surgical and post-operative management of chronic rhinosinusitis with nasal polyps (CRSwNP) in non-steroidal antiinflammatory drug exacerbated respiratory disease (N-ERD) patients. CT = computed tomography; ATAD = aspirin treatment after aspirin desensitisation. \*Additional medical treatments include: leukotriene receptor antagonists, aspirin treatment after aspirin desensitisation, longer (tapering) treatment with oral corticosteroids and long-term antibiotics. <sup>†</sup>Blood tests suggested: full blood count and differential, antineutrophil cytoplasmic antibodies, antinuclear antibody, rheumatoid factor, aspergillus antibodies, vitamin D levels, erythrocytes sedimentation rate and C-reactive protein.

the target of diseased mucosa.<sup>11</sup> The use of steroid drops administered in the 'Kaiteki' position may help delivery of the steroid molecules to the new sinonasal cavities and in particular to the frontal sinuses and olfactory clefts, which could contribute to olfactory improvement by directly targeting the olfactory neuroepithelium.<sup>25</sup> Despite a potential risk of smell impairment following Draf III, in our case series, 4 patients (30.8 per cent) reported an improvement in their sense of smell (Table 2, Figure 2), thus corroborating previous findings<sup>26,27</sup> that suggest a positive effect of Draf III on subjective sense of smell. The role of aspirin treatment after aspirin desensitisation as an additional treatment to control polyp recurrence in postoperative care after large cavity FESS is not completely clear. Effectiveness of aspirin treatment after aspirin desensitisation in patients with NSAID-exacerbated respiratory disease has been demonstrated,<sup>28–31</sup> and its use has been shown to be both safe and clinically efficacious in improving QoL and total nasal symptom score.<sup>3,31,32</sup> However, what is emerging is that continuing aspirin treatment after aspirin desensitisation in the post-operative period may help to stabilise the surgical results by reducing polyp recurrence. Several studies,<sup>13,33–35</sup> in fact, demonstrate that patients with NSAID-exacerbated respiratory disease undergoing FESS and receiving post-operative aspirin desensitisation show a significant improvement in QoL, a reduction in chronic rhinosinusitis-related symptoms and a trend toward reduced nasal polyp relapse.

- Patients with non-steroidal anti-inflammatory drug (NSAID) exacerbated respiratory disease typically have more extensive sinonasal disease when compared to patients without
- A reduction in disease recurrence and need for revision surgery have been reported in NSAID-exacerbated respiratory disease patients receiving more extensive functional endoscopic sinus surgery (FESS)
- This study included 13 NSAID-exacerbated respiratory disease patients with recalcitrant chronic rhinosinusitis with nasal polyps
- There was a reduction in Lund-Mackay score and an improvement in the nasal symptoms with no patients requiring further surgery at a median follow-up period of 1.5 years
- Large cavity FESS with optimal post-operative treatment is effective in NSAID-exacerbated respiratory disease and seems to halt chronic rhinosinusitis with nasal polyps progression

Biological treatments are emerging as a valuable alternative in the treatment of NSAID-exacerbated respiratory disease by showing promising results in the control of nasal polyp growth. So far, the only monoclonal antibody that has been approved for the treatment of chronic rhinosinusitis with nasal polyps is Dupilumab (anti-interleukin-4 receptor  $\alpha$ ), but its effectiveness in the long term is still under trial evaluation.<sup>3</sup> Nevertheless, the cost for a biological treatment per person per year is still too high for it to be used as a routine treatment.

In our practice, we suggest a long course of macrolide to all patients with NSAID-exacerbated respiratory disease who undergo Draf III, if there are no contraindications, along with daily long-term nasal steroid drops and nasal douches with normal saline. Whenever possible, post-operative aspirin treatment after aspirin desensitisation (either oral or intranasal) should be suggested to patients showing an early recurrence of nasal polyps. In patients failing this treatment, biological treatments can be considered as an option, whereas revision surgery (i.e. polypectomy) should be offered as a last resource in the case of uncontrolled chronic rhinosinusitis with nasal polyps (Figure 3).

Finally, we noted a lack of agreement on the nomenclature. Over the years, authors have been using different terms ('radical', 'extensive' or 'full-house sinus surgery') to refer to the same type of surgery, with the result of creating confusion among readers. In our opinion, the term 'large cavity' better describes this type of sinus surgery, which aims to establish a wide communication among all the sinuses, thus creating a large nasal cavity. Therefore, the term 'large cavity FESS' should be used when wide antrostomy, complete ethmoidectomy, or wide sphenoidotomy combined with a Draf IIb or III are performed.

#### Conclusion

Management of chronic rhinosinusitis with nasal polyps in NSAID-exacerbated respiratory disease still remains challenging. Large cavity FESS appears to be an effective treatment by halting the progression of chronic rhinosinusitis with nasal polyps and should be suggested as a primary procedure in this high-risk category of patients. We highlighted the importance of achieving a wide opening of all the sinuses, especially the frontal and sphenoid sinuses, which represent the commonest sites for residual polyp disease. Post-operative care is extremely important in patients with NSAID-exacerbated respiratory disease undergoing sinonasal surgery, and in order to prevent polyp recurrence, an optimal postoperative treatment should be established.

Competing interests. None declared

#### References

- 1 Jenkins C, Costello J, Hodge L. Systematic review of prevalence of aspirin induced asthma and its implications for clinical practice. *BMJ* 2004;**328**:434
- 2 Kowalski ML, Agache I, Bavbek S, Bakirtas A, Blanca M, Bochenek G *et al.* Diagnosis and management of NSAID-Exacerbated Respiratory Disease (N-ERD)-a EAACI position paper. *Allergy* 2019;74:28–39
- 3 Fokkens WJ, Lund VJ, Hopkins C, Hellings PW, Kern R, Reitsma S *et al.* European Position Paper on Rhinosinusitis and Nasal Polyps 2020. *Rhinology* 2020;**58**:1–464
- 4 Amar YG, Frenkiel S, Sobol SE. Outcome analysis of endoscopic sinus surgery for chronic sinusitis in patients having Samter's triad. J Otolaryngol 2000;29:7–12
- 5 Awad OG, Lee JH, Fasano MB, Graham SM. Sinonasal outcomes after endoscopic sinus surgery in asthmatic patients with nasal polyps: a difference between aspirin-tolerant and aspirin-induced asthma? *Laryngoscope* 2008;**118**:1282–6
- 6 Young J, Frenkiel S, Tewfik MA, Mouadeb DA. Long-term outcome analysis of endoscopic sinus surgery for chronic sinusitis. *Am J Rhinol* 2007;**21**:743–7
- 7 Ragab SM, Lund VJ, Scadding G. Evaluation of the medical and surgical treatment of chronic rhinosinusitis: a prospective, randomised, controlled trial. *Laryngoscope* 2004;**114**:923–30
- 8 Stevens WW, Peters AT, Hirsch AG, Nordberg CM, Schwartz BS, Mercer DG et al. Clinical characteristics of patients with chronic rhinosinusitis with nasal polyps, asthma, and aspirin-exacerbated respiratory disease. J Allergy Clin Immunol Pract 2017;5:1061–70
- 9 Mendelsohn D, Jeremic G, Wright ED, Rotenberg BW. Revision rates after endoscopic sinus surgery: a recurrence analysis. Ann Otol Rhinol Laryngol 2011;120:162–6
- 10 Shih LC, Patel VS, Choby GW, Nakayama T, Hwang PH. Evolution of the endoscopic modified Lothrop procedure: a systematic review and meta-analysis. *Laryngoscope* 2018;**128**:317–26
- 11 Morrissey DK, Bassiouni A, Psaltis AJ, Naidoo Y, Wormald PJ. Outcomes of modified endoscopic Lothrop in aspirin-exacerbated respiratory disease with nasal polyposis. *Int Forum Allergy Rhinol* 2016;6:820-5
- 12 DeConde AS, Suh JD, Mace JC, Alt JA, Smith TL. Outcomes of complete vs targeted approaches to endoscopic sinus surgery. *Int Forum Allergy Rhinol* 2015;5:691–700
- 13 Adappa ND, Ranasinghe VJ, Trope M, Brooks SG, Glicksman JT, Parasher AK et al. Outcomes after complete endoscopic sinus surgery and aspirin desensitization in aspirin-exacerbated respiratory disease. Int Forum Allergy Rhinol 2018;8:49–53
- 14 Kroegel C. Global Initiative for Asthma (GINA) guidelines: 15 years of application. *Expert Rev Clin Immunol* 2009;5:239–49
- 15 Miller B, Mirakian R, Gane S, Larco J, Sannah AA, Darby Y et al. Nasal lysine aspirin challenge in the diagnosis of aspirin - exacerbated respiratory disease: asthma and rhinitis. Clin Exp Allergy 2013;43:874–80
- 16 Noller M, Fischer JL, Gudis DA, Riley CA. The Draf III procedure: a review of indications and techniques. World J Otorhinolaryngol Head Neck Surg 2022;8:1–7
- 17 Meltzer EO, Hamilos DL, Hadley JA, Lanza DC, Marple BF, Nicklas RA et al. Rhinosinusitis: developing guidance for clinical trials. J Allergy Clin Immunol 2006;118:S17–61
- 18 Lund VJ, Mackay IS. Staging in rhinosinusitus. Rhinology 1993;31:183-4
- 19 Chen PG, Wormald PJ, Payne SC, Gross WE, Gross CW. A golden experience: fifty years of experience managing the frontal sinus. *Laryngoscope* 2016;**126**:802–7
- 20 Orlandi RR, Kingdom TT, Smith TL, Bleier B, DeConde A, Luong AU et al. International consensus statement on allergy and rhinology: rhinosinusitis 2021. Int Forum Allergy Rhinol 2021;11:213–739

- 21 Draf W. Endonasal micro-endoscopic frontal sinus surgery: the fulda concept. Operat Techniq Otolaryngol Head Neck Surg 1991;2:234-40
- 22 Naidoo Y, Bassiouni A, Keen M, Wormald PJ. Risk factors and outcomes for primary, revision, and modified Lothrop (Draf III) frontal sinus surgery. *Int Forum Allergy Rhinol* 2013;**3**:412–17
- 23 Bassiouni A, Naidoo Y, Wormald PJ. When FESS fails: the inflammatory load hypothesis in refractory chronic rhinosinusitis. *Laryngoscope* 2012;122:460–6
- 24 Rotenberg BW, Zhang I, Arra I, Payton KB. Postoperative care for Samter's triad patients undergoing endoscopic sinus surgery: a double-blinded, randomized controlled trial. *Laryngoscope* 2011;**121**:2702–5
- 25 Mori E, Merkonidis C, Cuevas M, Gudziol V, Matsuwaki Y, Hummel T. The administration of nasal drops in the "Kaiteki" position allows for delivery of the drug to the olfactory cleft: a pilot study in healthy subjects. *Eur Arch Otorhinolaryngol* 2016;**273**:939–43
- 26 Yip JM, Seiberlin KA, Wormald PJ. Patient-reported olfactory function following endoscopic sinus surgery with modified endoscopic Lothrop procedure / Draf 3. Rhinology 2011;49:217–20
- 27 Ninan S, Goldrich DY, Liu K, Kidwai S, McKee S, Williams L et al. Long term olfactory outcomes following frontal sinus surgery in chronic rhinosinusitis. Laryngoscope 2021;131:2173–8
- 28 Swierczynska-Krepa M, Sanak M, Bochenek G, Stręk P, Ćmiel A, Gielicz A et al. Aspirin desensitization in patients with aspirin-induced and aspirintolerant asthma: a double-blind study. J Allergy Clin Immunol 2014;134: 883–90

- 29 Berges-Gimeno MP, Simon RA, Stevenson DD. Long-term treatment with aspirin desensitization in asthmatic patients with aspirin-exacerbated respiratory disease. J Allergy Clin Immunol 2003;111:180–6
- 30 Howe R, Mirakian RM, Pillai P, Gane S, Darby YC, Scadding GK. Audit of nasal lysine aspirin therapy in recalcitrant aspirin exacerbated respiratory disease. World Allergy Organ J 2014;7:18
- 31 Pendolino AL, Scadding GK, Scarpa B, Andrews PJ. A retrospective study on long-term efficacy of intranasal lysine-aspirin in controlling NSAID-exacerbated respiratory disease. *Eur Arch Otorhinolaryngol* 2022;279:2473–84
- 32 Woessner KM, White AA. Evidence-based approach to aspirin desensitization in aspirin-exacerbated respiratory disease. J Allergy Clin Immunol 2014;133:286–7
- 33 Havel M, Ertl L, Braunschweig F, Markmann S, Leunig A, Gamarra F et al. Sinonasal outcome under aspirin desensitization following functional endoscopic sinus surgery in patients with aspirin triad. Eur Arch Otorhinolaryngol 2013;270:571–8
- 34 Fruth K, Pogorzelski B, Schmidtmann I, Springer J, Fennan N, Fraessdorf N et al. Low-dose aspirin desensitization in individuals with aspirinexacerbated respiratory disease. Allergy 2013;68:659–65
- 35 Cho KS, Soudry E, Psaltis AJ, Nadeau KC, McGhee SA, Nayak JV *et al.* Long-term sinonasal outcomes of aspirin desensitization in aspirin exacerbated respiratory disease. *Otolaryngol Head Neck Surg* 2014;**151**: 575–81