Cardiology in the Young

cambridge.org/cty

Brief Report

Cite this article: Almeida CM, Sarmento JA, and Miranda JO (2023) Idiopathic dilatation of the right atrium: a case report. *Cardiology in the Young* **33**: 2116–2118. doi: 10.1017/S1047951123000951

Received: 25 January 2023 Revised: 3 April 2023 Accepted: 6 April 2023

First published online: 27 April 2023

Keywords:

congenital heart disease; right atrium; dilatation

Author for correspondence:

Catarina Maria Almeida, Paediatric Cardiology Department, Centro Hospitalar Universitário de São João, Porto, Portugal. E-mail: catarinalmeida@live.com.pt

© The Author(s), 2023. Published by Cambridge University Press.



Idiopathic dilatation of the right atrium: a case report

Catarina Maria Almeida¹, João Antunes Sarmento¹ and Joana O. Miranda^{1,2}

¹Pediatric Cardiology Department, Centro Hospitalar Universitário de São João, Porto, Portugal and ²UnIC@RISE, Department of Surgery and Physiology, University of Porto Faculty of Medicine, Porto, Portugal

Abstract

Idiopathic dilatation of the right atrium is a rare congenital anomaly that presents as an isolated enlargement of the right atrium. Thrombus formation and atrial arrhythmias are the major complications and management with antiplatelet therapy is recommended. Reduction atrial plasty is reserved for specific patients. We report a case of idiopathic dilatation of the right atrium diagnosed prenatally with a 10-year follow-up.

Case report

An 18-year-old woman was referred to the pediatric cardiology department of a tertiary care hospital due to apparent dilatation of the right atrium found on obstetric morphological ultrasound. She was previously healthy and had no family history of cardiovascular disease or chromosomal abnormalities. Her partner was a non-consanguineous healthy man. The colour doppler fetal echocardiography performed at 32 weeks of gestation confirmed cardiomegaly as a result of a significant enlargement of the right atrium. The tricuspid valve presented a normal morphology with physiological regurgitation. A sinus rhythm was detected without arrhythmias during the study. No other cardiac or extracardiac malformations were found. Pregnancy follow-up was uneventful, with regular appointments until birth with stable parameters and normal intra-uterine fetal growth.

A male infant was delivered at term via spontaneous vaginal delivery with a birth weight of 3335 g and Apgar Score of 8/10. The physical examination after birth was normal. He was admitted to the neonatal ICU for clinical monitoring. Postnatal transthoracic echocardiogram confirmed an aneurismatic dilatation of the right atrium without signs of intracardiac thrombus formation or pleural effusion, a normal anatomy of the tricuspid valve, a patent foramen ovale with a left-to-right shunt and a normal biventricular systolic function. He presented an electrocardiogram with sinus rhythm and overload signs in the inferior leads. Thrombosis prophylaxis with acetylsalicylic acid (5 mg/kg/day) was started on day 5. Twenty-four hour Holter monitoring registered 13 premature atrial contractions without other abnormalities. He was discharged after 10 days.

He was regularly evaluated by the Pediatric Cardiology team. Serial evaluations including transthoracic echocardiogram, 24-hour holter and cardiac MRI are summarised in Table 1. Echocardiograms presented progression of the right atrium enlargement with a stable right atrium area in the last two exams. The patient never presented signs of high right ventricle diastolic pressure. He presented a normal estimated pulmonary arterial systolic pressure of 24 mmHg. The inferior vena cava was normal. Cardiac stress test performed at 10 years of age was unremarkable. It was decided to continue medical management due to clinical stability and absence of intracardiac thrombi or compression of adjacent anatomical structures, adjusting the acetylsalicylic acid dose to body weight. He is currently on 100 mg/day.

Discussion

Idiopathic dilatation of the right atrium is a rare congenital anomaly first described by Bailey in 1955. ^{1,2} It is defined as an isolated diffuse enlargement of the right atrium in the absence of other predisposing conditions such as tricuspid valve disease, structural CHD, pulmonary arterial hypertension, or acquired inflammatory changes in the myocardium. Prenatal diagnosis is extremely rare and very few cases have been reported. ^{3,4} So far, aetiology is unknown and the real pathogenesis has not been clarified. ⁴ Patients with this condition are usually asymptomatic, yet they can present with atrial arrhythmias, palpitations, fatigue, shortness of breath, chest pain, severe tricuspid regurgitation, congestive heart failure, thrombus formation leading to pulmonary embolism, paradoxical embolism or stroke, and even sudden death. ^{5,6} The progression varies from spontaneous regression, stabilisation of atrial size, and progressive enlargement. ⁴ Diagnosis is based on echocardiography and can be confirmed with other

Cardiology in the Young 2117

Table 1. Serial evaluations on Pediatric Cardiology outpatient visits.

Transthoracic Echocardiogram (Right Atrium Area Z-Score Normal Range)¹	
3 years	34 cm ² +9,8 4,2-8,5 cm ²
5 years	46 cm ² +10,9 4,7-9,4 cm ²
6 years	68 cm ² +12,0 5,6-11,3 cm ²
10 years	68 cm ² +11,0 6,8-13,7 cm ² (Fig 1B)
Cardiac Magnetic Resonance (Right Atrium Area Z-Score Normal Range)	
5 years	52 cm² +10,9 4,7-9,4 cm² (Fig 1A)
24-Hour Holter	
4 years	Sinus rhythm rarely alternating with junctional rhythm 72 premature atrial contractions with both normal and abnormal ventricular conduction and non-specific repolarization abnormalities
6 years	Sinus rhythm with 86 premature atrial contractions with both normal and abnormal ventricular conduction
10 years	Predominance of junctional rhythm and rare sinus rhythm with 1815 premature atrial contractions (1,9% burden) with abnormal ventricular conduction

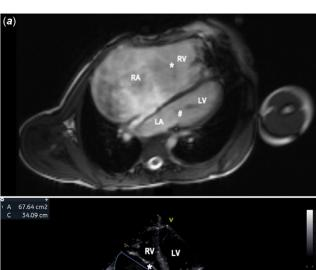

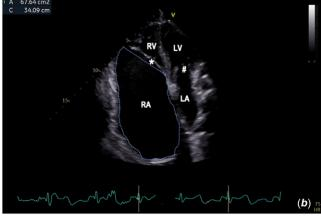

Figure 1. A: Cardiac magnetic resonance imaging (4-chamber view) at the age of 5. RA – right atrium, * - tricuspid valve, RV – right ventricle, LA – left atrium, # - mitral valve, LV – left ventricle. B: Transthoracic echocardiogram (4-chamber view) at the age of 10. RA – right atrium, * - tricuspid valve, RV – right ventricle, LA – left atrium, # - mitral valve, LV – left ventricle.

techniques like CT angiography or cardiac MRI. Periodic followup with echocardiogram and Holter monitoring should be focussed on detecting atrial enlargement, new symptoms, and uncontrolled arrhythmias needing intervention. In asymptomatic children, treatment is controversial. Antiplatelet drugs have been suggested as prophylactic treatment to prevent the risk of thrombus formation. In patients with an added risk of thrombophilia or atrial thrombosis, anticoagulation therapy should be associated. Antiarrhythmic medication can be used to control symptoms. Surgical reduction might be necessary for some symptomatic patients or asymptomatic patients at high risk of progression, such as those presenting with initial severe dilatation, significant enlargement over a short period, compression of adjacent structures, or uncontrolled arrhythmias.⁴ Since it is a simple intervention with few post-operative complications, some authors defend surgical reduction as the treatment of choice in order to avoid the occurrence of thrombosis and arrhythmias.^{4,5} Nonetheless other authors report significant post-operative atrial arrhythmias and recommend that this should be taken into consideration when considering surgery in asymptomatic patients. Taking into account the wide range of clinical presentations, it is reasonable to individualise management based on each case.7

Despite being an uncommon event, the authors report an idiopathic dilatation of the right atrium prenatally diagnosed by fetal echocardiogram and confirmed after birth by transthoracic echocardiogram. Our patient was mainly asymptomatic during the 10-year follow-up, as many paediatric cases are described in the literature. He started antiplatelet prophylaxis as a newborn and this approach was maintained since there are no indications on the recommended duration of therapy available in the reviewed literature. The patient was not referred for surgical treatment, given his asymptomatic clinical course at the time. The authors wish to highlight the importance of the prenatal diagnosis that in this case allowed an anticipated strategy to prevent complications and improve outcomes. The medical plan included follow-up in a third-level hospital with paediatric cardiology and obstetrical evaluation and delivery. The later allowed admission in the neonatal ICU after birth for clinical monitoring, evaluation by paediatric cardiology, and early start of antiplatelet prophylaxis.

Data Availability Statement. The authors confirm that the data supporting the findings of this study are available within the article and its supplementary materials

Acknowledgement. The authors would like to thank the family for consenting the publication of this case report.

Financial support. None.

Conflict of Interest. The authors have no conflict of interest to declare.

References

- Cantinotti M, Scalese M, Murzi B, et al. Echocardiographic nomograms for chamber diameters and areas in caucasian children. J Am Soc Echocardiogr 2014; 27: 1279–1292.e2.
- Bailey CP. Surgery of The Heart. Lea & Febiger, Philadelphia, 1955, 403–420.

2118 C. M. Almeida et al.

- Sulu A, Baspinar O, Kervancıoglu S, et al. Giant right atrial aneurysm accompanying intrahepatic cholestasis. Case Rep Cardiol 2018; 2018: 1–3.
- 4. Walter C, Bartrons J, Gómez O, et al. Idiopathic dilatation of the right atrium: a not so benign entity. Cardiol Young 2020; 30: 919–922.
- Srinivasa K, Kharge J, Patil S, et al. Idiopathic dilatation of the right atrium: clinical and diagnostic pitfalls - a series of 3 Cases. Echocardiography 2013; 30: 984–988.
- Divekar A, Soni R, Ross D. Rapidly progressive idiopathic dilation of the right atrium in infancy associated with dynamic obstruction of the airways. Cardiol Young 2002; 12: 491–493.
- Hofmann S, Heilmann A, Häusler H, et al. Congenital idiopathic dilatation of the right atrium: antenatal appearance, postnatal management, long-term follow-up and possible pathomechanism. Fetal Diagn Ther 2012; 32: 256–261.